Arthroplasty Today 1 (2015) 65–68

Contents lists available at ScienceDirect

Arthroplasty Today

journal homepage: http://www.arthroplastytoday.org/

Case report

Bilateral adrenal hemorrhage in a total knee patient associated with enoxaparin usage

Kwan Jun Park, MD [a], Marty Bushmiaer, APN [b], C. Lowry Barnes, MD [a, b, *]

[a] Department of Orthopaedics, University of Arkansas for Medical Sciences, Little Rock, AR, USA
[b] HipKnee Arkansas Foundation, Little Rock, AR, USA

ARTICLE INFO

Article history:
Received 9 December 2014
Received in revised form
2 February 2015
Accepted 15 February 2015
Available online 28 August 2015

Keywords:
Bilateral adrenal hemorrhage
Total joint replacement
Anticoagulation
Enoxaparin

ABSTRACT

Bilateral adrenal hemorrhage is a rare but potentially catastrophic complication of chemoprophylaxis. We report a patient who underwent a total knee arthroplasty and subsequently developed bilateral adrenal hemorrhage from enoxaparin. Once the patient was diagnosed with acute adrenal insufficiency, corticosteroids were promptly started, and the patient made a dramatic recovery and did not suffer further complications.
Copyright © 2015 Published by Elsevier Inc. on behalf of American Association of Hip and Knee Surgeons. This is an open access article under the CC BY-NC-ND license (http://creativecommons.org/licenses/by-nc-nd/4.0/).

Introduction

Deep venous thrombosis (DVT) is a known complication of total joint replacement surgery and, without appropriate anticoagulation prophylaxis, the prevalence of DVT is reported to be 40–80% in total knee replacements, 50–60% in total hip replacements, and 30–60% after hip fracture [1,2]. The associated risk of pulmonary embolism is approximately 10% with an overall fatality rate of 5% [1,2]. Several anticoagulation prophylaxis modalities, including pharmacological and mechanical methods, have been designed to prevent this complication. However, pharmacological agents, such as unfractionated heparin, warfarin, low-molecular-weight-heparin, or rivaroxaban, are not without risks [3]. Development of hematoma, persistent hemorrhage, and wound complications are among the commonly reported pharmacophylaxis-related complications [3,4].

Acute bilateral adrenal hemorrhage (BAH), although rare, has been reported as a potentially catastrophic complication of anticoagulation therapy [1,5–7]. However, this condition also occurs in the settings of post-operative period, septicemia, pregnancy, anti-phospholipid syndrome, heparin-associated thrombocytopenia, trauma, and coagulopathies [1,5–7].

BAH presents a diagnostic challenge to treating physicians due to non-specific complaints and symptoms that range from vague abdominal pain, nausea, vomiting, neuropsychiatric symptoms, hypotension or shock, and fever [5–7].

To our knowledge, several case reports of BAH from warfarin and unfractionated heparin exist in a subset of orthopedic patients undergoing joint replacement surgeries [1,5–20]. However, this is the first reported case of enoxaparin-induced BAH following arthroplasty. We report a case of BAH secondary to enoxaparin use after unilateral knee replacement surgery.

Case history

A 65 year-old female with end-stage osteoarthritis of the right knee had progressively worsening joint pain that was refractory to all non-operative measures. The patient's medical comorbidities included well-controlled hypertension, gastroesophageal reflux disease, and remote history of DVT. Once the patient failed non-operative management of her osteoarthritis, the patient was recommended to undergo right total knee arthroplasty. The risks and the benefits of the surgery were explained, and informed consent was obtained. The patient's perioperative and post-operative

One or more of the authors of this paper have disclosed potential or pertinent conflicts of interest, which may include receipt of payment, either direct or indirect, institutional support, or association with an entity in the biomedical field which may be perceived to have potential conflict of interest with this work. For full disclosure statements refer to http://dx.doi.org/10.1016/j.artd.2015.02.001.

* Corresponding author. 1701 Aldersgate Road, Suite 3, Little Rock, AR 72205, USA. Tel.: +1 501 246 4439.
E-mail address: lbarnes@arspecialty.com

http://dx.doi.org/10.1016/j.artd.2015.02.001
2352-3441/Copyright © 2015 Published by Elsevier Inc. on behalf of American Association of Hip and Knee Surgeons. This is an open access article under the CC BY-NC-ND license (http://creativecommons.org/licenses/by-nc-nd/4.0/).

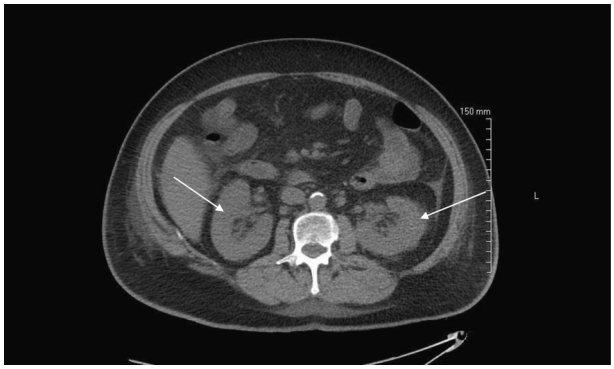

Figure 1. Axial CT image demonstrating bilateral adrenal gland enlargements and diffuse hemorrhage (arrows).

courses were uncomplicated, and was discharged home on postoperative day (POD) two. The patient was placed on enoxaparin (30 mg B.I.D) for DVT prophylaxis on POD one and was discharged home with the same regimen for an additional ten days.

On POD eight, the patient was admitted with complaints of vague epigastric pain, lethargy, and febrile episodes. Symptoms included decreased appetite, somnolence, anxiety, and nausea without vomiting. Physical examination was unremarkable, and vital signs included temperature 101.7 F, heart rate 111, respiration 20, blood pressure 123/87, and oxygen saturation 92% at admission. Laboratory values showed significant hyponatremia (126), hypokalemia (2.6), glucose (60), hematocrit (25.3), creatinine (0.8), WBC count (14,900), and platelet count (161,000). The patient was immediately evaluated, and the differential diagnosis included pulmonary embolism, sepsis, metabolic encephalopathy, and adrenal insufficiency.

However, the patient's chest CT scan was negative for pulmonary embolism, and the MRI of the brain was negative for acute pathology. The medicine team was concerned for presumed sepsis, and empirical intravenous antibiotics (ceftriaxone, vancomycin, and acyclovir) were promptly started, and various cultures including CSF, urine, and blood were obtained.

The patient deteriorated rapidly and was transferred to the intensive care unit and received aggressive intravenous volume support with pressors. Subsequent clinical and laboratory findings suggested possible adrenal insufficiency. Basal cortisol levels were obtained before and after cosyntropin (ACTH) stimulation, and both values were 0.3 nmol/L. Abdominal CT revealed bilateral adrenal hemorrhages (Fig. 1). Enoxaparin was immediately discontinued, and the patient was started on high dose hydrocortisone. The patient improved dramatically and subsequently left the intensive care unit within 24–48 h of glucocorticoid administration. Glucocorticoid was tapered, and the patient improved clinically and was discharged without further complications.

The patient most recently followed up with the senior author at her 1-year visit, and her knee has excellent range of motion, and X-rays demonstrate well-placed components with no evidence of loosening. She has since returned to her previous activity level including bowling.

Table 1
Characteristics of total arthroplasty patients who suffered bilateral adrenal hemorrhages (BAH).

Author	Age	Sex	Procedure	Post op days	Dvt prophylaxis	Outcome	Complaints	Initial labs	Imaging	HIT	Tx
Laban et al. [1]	83	F	B/L TKA	8	SQ heparin and warfarin	DC home	Epigastric pain, nausea	Na 126, K 3.4, no anemia	CT	Unk	Hydrocortisone
Rajamanickam et al. [5]	52	M	B/L TKA	9	Enoxaparin	dc home	Abdominal pain, nausea, vomiting, constipation, shock, confusion, fever	Na 134, hct 30, HIT neg	CT	No	Hydorcortisone
Barrou et al. [8]	80	M	TKA	6	Enoxaparin	DC home	Abdominal pain, anxiety, confusion, fever, hypotension	Na 129, K 5.5	CT	No	Corticosteroids
Best et al. [9]	75	F	THA	9	Dabigatran	Unknown	Sob, fever, ab pain	Unknown	CT	Unk	Unknown
Bleasel et al. [10]	69	F	TKA rev	Unknown	SQ heparin	Unknown	Fever, nausea, vomiting, abdominal pain	Unknown	None	Yes	Unknown
Chow et al. [11]	44	M	B/L TKA	10	Heparin drip	DC home	Abdominal pain, tachycardia, fever	Na 124, K 4.9, low platelets	CT	Yes	Methylprednisolone, hydrocortisone taper
Cozzolino et al. [12]	66	F	TKA	7	Coumadin	DC home	Nausea, anorexia, and emesis	Na 129, K 5.2, Hct 23	CT	Unk	Corticosteroids
Delhumeau et al. [13]	74	M	THA	4	SQ heparin	Unknown	Abdominal pain, fever, hypotention, ab tenderness	Unknown	CT	Yes	Unknown
Ernest et al. [14]	68	F	THA	Unknown	SQ heparin	Unknown	Shock			Yes	
Hardwicke et al. [15]	63	F	B/L TKA	7	SQ heparin and warfarin	DC home	Nausea, vomiting, anorexia, vague feeling of illness, hypotension, dizziness	Na 127, K 4.6	CT	Unk	Dexamthasone
Kurtz et al. [16]	54	F	THA	Unknown	SQ dalteparin	Alive	Fever, abdominal pain, anorexia	Na 131, NL K, low PLT	CT	Yes	Corticosteroids
Mongardon et al. [17]	64	M	THA	7	SQ heparin	Alive	Fever, abdominal pain, shock	Normal labs	CT	Yes	Corticosteroids
Schuchmann et al. [19]	83	F	B/L TKA	5	SQ heparin	Death	Anxious, sob, shock, fever	Na 122, K 4.2, Hct 31.2	None	Unk	None
Souied et al. [20]	63	F	THA	10	SQ heparin	Death	Hypotension, shock, fever	Na 138, K 4.5, PLT 380000	CT	Yes	Corticosteroids
Ries, Guiney et al. [21]	61	M	B/L TKA	9	Warfarin	Death	Abdominal pain, nausea, fever, hypotension	Unknown	None	Unk	None
Park et al.*	65	F	TKA	8	Enoxaparin	DC home	Abdominal pain, nausea, fever, hypotension	Na 126, K 2.6, Hct 25.3	CT	No	Corticosteroids

*Our patient described in the case report.

Download English Version:

https://daneshyari.com/en/article/4041623

Download Persian Version:

https://daneshyari.com/article/4041623

Daneshyari.com