

Available online at [www.sciencedirect.com](http://www.sciencedirect.com)

ScienceDirect

journal homepage: <http://Elsevier.com/locate/radcr>

## Case Report

# Intralobar pulmonary sequestration in elderly woman: a rare case report with emphasis on imaging findings

Qays Ahmed Hassan Al-Timimy MBCHB, DMRD, CABMS (RAD)<sup>a,\*</sup>,  
Hind Fadhil Al-Shamseei MBCHB, DMRD, FICMS<sup>b</sup>

<sup>a</sup> Department of Radiology, Al-Kindy College of Medicine, University of Baghdad, Baghdad, Iraq

<sup>b</sup> Department of Radiology, Al-Kindy Teaching Hospital, Baghdad, Iraq

## ARTICLE INFO

## Article history:

Received 17 April 2016

Accepted 5 May 2016

Available online 22 June 2016

## Keywords:

Intralobar

Lung

Sequestration

## ABSTRACT

Intralobar pulmonary sequestration is a rare malformation that predisposes to recurrent respiratory infections. It is difficult to diagnose unless a more extensive directed investigation (to the vasculature and pulmonary parenchyma) is taken on. Failure to diagnose and treat this condition can lead to recurrent pneumonia and fatal hemoptysis. Most cases are diagnosed before the age of 20 years. In this report, we present an extremely rare case of elderly woman with initial diagnosis of intralobar sequestration, and to our knowledge, this case represents the oldest diagnosed patient in the literature.

© 2016 the Authors. Published by Elsevier Inc. under copyright license from the University of Washington. This is an open access article under the CC BY-NC-ND license (<http://creativecommons.org/licenses/by-nc-nd/4.0/>).

## Introduction

Pulmonary sequestration is a relatively rare entity comprising 0.15%–6.4% of all congenital pulmonary malformations and defined as an area of dysplastic and nonfunctioning pulmonary tissue that is not in normal continuity with the tracheobronchial tree and that derives its blood supply from systemic vessels [1,2]. It has been classically described in 2 forms—intralobar sequestration (ILS) located within the visceral pleura and surrounded by normal lung, and extralobar sequestration which have a separate pleural covering. Both types are supplied with blood from the aorta or its branches. The venous return of the ILS is usually via the pulmonary veins, whereas extralobar sequestrations generally have systemic venous drainage.

ILS accounts for 75% of pulmonary sequestrations [3]. Half of the patients with ILS are diagnosed before the age of 20 years with symptoms of recurrent pulmonary infection or cardiac disease, whereas a small portion of patients are asymptomatic and diagnosed incidentally [4]. It is rarely diagnosed after 40 years of age and a delay of up to 7 years between the onset of symptoms and the diagnosis was reported [5]. Only few published cases in the literature report the initial diagnosis of this condition in patients over 50 years [6].

At pathologic examination, ILS is characterized by inflammation and fibrosis. At radiologic examination, ILS typically appears as a consolidation or mass, with or without cavitation, within a lower lobe. In many cases, cystic change may be present within the affected lobe. Identification of a systemic arterial supply supports the diagnosis. Patients are treated with surgical excision, and prognosis is favorable.

Competing Interests: The authors have declared that no competing interests exist.

\* Corresponding author.

E-mail address: [qtimeme@yahoo.com](mailto:qtimeme@yahoo.com) (Q.A.H. Al-Timimy).  
<http://dx.doi.org/10.1016/j.radcr.2016.05.004>

1930-0433/© 2016 the Authors. Published by Elsevier Inc. under copyright license from the University of Washington. This is an open access article under the CC BY-NC-ND license (<http://creativecommons.org/licenses/by-nc-nd/4.0/>).

Traditionally, the diagnosis of pulmonary sequestration requires arteriography to identify abnormal systemic vessels feeding the abnormal portion of the lung. More recently, other procedures have been advocated as a less invasive means of identifying the anomalous artery. Contrast-enhanced (CE) multidetector-row computed tomography (MDCT) and CE magnetic resonance (MR) images with multiplanar and three-dimensional (3D) reconstructions improve the definition of the arterial and venous vasculature of the malformation, without the need for further invasive diagnostic procedures.

In this report, we describe the use of CE-MDCT to image the aberrant systemic artery in a rare case of ILS in an elderly woman.

### Case report

A 80-year-old nonsmoker woman with a history of pulmonary infection was referred to our department for imaging. The medical history included many hospitalizations for pneumonia. Now, she presented with persistent dry cough and fever for previous 2 weeks despite antibiotic treatment. Laboratory results revealed mild leukocytosis. Chest radiograph was done, but it was unremarkable apart from mild infiltration at the left lung base (Fig. 1). CE-MDCT was performed (Fig. 2) and revealed an irregular margins nonhomogenous pulmonary mass, 2 cm in diameter, with tiny central cystic appearing air space involving the medial basal segment of the left lower lobe and adjacent to this, particularly in the basal segments, there was a fluid-density areas with multiple dispersed tiny consolidating areas, suggesting ongoing pneumonic process. A 3D-multiplanar reconstructions (MPR) obtained from CE-MDCT images depicted a systemic arterial supply to the lesion. The aberrant artery measuring 1 cm in diameter and originated from the lower thoracic descending aorta. A venous vessel draining from the lesion into the left



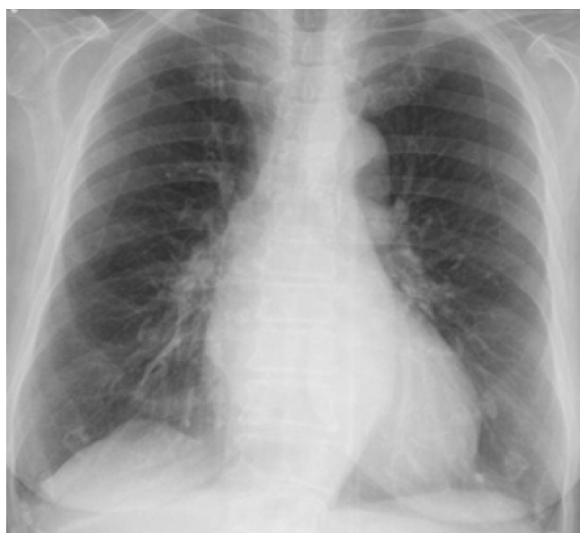

**Fig. 1** – Chest radiograph of 80-year-old woman show subtle infiltrate at the lower zone of left lung.

lower pulmonary vein was visualized. Hence, a diagnosis of intralobar pulmonary sequestration was made. Surgery was not considered at the time this case was presented, and the patient discharged for follow-up only.

### Discussion

Intralobar pulmonary sequestration is a relatively rare congenital anomaly with few reports of initial diagnosis occurring during adulthood. Patients can present with an incidental pulmonary lesion on imaging and be otherwise asymptomatic. More commonly, however, they may manifest with cough, fever, recurrent pneumonia, and chest pain. Few reports have mentioned more severe sequelae such as overlying aspergillosis and even fatal hemoptysis [7–9]. For these reasons, sequestration has traditionally been treated by definitive resection of the affected lung segment.

Most of the ILSs are located in the medial and posterior basal segments of the left lung. Overall, 98% occur in the lower lobes [1]. Bilateral involvement is uncommon.

In ILS, sequestrations occur within pulmonary visceral pleurae and do not communicate with the bronchial tree. ILS is seen in males and females in equal numbers. The lesions of ILS may be solid, fluid, or hemorrhagic or may contain mucus. Cystic or emphysematous elements may be present, and adjacent atelectasis often exists.

Most lesions appear hypervascular because of abundant systemic vascularization. Super-added infection may lead to some consolidation in adjacent segments, and a chronic inflammatory process may induce localized reactive neovascularization. Muroid impaction of a bronchus surrounded by a hyperinflated lung is believed to be characteristic of ILS. Associated congenital anomalies are uncommon in ILS.

In ILS, anomalous systemic arterial supply is via the descending thoracic aorta (72%), as seen in our case, via abdominal aorta, celiac axis, or splenic artery (21%), via intercostal artery (3%), and rarely via the subclavian, internal thoracic, and pericardiophrenic arteries. Venous drainage is usually via the pulmonary veins, but it can also occur through the azygos vein and/or hemiazygos system, portal vein, right atrium, or inferior vena cava.

Achieving a diagnosis of pulmonary sequestration can range in difficulty depending on the type of anomaly and presenting symptoms. CT will typically suffice in most adult cases with some debate still held over the need for angiography [10]. In our experience, CE-MDCT with MPR was clearly sufficient to make the diagnosis plus delineate the anatomic features notable for operative planning.

Plain radiographs of the chest often show a single homogeneous opacity or, less commonly, a cystic mass in the base of one lung that can sometimes suggest the diagnosis of sequestration. [2] Less specific findings include recurrent pneumonia and focal bronchiectatic changes. The principal objective for diagnosis of pulmonary sequestration is to identify the systemic artery supply. With this information, imaging can distinguish sequestration from other causes of lung opacity. Because accessory arteries, pleural investment,

Download English Version:

<https://daneshyari.com/en/article/4247883>

Download Persian Version:

<https://daneshyari.com/article/4247883>

[Daneshyari.com](https://daneshyari.com)