Contents lists available at ScienceDirect

Journal of Forensic Radiology and Imaging

journal homepage: www.elsevier.com/locate/jofri

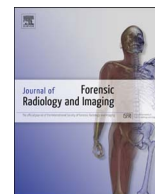

Case report

Post-mortem computed tomography angiography and forensic necropsy of a brown howler monkey: A case report

Ana Carolina Brandão de Campos Fonseca Pinto^a, Mara Rita Rodrigues Massad^b,
Laila Massad Ribas^{b,*}, Carina Outi Baroni^a, Tália Missen Tremori^b, Sérgio Túlio Jacinto Reis^b,
Noeme Sousa Rocha^b

^a Surgery Department, School of Veterinary Medicine and Animal Science, University of São Paulo, São Paulo, Brazil

^b Department of Veterinary Clinical Sciences, School of Veterinary Medicine and Animal Science, São Paulo State University, Botucatu, Brazil

ARTICLE INFO

Keywords:

Forensic pathology
Post-mortem diagnosis
Primates
Radiology

ABSTRACT

The purpose of this case report was to compare, in a brown howler monkey (*Alouatta guariba clamitans*), the findings of the post-mortem computed tomography (PMCT) with the forensic necropsy, and also to describe a successful post-mortem computed tomography angiography (PMCTA) study. Post mortem CT images revealed two thyroid cartilage fractures that were not seen at the forensic necropsy. The PMCTA was a feasible technique, but did not change the final diagnosis in this case. The PMCT findings were considered crucial to determine the cause of the disability of the animal, and this disability was believed to contribute to the cause of death. In conclusion, PMCT added relevant information to the establishment of the final diagnosis, and can be considered an important adjuvant tool to the veterinary pathology.

1. Introduction

In veterinary medicine post-mortem radiology is a new field that has grown up fast and has helped the pathologists to achieve a more detailed evaluation of the deceased [1,2]. Nowadays, although the fact that post-mortem computed tomography (PMCT) and post-mortem computed tomography angiography (PMCTA) are still not considered part of the widely routine in veterinary pathology, these techniques have been gradually introduced to improve the post-mortem diagnosis [3–5].

In trauma cases, PMCT is one of the best post-mortem modalities to identify small fractures and the presence of gas in cavities or in the vascular system [6–8]. Even though PMCTA is a well-established technique [9] there is no report of its use in small primates. The PMCTA exam consists in the injection of a contrast into the vascular system, and can enhance the quality of the images and offer a better understanding of the trauma when there is a vascular leaking or an organ rupture [10].

In wild animals, one of the major indications to perform a forensic necropsy is the identification of lesions caused by human cruelty, motor vehicles or other animals [11]. The lack of previous information and the difficulties to clinically evaluate wild animals create a more challenging scenario to the veterinarian in the establishment of the cause of death.

Therefore, the purpose of this case report was to compare the findings of the PMCT with the forensic necropsy and also to describe a successful PMCTA in a brown howler monkey (*Alouatta guariba clamitans*).

2. CASE

A wild brown howler monkey (*Alouatta guariba clamitans*) (4.5 kg) was found and rescued in the north zone of São Paulo city, State of São Paulo-Brazil by the Environmental Military Police and sent to the Department of Parks and Green Areas (DEPAVE). At an external examination, the animal presented a deep injury in the left hind limb infested by myiasis and with exposed musculature, vessels and tendons. It was considered an old animal, between 15 and 20 years old, due to the worn teeth and a periodontal disease (Fig. 1). Because the extension of the injury and its advanced age the animal was euthanized.

The cadaver was frozen at -17°C for 30 days, until it was sent to the veterinary hospital where the PMCT and PMCTA were performed. Images were acquired pre and post contrast injection with the cadaver positioned in dorsal recumbency, using a Philips 16-slice multidetector scanner MX800 (Philips, Cleveland, OH, USA). The scan parameters were 120 kVp, 350 mAs, the slice thickness ranged from 1 mm (head and lung parenchyma) to 2 mm (abdomen and mediastinum), the slice interval ranged from

* Correspondence to: Department of Veterinary Clinical Sciences, School of Veterinary Medicine and Animal Science, São Paulo State University, Rua Prof. Doutor Walter Mauricio Correa s/n - Caixa Postal 560, zip code 18618-681 - Botucatu, SP.

E-mail address: lailamassad@gmail.com (L. Massad Ribas).

<http://dx.doi.org/10.1016/j.jofri.2017.03.006>

Received 18 October 2016; Received in revised form 23 March 2017; Accepted 23 March 2017
2212-4780/ © 2017 Elsevier Ltd. All rights reserved.



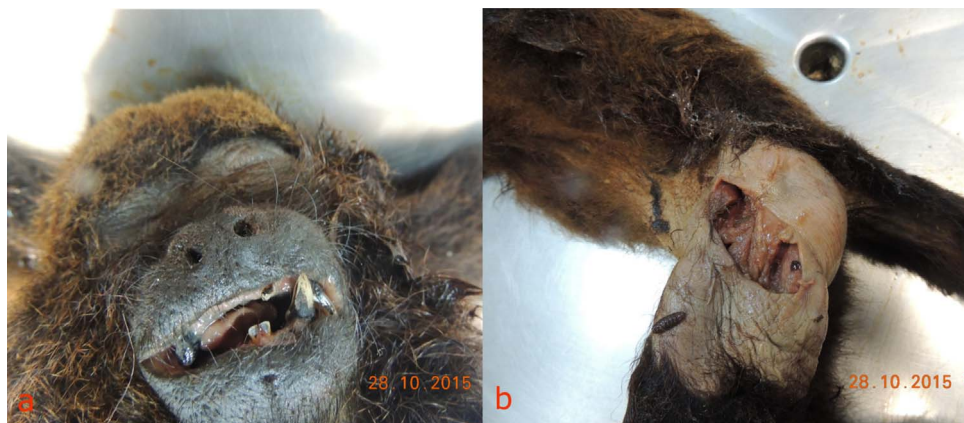

Fig. 1. Image of the external examination of the body of the howler monkey. a) The poor mouth condition indicates it was an old animal. b) Deep injury in the left hind limb with the exposure of the musculature, vessels and tendons with myiasis infestation.

0,5 mm (head and lung parenchyma) to 1 mm (abdomen and mediastinum).

In order to acquire the post contrast images, a 98 mL of a mixture solution in a ratio of 1:20 of an ionized water-soluble contrast medium, iohexol (300 mg/mL), and polyethylene glycol 300 was prepared. This volume represented approximately 28% of the blood volume of the animal. To inject the mixture, a dissection of the femoral artery and vein was done by unilateral inguinal incision. The retrograde cannulation of the femoral artery and the antegrade cannulation of the femoral vein were done both with a 6-French cannula introduced about 7 cm inside the vessels and connected to an injection pump (Medrad Vistron CT, Indianola, PA, USA). The cannulas were previously filled with the mixture to prevent injection of air bubbles. Half of the mixture was injected in each phase (arterial and venous) with a pressure gradient of 300 PSI and a flow rate of 30 mL/min (Fig. 2).

The PMCT images revealed two fractures of thyroid cartilage, one to the right side, associated with mild soft tissue swelling and one to the left that was located more dorsally (Fig. 3). The lack of some incisive tooth and periapical lyses in some pre-molar tooth were noted. The images revealed also air-fluid levels in the maxillary sinus (more evident in the right side) and the hyoid bone. There was also noted skin, subcutaneous and muscular laceration in the left hind limb, but no bone injuries were detected (Fig. 4). In the thoracic PMCT were seen

pleural effusion and alveolar pattern with air bronchograms associated with ground glass attenuation, more evident in the left side (Fig. 5).

Images also presented signs of decomposition of the body as gas in the right parietal region of the brain and in the abdominal cavity. In the PMCTA mild leakage of the contrast in the parietal and occipital region of the left hemisphere of the brain was observed.

After the PMCT procedure, the body was sent to a veterinary pathologist that performed the forensic necropsy blinded to results of the computed tomography exam. At external examination it was possible to observe that the left hind limb lesion was limited to skin and muscles, with no bone injuries. At macroscopic analysis, lungs, liver, kidneys, spleen and brain were in autolysis and there was foamy trachea secretion, compatible with pulmonary oedema. Forensic necropsy did not revealed the brain or free abdominal gas accumulation neither the thyroid cartilage fractures.

3. Discussion

This case report describes a PMCT and a successful PMCTA performed in a brown howler followed by conventional necropsy. The images revealed two sites of fractures of the thyroid cartilage that were not seen in the conventional necropsy. In human medicine it is very common to detect small fractures with post-mortem computed tomo-

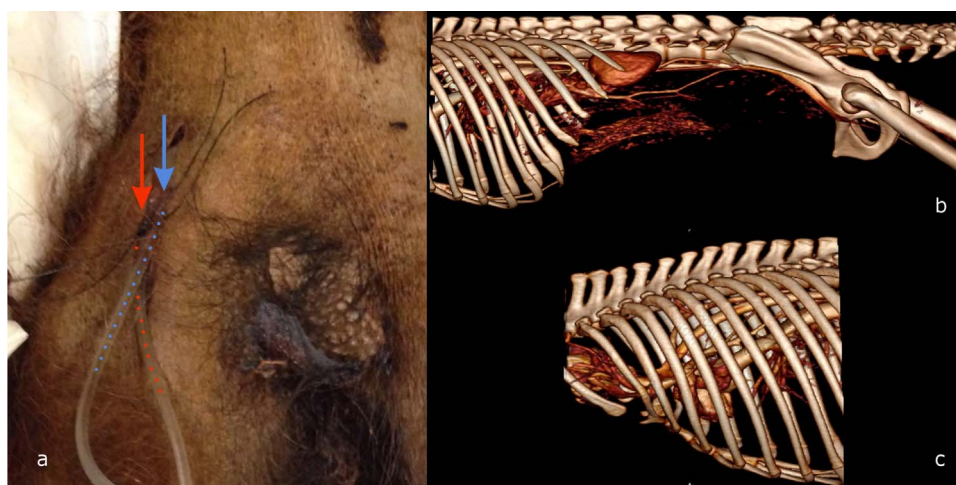

Fig. 2. a) A 6-French cannula was introduced about 7 cm inside the femoral artery (red arrow) and vein (blue arrow) of the monkey to inject the mixture of water-soluble contrast medium, iohexol, and polyethylene glycol. b and c) Volume-rendered PMCTA images of the abdominal and thoracic cavities respectively (left lateral aspect) showing the contrast in the vessels, kidney and heart. (For interpretation of the references to color in this figure legend, the reader is referred to the web version of this article).

Download English Version:

<https://daneshyari.com/en/article/4760804>

Download Persian Version:

<https://daneshyari.com/article/4760804>

[Daneshyari.com](https://daneshyari.com)