

## Author's Accepted Manuscript

Progressive Dyspnea in a Man with Recently Treated Presumed Endocarditis: The Usual Onset of Valvular Incompetence or More Complex Pathology?

Paul S. Pagel, Amber K. Zdanovec, Nathaniel S. Laden, G. Hossein Almassi



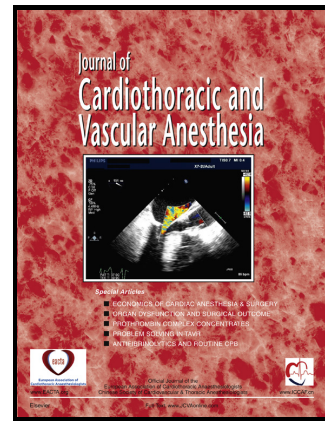

PII: S1053-0770(17)30477-9

DOI: <http://dx.doi.org/10.1053/j.jvca.2017.04.053>

Reference: YJCAN4135

To appear in: *Journal of Cardiothoracic and Vascular Anesthesia*

Cite this article as: Paul S. Pagel, Amber K. Zdanovec, Nathaniel S. Laden and G. Hossein Almassi, Progressive Dyspnea in a Man with Recently Treated Presumed Endocarditis: The Usual Onset of Valvular Incompetence or More Complex Pathology?, *Journal of Cardiothoracic and Vascular Anesthesia*, <http://dx.doi.org/10.1053/j.jvca.2017.04.053>

This is a PDF file of an unedited manuscript that has been accepted for publication. As a service to our customers we are providing this early version of the manuscript. The manuscript will undergo copyediting, typesetting, and review of the resulting galley proof before it is published in its final citable form. Please note that during the production process errors may be discovered which could affect the content, and all legal disclaimers that apply to the journal pertain.

**Progressive dyspnea in a man with recently treated presumed endocarditis: the usual onset of valvular incompetence or more complex pathology?**

Paul S. Pagel MD PhD, Amber K. Zdanovec MD, Nathaniel S. Laden MD,  
G. Hossein Almassi MD

From the Anesthesia (PSP, AKZ) and Cardiothoracic Surgery (NSL, GHA) Services, the Clement J. Zablocki Veterans Affairs Medical Center, Milwaukee, Wisconsin. This work was supported entirely by departmental funds. The authors have no conflicts of interest pursuant to this report.

**Running Title:** Mitral valve endocarditis and HCM

**Key Words:** Endocarditis; hypertrophic cardiomyopathy; mitral regurgitation; mitral valve; vegetation; persistent left superior vena cava; left ventricular outflow tract

**Submit all correspondence to:** Paul S. Pagel MD PhD, Clement J. Zablocki Veterans Affairs Medical Center, Anesthesia Service, 5000 W. National Avenue, Milwaukee, Wisconsin 53295. Phone: (414) 384-2000, extension 42417; Facsimile: (414) 384-2939; Electronic mail: [pspagel@mcw.edu](mailto:pspagel@mcw.edu)

A 51-year-old, 85 kg, 170 cm man with coronary artery disease, essential hypertension, hyperlipidemia, tobacco abuse, and obstructive sleep apnea was transferred to the authors'

Download English Version:

<https://daneshyari.com/en/article/8618270>

Download Persian Version:

<https://daneshyari.com/article/8618270>

[Daneshyari.com](https://daneshyari.com)