## **Accepted Manuscript**

Percutaneous Left Atrial Appendage Closure is Not Ready for Routine Clinical Use

John Mandrola, M.D, Andrew Foy, M.D, Gerald Naccarelli, M.D.

PII: \$1547-5271(17)31200-6

DOI: 10.1016/j.hrthm.2017.10.007

Reference: HRTHM 7340

To appear in: Heart Rhythm

Received Date: 24 February 2017

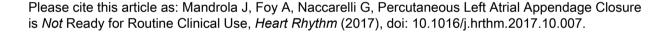

This is a PDF file of an unedited manuscript that has been accepted for publication. As a service to our customers we are providing this early version of the manuscript. The manuscript will undergo copyediting, typesetting, and review of the resulting proof before it is published in its final form. Please note that during the production process errors may be discovered which could affect the content, and all legal disclaimers that apply to the journal pertain.



## ACCEPTED MANUSCRIPT

1 2	Percutaneous Left Atrial Appendage Closure is <i>Not</i> Ready for Routine Clinical Use
3	John Mandrola, M.D.
4	Baptist Health Louisville
5	Andrew Foy, M.D. Gerald Naccarelli, M.D.
6	Penn State University College of Medicine, Hershey, PA
7	
8	Correspondence
9	John Mandrola; Baptist Health Louisville, 3900 Kresge Way, 40207
10	(e) john.mandrola@gmail.com
11	(f) 502-893-1391
12	(p) 502-893-7710
13	
14	Conflict of Interest: Mandrola, Foy: none. Naccarelli: consultant/Advisory
15	Board: Janssen, Daiichi Sankyo, GlaxoSmithKline, Astra Zeneca; Research support
16	Janssen
17	
18	Word count: 2487
19	
20	Keywords: atrial fibrillation, left atrial appendage, stroke, Watchman, left atrial
21	appendage occlusion,
22	
23	

## Download English Version:

## https://daneshyari.com/en/article/8660328

Download Persian Version:

https://daneshyari.com/article/8660328

<u>Daneshyari.com</u>