# Accepted Manuscript

Ablation of Epicardial Ventricular Tachycardia in a Chagasic Patient with Situs Inversus Totalis: A Case Report

Lucas Hollanda Oliveira, MD, Msc, Enia Coutinho, BSc, Msc, Marly Uellendahl, MD, PhD, Guilherme Ferreira, MD, Fabrizio Raimundi, BSc, Cristiano Dietrich, MD, Carlos Volponi, MD, Christian Moreno Luize, MD, Claudio Cirenza, MD, PhD, Angelo de Paola, MD, PhD



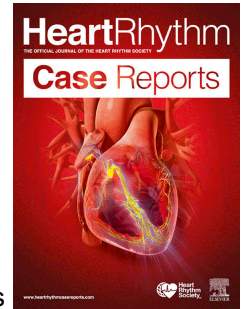

PII: S2214-0271(17)30109-4

DOI: [10.1016/j.hrcr.2017.05.015](https://doi.org/10.1016/j.hrcr.2017.05.015)

Reference: HRCR 387

To appear in: *HeartRhythm Case Reports*

Received Date: 21 January 2017

Revised Date: 29 April 2017

Accepted Date: 22 May 2017

Please cite this article as: Oliveira LH, Coutinho E, Uellendahl M, Ferreira G, Raimundi F, Dietrich C, Volponi C, Luize CM, Cirenza C, de Paola A, Ablation of Epicardial Ventricular Tachycardia in a Chagasic Patient with Situs Inversus Totalis: A Case Report, *HeartRhythm Case Reports* (2017), doi: 10.1016/j.hrcr.2017.05.015.

This is a PDF file of an unedited manuscript that has been accepted for publication. As a service to our customers we are providing this early version of the manuscript. The manuscript will undergo copyediting, typesetting, and review of the resulting proof before it is published in its final form. Please note that during the production process errors may be discovered which could affect the content, and all legal disclaimers that apply to the journal pertain.

## **Ablation of Epicardial Ventricular Tachycardia in a Chagasic Patient with Situs Inversus Totalis: A Case Report**

**Short title: VT in situs inversus totalis**

**Authors: Lucas Hollanda Oliveira MD<sup>a</sup>, Msc; Enia Coutinho BSc<sup>a</sup>, Msc; Marly Uellendahl MD, PhD<sup>a</sup>; Guilherme Ferreira MD<sup>a</sup>; Fabrizio Raimundi BSc<sup>a</sup>; Cristiano Dietrich MD<sup>a</sup>; Carlos Volponi MD<sup>a</sup>; Christian Moreno Luize MD<sup>a</sup>; Claudio Cirenza MD, PhD<sup>a</sup>; Angelo de Paola MD, PhD<sup>a</sup>**

From the <sup>a</sup>Federal University of São Paulo, São Paulo, Brazil,

**Corresponding Author: Lucas Hollanda Oliveira**

Department of Electrophysiology, Federal University of São Paulo, 715 Napoleão de Barros St , Vila Clementino, São Paulo, Brazil.

Fax: +55 11 5083-2171. Phone: +55 11 5080-3419.

E-mail: [lucas.hollanda78@gmail.com](mailto:lucas.hollanda78@gmail.com)

**Abbreviations:** VT = ventricular tachycardia, MRI = magnetic resonance imaging, LP = late potential, ECG = electrocardiogram

**Funding:** This work was supported by Biosense Webster and FAPESP (Fundação de Amparo a Pesquisa do Estado de São Paulo).

**Word count:** 1.807 words

**Key words:** situs inversus, ventricular tachycardia, epicardial mapping, chagas disease, catheter ablation

Download English Version:

<https://daneshyari.com/en/article/8660549>

Download Persian Version:

<https://daneshyari.com/article/8660549>

[Daneshyari.com](https://daneshyari.com)