Accepted Manuscript

Herpes zoster ophthalmicus and strabismus: a unique cause of secondary Brown syndrome

Kevin M. Broderick, MD, William R. Raymond, IV, MD, John H. Boden, MD

PII: \$1091-8531(17)30476-7

DOI: 10.1016/j.jaapos.2017.06.003

Reference: YMPA 2627

To appear in: Journal of AAPOS

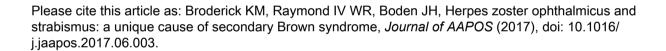

This is a PDF file of an unedited manuscript that has been accepted for publication. As a service to our customers we are providing this early version of the manuscript. The manuscript will undergo copyediting, typesetting, and review of the resulting proof before it is published in its final form. Please note that during the production process errors may be discovered which could affect the content, and all legal disclaimers that apply to the journal pertain.



ACCEPTED MANUSCRIPT

Herpes zoster ophthalmicus and strabismus: a unique cause of secondary Brown syndrome

Kevin M. Broderick, MD,^a William R. Raymond IV, MD,^b and John H. Boden, MD^c

Author affiliations: ^aOphthalmology Service, Brooke Army Medical Center, San Antonio, Texas; ^bOphthalmology Service, Madigan Army Medical Center, Tacoma, Washington; ^cOphthalmology Service, Fort Belvoir Community Hospital, Ft. Belvoir, Virginia

Disclaimer: The opinions in this manuscript are those solely of the authors and do not represent the views or official policies of the United States Army or Department of Defense.

Submitted August 19, 2016. Revision accepted February 2, 2017.

Correspondence: Kevin M. Broderick, MD, Ophthalmology Service, Brooke Army Medical Center, 3551 Roger Brooke Dr., Ft. Sam Houston, TX 78234 (email: kevin.m.broderick2.mil@mail.mil).

Word count: 1,006

Download English Version:

https://daneshyari.com/en/article/8792341

Download Persian Version:

https://daneshyari.com/article/8792341

Daneshyari.com