

Accepted Manuscript

Computed tomography and magnetic resonance imaging findings of pancreatic hamartoma: A case report and literature review

Yeo Eun Han, Beom Jin Park, Deuk Jae Sung, Min Ju Kim, Na Yeon Han, Ki Choon Sim, Sung Bum Cho, Joo Young Kim



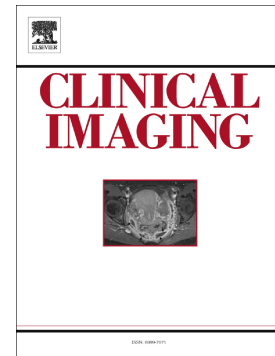

PII: S0899-7071(18)30171-2
DOI: doi:[10.1016/j.clinimag.2018.06.002](https://doi.org/10.1016/j.clinimag.2018.06.002)
Reference: JCT 8477
To appear in: *Clinical Imaging*
Received date: 17 October 2017
Revised date: 22 April 2018
Accepted date: 4 June 2018

Please cite this article as: Yeo Eun Han, Beom Jin Park, Deuk Jae Sung, Min Ju Kim, Na Yeon Han, Ki Choon Sim, Sung Bum Cho, Joo Young Kim , Computed tomography and magnetic resonance imaging findings of pancreatic hamartoma: A case report and literature review. *Jct* (2017), doi:[10.1016/j.clinimag.2018.06.002](https://doi.org/10.1016/j.clinimag.2018.06.002)

This is a PDF file of an unedited manuscript that has been accepted for publication. As a service to our customers we are providing this early version of the manuscript. The manuscript will undergo copyediting, typesetting, and review of the resulting proof before it is published in its final form. Please note that during the production process errors may be discovered which could affect the content, and all legal disclaimers that apply to the journal pertain.

Computed tomography and magnetic resonance imaging findings of pancreatic hamartoma: a case report and literature review

Yeo Eun Han, MD¹, Beom Jin Park, MD¹, Deuk Jae Sung, MD¹, Min Ju Kim, MD¹, Na Yeon Han, MD¹, Ki Choon Sim, MD¹, Sung Bum Cho, MD¹, Joo Young Kim, MD²

¹Department of Radiology, Anam Hospital, Korea University, College of Medicine, 73, Incheon-ro, Seongbuk-gu, Seoul 02841, Republic of Korea.

²Department of Pathology, Anam Hospital, Korea University, College of Medicine, 73, Incheon-ro, Seongbuk-gu, Seoul 02841, Republic of Korea.

Corresponding author:

Beom Jin Park, MD, PhD

Department of Radiology, Anam Hospital, Korea University, College of Medicine, 73, Incheon-ro, Seongbuk-gu, Seoul 02841, Republic of Korea.

Tel. 82-2-920-5567

Fax. 82-2-929-3796

E-mail: radiolbj226@gmail.com

Abstract

Pancreatic hamartoma is a rare benign malformation that resembles a neoplasm and may be mistaken for a malignancy. The imaging findings of pancreatic hamartoma are not well established, as only one radiological case report has been described since 1983. Herein, we discussed a case of

Download English Version:

<https://daneshyari.com/en/article/8821249>

Download Persian Version:

<https://daneshyari.com/article/8821249>

[Daneshyari.com](https://daneshyari.com)