### Accepted Manuscript

Fibroepithelial polyp causing urethral obstruction: Diagnosis by cystourethrogram

David H. Ballard, Kyle O. Rove, Douglas E. Coplen, Tiffany Y. Chen, Rebecca L. Hulett Bowling

PII: S0899-7071(18)30112-8

DOI: doi:10.1016/j.clinimag.2018.05.009

Reference: JCT 8456

To appear in:

Received date: 14 March 2018 Revised date: 2 May 2018 Accepted date: 11 May 2018

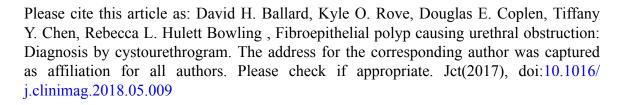

This is a PDF file of an unedited manuscript that has been accepted for publication. As a service to our customers we are providing this early version of the manuscript. The manuscript will undergo copyediting, typesetting, and review of the resulting proof before it is published in its final form. Please note that during the production process errors may be discovered which could affect the content, and all legal disclaimers that apply to the journal pertain.



## ACCEPTED MANUSCRIPT

# Fibroepithelial polyp causing urethral obstruction: diagnosis by cystourethrogram

David H. Ballard, MD<sup>1</sup>; Kyle O. Rove, MD<sup>2</sup>; Douglas E. Coplen, MD<sup>2</sup>; Tiffany Y. Chen, MD<sup>3</sup>; Rebecca L. Hulett Bowling, MD<sup>1</sup>

- 1- Mallinckrodt Institute of Radiology, Washington University School of Medicine, St. Louis, MO
- 2- Division of Pediatric Urology, Washington University in St. Louis, St. Louis Children's Hospital, St. Louis, MO, USA.
- 3- Department of Pathology, Washington University School of Medicine, St. Louis, MO

#### Running Title: Urethral fibroepithelial polyp

#### **Correspondence to:**

David H. Ballard, MD Mallinckrodt Institute of Radiology Washington University School of Medicine 510 S. Kingshighway Blvd Campus Box 8131 St. Louis, Missouri, 63110 Email: davidballard@wustl.edu

Eman: davidbanard@wusu.edu

Phone: (314) 226-5464; Fax: (314) 747-4671

Category: Case Report

**Manuscript Word Count:** 1063; **Abstract Word Count:** 53; **Number of Figures:** 4 (multiple parts); **Number of Tables:** 0

**DISCLOSURES/Compliance with ethical standards:** None – all authors claim no conflicts of interest or disclosures. No reportable funding was received for this study. This manuscript does not contain any human research by any of the authors.

#### **ABSTRACT**

Fibroepithelial polyps of the urethra are rare benign tumors that predominantly affect males in childhood or adolescence. In this report, we present a case of a 3-year-old boy in acute urinary retention with a urethral fibroepithelial polyp manifesting as a large filling defect on voiding cystourethrogram and successfully managed endoscopically with transurethral resection.

#### Download English Version:

## https://daneshyari.com/en/article/8821324

Download Persian Version:

https://daneshyari.com/article/8821324

Daneshyari.com