Accepted Manuscript

Title: Mucoceles of the lesser salivary glands in neonates demonstrate a particular clinicopathological pattern and mandate urgent management.

Author: Vassilios Mouravas Dimitrios Sfoungaris Irini Papageorgiou Chrysostomos Kepertis Ioannis Spyridakis



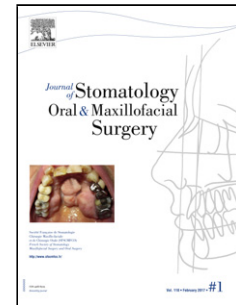

PII: S2468-7855(18)30040-5
DOI: <https://doi.org/doi:10.1016/j.jormas.2018.02.006>
Reference: JORMAS 151

To appear in:

Received date: 15-12-2017
Accepted date: 14-2-2018

Please cite this article as: Vassilios Mouravas Dimitrios Sfoungaris Irini Papageorgiou Chrysostomos Kepertis Ioannis Spyridakis Mucoceles of the lesser salivary glands in neonates demonstrate a particular clinicopathological pattern and mandate urgent management. (2018), <https://doi.org/10.1016/j.jormas.2018.02.006>

This is a PDF file of an unedited manuscript that has been accepted for publication. As a service to our customers we are providing this early version of the manuscript. The manuscript will undergo copyediting, typesetting, and review of the resulting proof before it is published in its final form. Please note that during the production process errors may be discovered which could affect the content, and all legal disclaimers that apply to the journal pertain.

Mucoceles of the lesser salivary glands in neonates demonstrate a particular clinicopathological pattern and mandate urgent management.

Vassilios Mouravas¹, Dimitrios Sfoungaris¹, Irimi Papageorgiou¹, Chrysostomos Kepertis¹, Ioannis Spyridakis¹

¹2nd Department of Paediatric Surgery
Aristotle University of Thessaloniki
General Hospital "Papageorgiou"
Ring Road Nea Efkarpia-Thessaloniki-Greece-56403

Vassilios Mouravas¹
Pediatric Surgeon, 2nd Department of Pediatric Surgery, Aristotle University of Thessaloniki, general hospital "Papageorgiou"
E-mail: vmouravas1@gmail.com

Dimitrios Sfoungaris¹, Assistant Professor (Corresponding author)
Pediatric Surgeon, 2nd Department of Pediatric Surgery, Aristotle University of Thessaloniki, general hospital "Papageorgiou"
E-mail: dsfouna@auth.gr, surgicalpediatrics@gmail.com
Present adress:
1st Department of Pediatric Surgery, Aristotle University of Thessaloniki, General Hospital "G. Gennimatas", 41,Ethnikis Amynis str., 54635 Thessaloniki, Greece.

Irimi Papageorgiou¹
Pediatric Surgeon, 2nd Department of Pediatric Surgery, Aristotle University of Thessaloniki, general hospital "Papageorgiou"
E-mail: irpapageorgiou@gmail.com
Present adress:
1st Department of Pediatric Surgery, Aristotle University of Thessaloniki, General Hospital "G. Gennimatas", 41,Ethnikis Amynis str., 54635 Thessaloniki, Greece.
hessaloniki, Greece.

Chrysostomos Kepertis¹
Pediatric Surgeon, 2nd Department of Pediatric Surgery, Aristotle University of Thessaloniki, general hospital "Papageorgiou"
E-mail: kepertis@otenet.gr

Ioannis Spyridakis¹
Assistant Professor, 2nd Department of Pediatric Surgery, Aristotle University of Thessaloniki, general hospital "Papageorgiou"
E-mail: ispyrida@auth.gr

This research did not receive any specific grant from funding agencies in the public, commercial, or not-for-profit sectors.

Download English Version:

<https://daneshyari.com/en/article/8924807>

Download Persian Version:

<https://daneshyari.com/article/8924807>

[Daneshyari.com](https://daneshyari.com)