

## Accepted Manuscript

Tumor budding is associated with poor prognosis of oral squamous cell carcinoma and histologically represents an epithelial–mesenchymal transition process

Kyoung-Ok Hong, Kyu-Young Oh, Wui-Jung Shin, Hye-Jung Yoon, Jae-Il Lee, Seong-Doo Hong



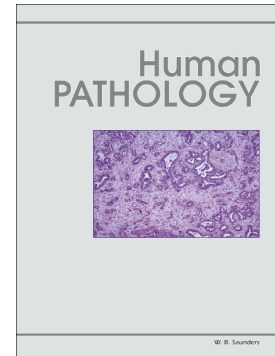

PII: S0046-8177(18)30222-3  
DOI: doi:[10.1016/j.humpath.2018.06.012](https://doi.org/10.1016/j.humpath.2018.06.012)  
Reference: YHUPA 4608  
To appear in: *Human Pathology*  
Received date: 14 February 2018  
Revised date: 29 May 2018  
Accepted date: 9 June 2018

Please cite this article as: Kyoung-Ok Hong, Kyu-Young Oh, Wui-Jung Shin, Hye-Jung Yoon, Jae-Il Lee, Seong-Doo Hong , Tumor budding is associated with poor prognosis of oral squamous cell carcinoma and histologically represents an epithelial–mesenchymal transition process. *Yhupa* (2018), doi:[10.1016/j.humpath.2018.06.012](https://doi.org/10.1016/j.humpath.2018.06.012)

This is a PDF file of an unedited manuscript that has been accepted for publication. As a service to our customers we are providing this early version of the manuscript. The manuscript will undergo copyediting, typesetting, and review of the resulting proof before it is published in its final form. Please note that during the production process errors may be discovered which could affect the content, and all legal disclaimers that apply to the journal pertain.

**Tumor budding is associated with poor prognosis of oral squamous cell carcinoma and histologically represents an epithelial–mesenchymal transition process**

Kyoung-Ok Hong†, Kyu-Young Oh†, Wui-Jung Shin, Hye-Jung Yoon, Jae-II Lee, Seong-Doo Hong\*

Department of Oral Pathology, School of Dentistry and Dental Research Institute, Seoul National University, Seoul 03080, Republic of Korea

**\*Corresponding Author: Seong-Doo Hong**

**Author Contributions**

† Kyoung-Ok Hong and Kyu-Young Oh contributed equally to this study.

**Address:** Department of Oral Pathology, School of Dentistry and Dental Research Institute, Seoul National University, Seoul 03080, Republic of Korea

**Office telephone:** 82-2-740-8682, **Fax:** 82-2-764-6088

**E-mail:** [hongsd@snu.ac.kr](mailto:hongsd@snu.ac.kr).

**Keywords:** Tumor budding, epithelial–mesenchymal transition (EMT), Snail, Twist, oral squamous cell carcinoma

**Running head:** Tumor budding and EMT regulators of OSCC

**Acknowledgments**

This work was supported by the Basic Science Research Program through the National Research Foundation of Korea (NRF) funded by the Ministry of Science, ICT, and future Planning [2017R1D1A1B03029317].

**Conflict of interests**

The authors have no competing financial interests.

Download English Version:

<https://daneshyari.com/en/article/10091009>

Download Persian Version:

<https://daneshyari.com/article/10091009>

[Daneshyari.com](https://daneshyari.com)