

## Accepted Manuscript

Poor Prognostic Impact of FGF4 Amplification in Patients with Esophageal Squamous Cell Carcinoma

Jie Huang, Qi Song, Hao Wang, Haixing Wang, Chen Xu, Xin Wang, Zhengzeng Jiang, Yanqiu Wang, Yifan Xu, Jieakesu Su, Haiying Zeng, Lijie Tan, Hongguang Zhu, Dongxian Jiang, Yingyong Hou



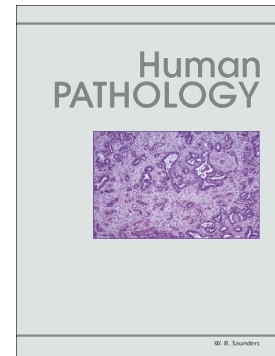

PII: S0046-8177(18)30219-3  
DOI: doi:[10.1016/j.humpath.2018.06.009](https://doi.org/10.1016/j.humpath.2018.06.009)  
Reference: YHUPA 4605  
To appear in: *Human Pathology*  
Received date: 1 February 2018  
Revised date: 4 June 2018  
Accepted date: 9 June 2018

Please cite this article as: Jie Huang, Qi Song, Hao Wang, Haixing Wang, Chen Xu, Xin Wang, Zhengzeng Jiang, Yanqiu Wang, Yifan Xu, Jieakesu Su, Haiying Zeng, Lijie Tan, Hongguang Zhu, Dongxian Jiang, Yingyong Hou , Poor Prognostic Impact of FGF4 Amplification in Patients with Esophageal Squamous Cell Carcinoma. Yhupa (2018), doi:[10.1016/j.humpath.2018.06.009](https://doi.org/10.1016/j.humpath.2018.06.009)

This is a PDF file of an unedited manuscript that has been accepted for publication. As a service to our customers we are providing this early version of the manuscript. The manuscript will undergo copyediting, typesetting, and review of the resulting proof before it is published in its final form. Please note that during the production process errors may be discovered which could affect the content, and all legal disclaimers that apply to the journal pertain.

**Poor Prognostic Impact of *FGF4* Amplification in Patients with Esophageal Squamous Cell Carcinoma**

Running title: *FGF4* Amplification Identify ESCC with A Poor Prognosis

Jie Huang MD<sup>a,\*</sup>, Qi Song MD<sup>a,\*</sup>, Hao Wang MD<sup>b</sup>, Haixing Wang MM<sup>a</sup>, Chen Xu PhD<sup>a</sup>, Xin Wang MM<sup>a</sup>, Zhengzeng Jiang MM<sup>a</sup>, Yanqiu Wang MM<sup>a</sup>, Yifan Xu BS<sup>a</sup>, Jieakesu Su BS<sup>a</sup>, Haiying Zeng BS<sup>a</sup>, Lijie Tan PhD<sup>b</sup>, Hongguang Zhu MD, PhD<sup>c</sup>, Dongxian Jiang MM<sup>a,#</sup>, and Yingyong Hou MD, PhD<sup>a,c,d,#</sup>

<sup>a</sup>Department of Pathology, Zhongshan Hospital, Fudan University, Shanghai 200032, P. R. China,

<sup>b</sup>Department of Thoracic Surgery, Zhongshan Hospital, Fudan University, Shanghai 200032, P. R. China,

<sup>c</sup>Department of Pathology, School of Basic Medical Sciences & Zhongshan Hospital, Fudan University, Shanghai 200032, P. R. China,

<sup>d</sup>Department of Pathology, Qingpu Branch of Zhongshan Hospital, Fudan University, Shanghai 201700, P. R. China

\*These authors contributed equally to this work.

Corresponding author: Yingyong Hou, Department of Pathology, Zhongshan Hospital, Fudan University, Shanghai 200032. Department of Pathology, School of Basic Medical Sciences & Zhongshan Hospital, Fudan University, Shanghai 200032. Department of Pathology, Qingpu Branch of Zhongshan Hospital, Fudan University, Shanghai 201700, P. R. China. Phone: +8602164041990. Fax: +8602164038038. Email: houyingyong@aliyun.com.

Dongxian Jiang, Department of Pathology, Zhongshan Hospital, Fudan University, Shanghai 200032, P. R. China. Phone: +8602164041990. Fax: +8602164038038. Email: jiangdongxian3@aliyun.com.

Conflict of interest disclosure

The authors declare no competing financial interests.

Download English Version:

<https://daneshyari.com/en/article/10091020>

Download Persian Version:

<https://daneshyari.com/article/10091020>

[Daneshyari.com](https://daneshyari.com)