

# Accepted Manuscript

Cephalic venous aneurysm in the wrist

Joanna K. Weeks, Robert J. Strauch, Renu K. Virk, Tony T. Wong



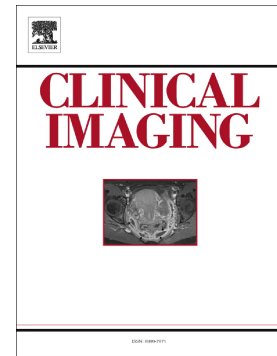

PII: S0899-7071(18)30190-6  
DOI: doi:[10.1016/j.clinimag.2018.07.001](https://doi.org/10.1016/j.clinimag.2018.07.001)  
Reference: JCT 8494  
To appear in: *Clinical Imaging*  
Received date: 12 February 2018  
Revised date: 15 May 2018  
Accepted date: 4 July 2018

Please cite this article as: Joanna K. Weeks, Robert J. Strauch, Renu K. Virk, Tony T. Wong , Cephalic venous aneurysm in the wrist. *Jct* (2018), doi:[10.1016/j.clinimag.2018.07.001](https://doi.org/10.1016/j.clinimag.2018.07.001)

This is a PDF file of an unedited manuscript that has been accepted for publication. As a service to our customers we are providing this early version of the manuscript. The manuscript will undergo copyediting, typesetting, and review of the resulting proof before it is published in its final form. Please note that during the production process errors may be discovered which could affect the content, and all legal disclaimers that apply to the journal pertain.

## Cephalic Venous Aneurysm in the Wrist

Joanna K. Weeks<sup>a</sup>, Robert J. Strauch<sup>b</sup>, Renu K. Virk<sup>c</sup>, Tony T. Wong<sup>a</sup>

a. Department of Radiology  
New York-Presbyterian Hospital at Columbia University  
622 West 168<sup>th</sup> St., MC-28  
New York, NY 10032 USA

b. Department of Orthopedic Surgery  
New York-Presbyterian Hospital at Columbia University  
622 West 168<sup>th</sup> Street  
PH 11-1119  
New York, NY 10032 USA

c. Department of Pathology and Cell Biology  
New York-Presbyterian Hospital at Columbia University  
630 West 168<sup>th</sup> Street  
PH Stem 15-124  
New York, NY 10032 USA

Corresponding Author:

Tony T. Wong

ttw2105@cumc.columbia.edu

Address:  
New York-Presbyterian Hospital - Columbia  
Department of Radiology  
622 West 168<sup>th</sup> St., MC-28  
New York, NY 10032

Download English Version:

<https://daneshyari.com/en/article/10097314>

Download Persian Version:

<https://daneshyari.com/article/10097314>

[Daneshyari.com](https://daneshyari.com)