Accepted Manuscript

Right Ventricular Lead Perforation through the Septum, Left Ventricle and Pleura,
managed by an Open Surgical Approach

Alexander Iribarne, MD, MS, Rajbir S. Sangha, MD, Ian C. Bostock, MD, MS, Eric S.
Rothstein, MD, Jock N. McCullough, MD



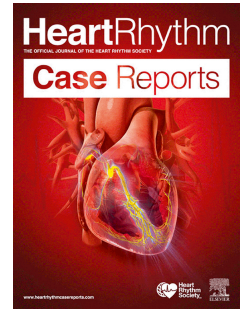

PII: S2214-0271(18)30078-2

DOI: [10.1016/j.hrcr.2018.05.004](https://doi.org/10.1016/j.hrcr.2018.05.004)

Reference: HRCR 540

To appear in: *HeartRhythm Case Reports*

Received Date: 12 February 2018

Revised Date: 11 May 2018

Accepted Date: 16 May 2018

Please cite this article as: Iribarne A, Sangha RS, Bostock IC, Rothstein ES, McCullough JN, Right Ventricular Lead Perforation through the Septum, Left Ventricle and Pleura, managed by an Open Surgical Approach, *HeartRhythm Case Reports* (2018), doi: 10.1016/j.hrcr.2018.05.004.

This is a PDF file of an unedited manuscript that has been accepted for publication. As a service to our customers we are providing this early version of the manuscript. The manuscript will undergo copyediting, typesetting, and review of the resulting proof before it is published in its final form. Please note that during the production process errors may be discovered which could affect the content, and all legal disclaimers that apply to the journal pertain.

Right Ventricular Lead Perforation through the Septum, Left Ventricle and Pleura, managed by an Open Surgical Approach

Alexander Iribarne, MD, MS;^{1,2} Rajbir S Sangha, MD³; Ian C Bostock, MD, MS¹; Eric S Rothstein, MD³; Jock N McCullough, MD¹

¹Section of Cardiac Surgery, Dartmouth-Hitchcock Medical Center, Lebanon, NH

²The Dartmouth Institute for Health Policy and Clinical Practice, Lebanon, NH

³Section of Cardiovascular Medicine, Dartmouth-Hitchcock Medical Center, Lebanon, NH

Short title: Right Ventricular Lead Perforation through the Septum

Address for correspondence:

Alexander Iribarne

1 Medical Center Drive

Section of Cardiac Surgery

Dartmouth-Hitchcock Medical Center, Lebanon, NH 03766 USA

Phone: +1-603-650-7390 · Fax: +1-603-650-6346

E-mail: Alexander.Iribarne@hitchcock.org

Total word count: 1232

Financial support: Dartmouth-Hitchcock Medical Center Department of Surgery

The authors report that they have no relevant relationships to disclose.

Keywords:

Ventricular perforation, pacemaker complications, septal perforation, lead perforation, ventricular lead complication

Download English Version:

<https://daneshyari.com/en/article/10213092>

Download Persian Version:

<https://daneshyari.com/article/10213092>

[Daneshyari.com](https://daneshyari.com)