

Accepted Manuscript

Assessment of quiet T2 weighted PROPELLER sequence in pediatric abdominal imaging

Ethan Zaccagnino, Craig Devincent, Nattinee Leelakanok, Andrew S. Phelps, Matthew Zapala, Pauline Wong Worters, Jesse Courtier



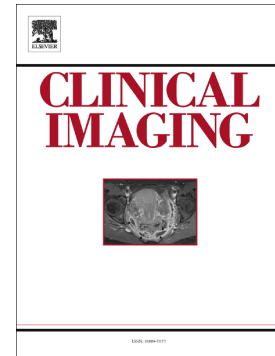

PII: S0899-7071(18)30254-7
DOI: doi:[10.1016/j.clinimag.2018.09.014](https://doi.org/10.1016/j.clinimag.2018.09.014)
Reference: JCT 8550
To appear in: *Clinical Imaging*
Received date: 28 March 2018
Revised date: 19 September 2018
Accepted date: 20 September 2018

Please cite this article as: Ethan Zaccagnino, Craig Devincent, Nattinee Leelakanok, Andrew S. Phelps, Matthew Zapala, Pauline Wong Worters, Jesse Courtier , Assessment of quiet T2 weighted PROPELLER sequence in pediatric abdominal imaging. Jct (2018), doi:[10.1016/j.clinimag.2018.09.014](https://doi.org/10.1016/j.clinimag.2018.09.014)

This is a PDF file of an unedited manuscript that has been accepted for publication. As a service to our customers we are providing this early version of the manuscript. The manuscript will undergo copyediting, typesetting, and review of the resulting proof before it is published in its final form. Please note that during the production process errors may be discovered which could affect the content, and all legal disclaimers that apply to the journal pertain.

Assessment of Quiet T2 Weighted PROPELLER Sequence in Pediatric Abdominal Imaging

Ethan Zaccagnino¹, Craig Devincent², Nattinee Leelakanok³, Andrew S Phelps², Matthew Zapala², Pauline Wong Worters⁴, and Jesse Courtier²

¹University of California San Francisco, San Francisco, CA, United States, ²Radiology, UCSF Benioff Children's Hospital, San Francisco, CA, United States, ³Chulalongkorn University and King Chulalongkorn Memorial Hospital, Thai Red Cross Society, Bangkok, Thailand, ⁴MR Applications, GE Healthcare, Menlo Park, CA, United States

Download English Version:

<https://daneshyari.com/en/article/11021872>

Download Persian Version:

<https://daneshyari.com/article/11021872>

[Daneshyari.com](https://daneshyari.com)