

Accepted Manuscript

EWSR1-NFATC2 Gene Fusion in a Soft Tissue Tumor with Epithelioid Round Cell Morphology and Abundant Stroma: A Case Report and Review of the Literature

Jarish N. Cohen, Amit J. Sabnis, Gregor Krings, Soo-Jin Cho, Andrew E. Horvai, Jessica L. Davis



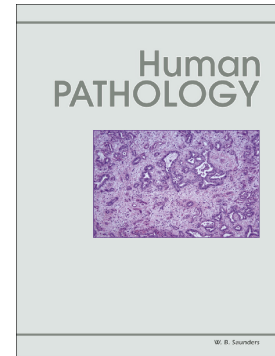

PII: S0046-8177(18)30097-2
DOI: doi:[10.1016/j.humpath.2018.03.020](https://doi.org/10.1016/j.humpath.2018.03.020)
Reference: YHUPA 4522

To appear in:

Received date: 18 December 2017
Revised date: 6 March 2018
Accepted date: 16 March 2018

Please cite this article as: Jarish N. Cohen, Amit J. Sabnis, Gregor Krings, Soo-Jin Cho, Andrew E. Horvai, Jessica L. Davis , EWSR1-NFATC2 Gene Fusion in a Soft Tissue Tumor with Epithelioid Round Cell Morphology and Abundant Stroma: A Case Report and Review of the Literature. The address for the corresponding author was captured as affiliation for all authors. Please check if appropriate. Yhupa(2018), doi:[10.1016/j.humpath.2018.03.020](https://doi.org/10.1016/j.humpath.2018.03.020)

This is a PDF file of an unedited manuscript that has been accepted for publication. As a service to our customers we are providing this early version of the manuscript. The manuscript will undergo copyediting, typesetting, and review of the resulting proof before it is published in its final form. Please note that during the production process errors may be discovered which could affect the content, and all legal disclaimers that apply to the journal pertain.

***EWSR1-NFATC2* Gene Fusion in a Soft Tissue Tumor with Epithelioid
Round Cell Morphology and Abundant Stroma: A Case Report and Review
of the Literature**

Jarish N. Cohen MD, PhD,¹ Amit J. Sabnis, MD,³ Gregor Krings, MD, PhD,^{1,2}
Soo-Jin Cho, MD, PhD,¹ Andrew E. Horvai, MD, PhD,¹ Jessica L. Davis, MD¹

¹University of California, San Francisco, Department of Pathology

²University of California, San Francisco, Clinical Cancer Genomics Laboratory

³University of California, San Francisco, Department of Pediatrics, Division of
Hematology-Oncology

Correspondence: Jessica Davis, MD (Jessica.Davis@ucsf.edu), Portland, OR,
97239. Phone: 503-494-6776, Fax: 503-494-6787

Keywords: *EWSR1*, *NFATC2*, Ewing sarcoma, myoepithelial, soft tissue, bone

Running title: *EWSR1-NFATC2* Epithelioid Round Cell Tumors

Download English Version:

<https://daneshyari.com/en/article/11030552>

Download Persian Version:

<https://daneshyari.com/article/11030552>

[Daneshyari.com](https://daneshyari.com)