

Accepted Manuscript

P16-positive cystic squamous cell carcinoma in midline neck: metastasis from oropharynx or primary carcinoma arising from thyroglossal duct cyst?

Songlin Zhang, Hong D. Xiao, Zhenjian Cai, Michael Covinsky, Karan Saluja, Maria O Patino, Xinmin Liu, Hui Zhu



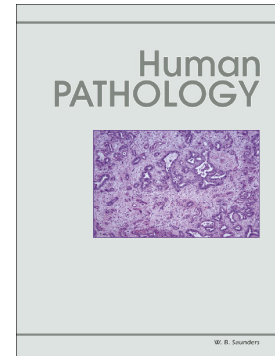

PII: S0046-8177(18)30079-0
DOI: doi:[10.1016/j.humpath.2018.03.002](https://doi.org/10.1016/j.humpath.2018.03.002)
Reference: YHUPA 4504

To appear in:

Received date: 14 September 2017
Revised date: 23 January 2018
Accepted date: 2 March 2018

Please cite this article as: Songlin Zhang, Hong D. Xiao, Zhenjian Cai, Michael Covinsky, Karan Saluja, Maria O Patino, Xinmin Liu, Hui Zhu , P16-positive cystic squamous cell carcinoma in midline neck: metastasis from oropharynx or primary carcinoma arising from thyroglossal duct cyst?. The address for the corresponding author was captured as affiliation for all authors. Please check if appropriate. Yhupa(2018), doi:[10.1016/j.humpath.2018.03.002](https://doi.org/10.1016/j.humpath.2018.03.002)

This is a PDF file of an unedited manuscript that has been accepted for publication. As a service to our customers we are providing this early version of the manuscript. The manuscript will undergo copyediting, typesetting, and review of the resulting proof before it is published in its final form. Please note that during the production process errors may be discovered which could affect the content, and all legal disclaimers that apply to the journal pertain.

P16-positive cystic squamous cell carcinoma in midline neck: metastasis from oropharynx or primary carcinoma arising from thyroglossal duct cyst?

Songlin Zhang, MD PhD¹; Hong D. Xiao, MD PhD²; Zhenjian Cai, MD PhD¹; Michael Covinsky, MD¹; Karan Saluja, MD¹; Maria O Patino, MD³; Xinmin Liu, MD^{1,4}; Hui Zhu MD, PhD¹

1. Department of Pathology and Laboratory Medicine, University of Texas Health Science Center at Houston. 6431 Fannin Street, Houston, TX, 77030
2. Department of Pathology, Providence Portland Medical Center. 4805 NE Glisan Street, Portland, OR, 97213
3. Department of Diagnostic and Interventional Imaging, University of Texas Health Science Center at Houston. 6431 Fannin Street, Houston, TX, 77030
4. Department of Gynecology, Guang'anmen Hospital, China Academy of Chinese Medical Sciences, Beijing, China, 100053

Running title: p16-positive cystic squamous cell carcinoma in midline neck

Keywords: cystic squamous cell carcinoma, thyroglossal duct cyst, HPV-related squamous cell carcinoma, p16 immunohistochemistry, carcinoma arising from thyroglossal duct cyst

Corresponding author: Hui Zhu MD PhD

Email: hui.zhu@uth.tmc.edu

Phone: (713)-500-5340

Address: 6431 Fannin Street, MSB 2.290, Houston, TX 77030

Disclosure/Conflict of interest None of the authors have any conflicts of interest to disclose

Ethical Approval This article does not contain any studies with human participants or animals performed by any of the authors.

Download English Version:

<https://daneshyari.com/en/article/11030553>

Download Persian Version:

<https://daneshyari.com/article/11030553>

[Daneshyari.com](https://daneshyari.com)