Available online at www.sciencedirect.com

ScienceDirect

journal homepage: www.elsevier.com/locate/IPEJ

Bidirectional ventricular tachycardia of unusual etiology

Praloy Chakraborty [a,*], *Bhavna Kaul* [b], *Kausik Mandal* [c], *H.S. Isser* [a], *Sandeep Bansal* [a], *Anandaraja Subramanian* [d]

[a] *Department of Cardiology, Vardhaman Mahavir Medical College and Safdarjang Hospital, Delhi, India*
[b] *Department of Neurology, Vardhaman Mahavir Medical College and Safdarjang Hospital, Delhi, India*
[c] *Department of Medical Genetics, Sanjay Gandhi Postgraduate Institute of Medical Sciences, Lucknow, India*
[d] *Department of Cardiology, Indira Gandhi Government General Hospital and Postgraduate Institute, Pondicherry, India*

ARTICLE INFO

Article history:
Available online 23 February 2016

ABSTRACT

Bidirectional ventricular tachycardia (BDVT) is a rare form of ventricular arrhythmia, characterized by changing QRS axis of 180 degrees. Digitalis toxicity is considered as commonest cause of BDVT; other causes include aconite toxicity, myocarditis, myocardial infarction, metastatic cardiac tumour and cardiac channelopathies. We describe a case of BDVT in a patient with Anderson-Tawil syndrome.

Case report

An 11 years old boy was brought with complaints of exercise induced palpitation. There was no associated dyspnoea, chest discomfort or syncope. He was hemodynamically stable. Physical examination was unremarkable except for tachycardia. ECG (Fig. 2) showed bidirectional ventricular tachycardia with right bundle branch block morphology. Tachycardia was terminated with combination of oral beta blocker and Flecainide. ECG in normal sinus rhythm (Fig. 3) showed normal QT interval with prominent U wave in V3–V4. There was no family history of similar complaints or history of sudden death in family. There was no history of substance abuse or drug intake. There was no obvious dysmorphic features except small proximal phalanges of little fingers of both hands, giving an impression of fifth finger clinodactyly (Fig. 1). The child's height was normal as per his age and mid-parental height. There was no history suggestive of muscle weakness. Routine biochemical investigations including serum electrolytes, troponin T and BNP were normal. Echocardiography revealed normal bi-ventricular function and structurally normal heart. Differential diagnosis of Catecholaminergic Polymorphic Ventricular Tachycardia and Anderson-Tawil syndrome (ATS) were entertained. The patient was sent for neuro-electrophysiological examination. Routine nerve conduction studies and electromyography were normal. Exercise testing, carried out after prolonged exercise, showed initial increase in compound muscle action potential (CMAP) amplitude with a progressive drop and slow recovery. In view of genetic heterogeneity for bidirectional VT, genomic DNA was subjected to exome sequencing by Next Generation

* Corresponding author. Department of Cardiology, VMMC and Safdarjang Hospital, Delhi, Pin code: 110029, India.
E-mail address: praloyc@hotmail.com (P. Chakraborty).
Peer review under responsibility of Indian Heart Rhythm Society.
http://dx.doi.org/10.1016/j.ipej.2016.02.007

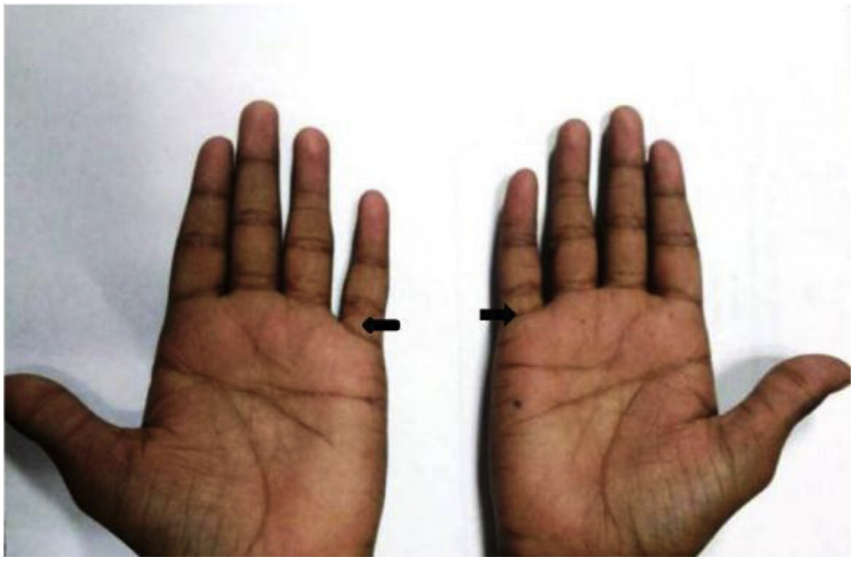

Fig. 1 – Hands showing small proximal phalanges of both little fingers (Arrow).

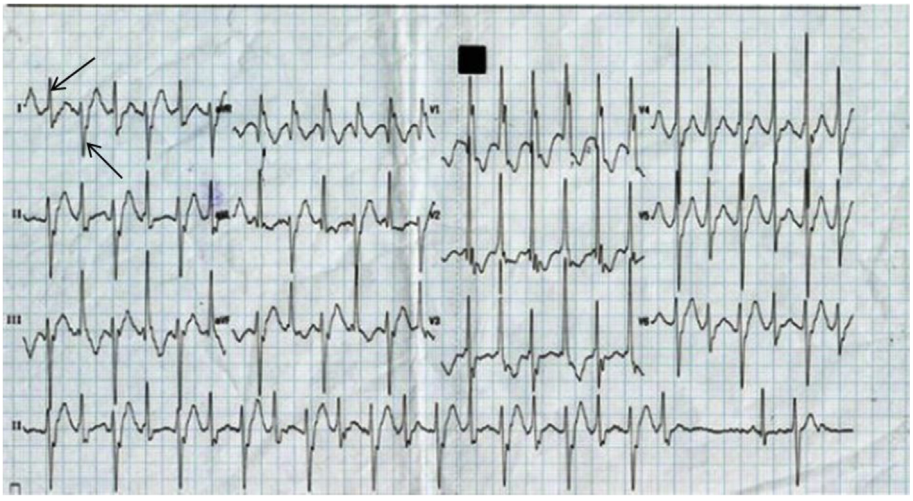

Fig. 2 – ECG showing Bi-directional Ventricular Tachycardia with RBBB morphology and alternate change in frontal axis (Arrow).

sequencing (NGS) technique. Genes responsible for catecholaminergic polymorphic ventricular tachycardia (CPVT) and Anderson-Tawil syndrome were analysed for sequence variations. The patient was found to harbour a known, pathogenic, heterozygous variant p.Arg218Trp caused by a substitution (c.652C > T) in exon 2 of the KCNJ2 gene. Both parents were screened for the same variation by Sanger sequencing. None of them was found to harbour this variation, suggesting that the variation is denovo in the affected child.

Discussion

A variety of clinical conditions have been implicated in the generation of bidirectional VT. Apart from digitalis toxicity, other etiologies include myocarditis, myocardial infarction [1], metastatic cardiac tumour [2], herbal aconite poisoning and cardiac channelopathies i.e. catecholaminergic polymorphic VT (CPVT) and Anderson-Tawil syndrome (ATS). Absence of drug or herbal medicine intake, structurally normal heart with normal bi-ventricular function pointed towards Channelopathy in our patient. In ATS, unlike CPVT, ventricular arrhythmias are associated with extra cardiac manifestations like episodic flaccid muscle weakness and dysmorphic features [3]. Characteristic dysmorphologies include low-set ears, hypertelorism, small mandible, clinodactyly and syndactyly. Our patient did not have any of the described dysmorphic features except fifth finger clinodactyly. In 60% patients (also called Type 1 ATS) pathogenic mutation in KCNJ2 gene is evident. Reduced IK1 resulting from KCNJ2 mutations alters late cardiac repolarization and leads to both distinctive T-U wave morphology and an increased propensity to ventricular arrhythmias. In a series by Haruna et al. [4], 30% patients