Allergologia et immunopathologia

Sociedad Española de Inmunología Clínica,
Alergología y Asma Pediátrica

www.elsevier.es/ai



ORIGINAL ARTICLE

Pulmonary computed tomography scan findings in chronic granulomatous disease

S.A. Mahdaviani^a, P. Mehrian^{b,*}, A. Najafi^b, S. Khalilzadeh^a, S. Eslampanah^a,
A. Nasri^b, M. Bakhshayesh Karam^a, N. Rezaei^c, A.A. Velayati^d

^a Pediatric Respiratory Diseases Research Center, National Research Institute of Tuberculosis and Lung Diseases (NRITLD), Shahid Beheshti University of Medical Sciences, Tehran, Iran

^b Chronic Respiratory Diseases Research Center, National Research Institute of Tuberculosis and Lung Diseases (NRITLD), Shahid Beheshti University of Medical Sciences, Tehran, Iran

^c Research Center for Immunodeficiencies, Children's Medical Center, Department of Immunology, School of Medicine, Tehran University of Medical Sciences, Tehran, Iran

^d Clinical Tuberculosis and Epidemiology Research Center, National Research Institute of Tuberculosis and Lung Diseases (NRITLD), Shahid Beheshti University of Medical Sciences, Tehran, Iran

Received 19 February 2013; accepted 23 April 2013

Available online 12 July 2013

KEYWORDS

Chronic
granulomatous
disease;
Computed
tomography;
Bronchiectasis;
Pulmonary nodules;
Respiratory infections

Abstract

Background: Chronic granulomatous disease is a phagocyte defect, characterised by recurrent infections in different organs due to a defect in NADPH oxidase complex. This study was performed to investigate pulmonary problems of CGD in a group of patients who underwent computed tomography (CT) scan.

Methods: Computed tomography scan was performed in 24 patients with CGD. The findings of the CT scan were documented in all of these patients.

Results: Areas of consolidation and scan formation were the most common findings, which were detected in 79% of the patients. Other abnormalities in order of frequencies were as follows: small pulmonary nodules (58%); mediastinal lymphadenopathy (38%); pleural thickening (25%); unilateral hilar lymphadenopathy (25%); axillary lymphadenopathy (21%); bronchiectasis (17%); abscess formation (17%); pulmonary large nodules or masses (8%); and free pleural effusion (8%).

Conclusion: The pulmonary CT scans of the patients with CGD demonstrated a variety of respiratory abnormalities in the majority of the patients. While recurrent respiratory infections and abscesses are considered as prominent features of CGD, early diagnosis and precise check-up of the respiratory systems are needed to prevent further pulmonary complications.

© 2013 SEICAP. Published by Elsevier España, S.L.U. All rights reserved.

* Corresponding author.

E-mail address: Payaman2000@yahoo.com (P. Mehrian).

Introduction

Chronic granulomatous disease (CGD), which was first introduced as fatal granulomatous disease of childhood in the 1950s,¹ results from defects in NADPH oxidase complex, the enzyme responsible for production of superoxide anion and downstream antimicrobial oxidant metabolites. Five different genes have been identified so far which have mutations that lead to CGD.² X-linked type of the disease is caused by a defect in gp91^{phox} subunit of the enzyme, which consists in about 70% of the cases. Other less common mutations in CGD patients are inherited in autosomal recessive pattern, including p47^{phox}, p67^{phox}, p22^{phox}, and p40^{phox}.^{2,3} As an inherited immunodeficiency, CGD presents with a wide range of clinical variability. Bacterial and fungal infections and granuloma formation due to abnormally exuberant inflammatory responses in multiple organs are the main manifestations of the disease,⁴ which mainly present in the respiratory system, followed by lymph nodes, cutaneous, gastrointestinal system.^{5,6} *Staphylococcus aureus*, *Burkholderia cepacia*, *Serratia marcescens*, *Nocardia*, and *aspergillus* spp. are considered as the major organisms responsible for infections in CGD patients worldwide. However, involvement with *Bacillus Calmette-Guérin* (BCG), tuberculosis, and *Salmonella* has been reported in some countries.^{3,4,7,8} Pneumonia seems to be the most prevalent infectious lung manifestation of CGD patients, while about half of the patients could suffer from lower respiratory tract infections; meanwhile abscess formation is also common in CGD. Other less common lung involvements are pleural effusion, bronchiectasis, and bronchitis.^{5,9–11} It seems that repeated infections or unregulated airways inflammation can lead to granulomatous and autoimmune manifestations. Imbalance of pro-inflammatory and anti-inflammatory mediators may be the trigger of deregulated inflammation in CGD.¹²

It should be emphasised that early diagnosis and rapid treatment of infections are critical in CGD. Prophylaxis with antibacterial and mould-active antifungal agents and administration of interferon- γ has significantly improved the prognosis of patients with CGD during recent decades.¹³ Although allogeneic haematopoietic stem cell transplant (HSCT) is considered as the only curative therapy for CGD, its indications remain controversial.¹⁴ As respiratory problems in CGD could be associated with some non-specific symptoms, understanding on the pattern of infection, inflammation, and granuloma formation could provide a clue for diagnosis of possible complication. The aim of this study was to assess findings of computed tomography (CT) scan in a group of patients with CGD who suffered from respiratory manifestations.

Patients and methods

This survey was conducted on 24 patients with confirmed diagnosis of CGD, who had been referred to the National Research Institute of Tuberculosis and Lung Diseases, Masih Daneshvari Hospital, Shahid Beheshti University of Medical Sciences, Tehran, Iran (the main referral centre for pulmonary diseases in the country) over a 10-year period

(October 2001–April 2012). The diagnosis of CGD was verified according to determination of abnormal neutrophil function test evaluated by nitro blue tetrazolium (NBT) test in two consecutive tests, in which an absent reaction or a reaction of <5% cells was characteristics of CGD.¹⁵ We retrospectively evaluated the CT scan findings of all these patients. The CT scans were carried out by using a single detector scanner (HiSpeed, GE Healthcare) at end-inspiration phase. Three expert chest radiologists in consensus reported the chest CT scan findings, by using a designed chart, which included presence or absence of nodules, abscess, axillary or mediastinal or hilar lymphadenopathy, bronchiectasis, ground-glass opacity, consolidation, pleural effusion or thickening, chest wall extension, and scar formation. In accordance with the standardised nomenclature,¹⁶ consolidation was considered as a homogenous augmentation in lung parenchyma attenuation that obscures the borders of the airway walls and vessels; ground glass appearance was reported as a homogenous, hazy region of increased attenuation without obscuration of bronchovascular markings; pleural effusion was considered as fluid within the pleural cavity, which was detected by CT scan. Lymphadenopathy was defined as enlarged hilar or mediastinal lymph node detectable by CT scan. Bronchiectasis was defined as irreversible dilatation of a bronchus.

Results

Twenty-four patients' CGD (14 male and 10 female), with mean age of 4.2 ± 1.5 years at the time of diagnosis, were investigated in this study. The mean age of the patients at the time of recent admission was 17.4 ± 5.7 years. The main reason of admission in 21 cases was respiratory tract infections and in the remaining three cases were skin, liver, and spleen abscesses, respectively. In all of these patients, abnormal chest CT findings were detected. Areas of consolidation were detected in 19 patients (Fig. 1). Chest CT scans showed ground-glass opacities in fourteen patients, mainly involving the lower lobes. Tiny pulmonary nodules in a random distribution were found in 14 patients (Fig. 2). Larger pulmonary nodules were detected in two cases. In CT of four

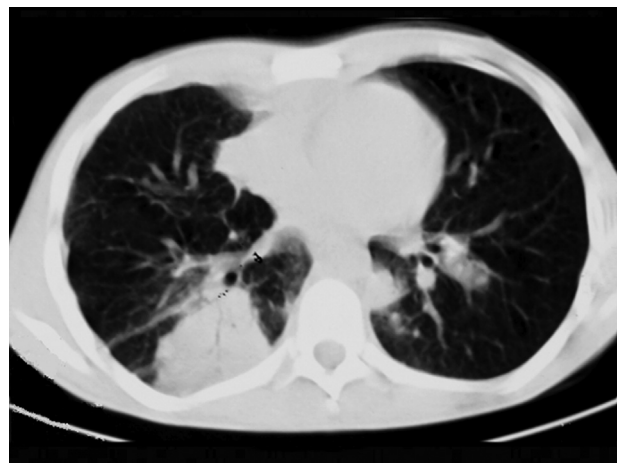

Figure 1 Consolidation with air bronchogram in right lower lobe and small patches of consolidation in lower left lobe.

Download English Version:

<https://daneshyari.com/en/article/3339853>

Download Persian Version:

<https://daneshyari.com/article/3339853>

[Daneshyari.com](https://daneshyari.com)