Egyptian Journal of Chest Diseases and Tuberculosis (2015) 64, 145–148

HOSTED BY

The Egyptian Society of Chest Diseases and Tuberculosis

Egyptian Journal of Chest Diseases and Tuberculosis

www.elsevier.com/locate/ejcdt
www.sciencedirect.com

CASE REPORT

Migratory pneumonia caused by common variable immunodeficiency disorder

Maged Hassan *

Chest Diseases Department, Alexandria University, Egypt

Received 23 November 2014; accepted 15 December 2014
Available online 30 December 2014

KEYWORDS

Pneumonia;
Bronchiectasis;
Common variable immunodeficiency;
Hypogammaglobulinemia

Abstract Recurrent respiratory infections are important causes for bronchiectasis which can also be caused by a severe or poorly treated single infective event. With the widespread usage of vaccines for whooping cough and measles and the efficacy of anti-tuberculosis chemotherapy, the latter cause has receded as predisposing factor to developing bronchiectasis especially in the developed world. Primary antibody deficiency syndromes (PADS) are uncommon causes for recurrent respiratory infections and bronchiectasis. The importance of a timely diagnosis of such conditions is that treatments are available and can prevent the development of bronchiectasis. I here report the case of a young gentleman who suffered from recurrent pneumonias for seven years before identifying common variable immunodeficiency disorder as the underlying disease.

Case report

A 26 year-old male presented with a 3 day history of fever, productive cough of purulent sputum and right-sided stitching chest pain. By examination, the patient looked pale, dehydrated and underweight. Macular rash, which the patient did not notice before, was noted in both lower limbs. Blood pressure was 110/60 mmHg, respiratory rate was 24 bpm and heart rate was 118 bpm and temperature was 39.5 °C. Chest examination revealed signs of consolidation overlying the middle lobe. The patient gave a long history of recurrent sinus infections and diarrhea as well as repeated hospital admissions for respiratory infections. Laboratory investigations were within normal limits except for mild leucocytosis with neutrophilia and a high CRP level. Sputum culture was sterile. The oldest radiology the patient possessed was a chest CT dating from 2007 (Fig. 1A) showing middle lobe consolidation and mild bronchiectatic changes in the left lower lobe. A new chest X-ray (Fig. 1B) showed a middle lobe consolidation. Given the previous history of a similar consolidation, a fiberoptic bronchoscopy was performed to evaluate the structure of the right bronchial tree. No abnormalities could be detected. The patient improved on empirical antibiotics with normalization of the CRP and white cell count. Drug reaction was suggested as the cause for skin lesions. Six months later, the patient presented with similar symptoms. Chest X-ray revealed right lower lobe consolidation with effusion (Fig. 1C). Sputum and pleural fluid cultures were sterile. Bronchoscopy was repeated to perform a bronchoalveolar lavage (BAL) for cellular and microbiolog-

* Address: Chest Diseases Department, Faculty of Medicine, Khartoum Square, Azarita, 21521 Alexandria, Egypt. Tel.: +20 123327822.
E-mail address: magedhmf@gmail.com.

Peer review under responsibility of The Egyptian Society of Chest Diseases and Tuberculosis.

http://dx.doi.org/10.1016/j.ejcdt.2014.12.006

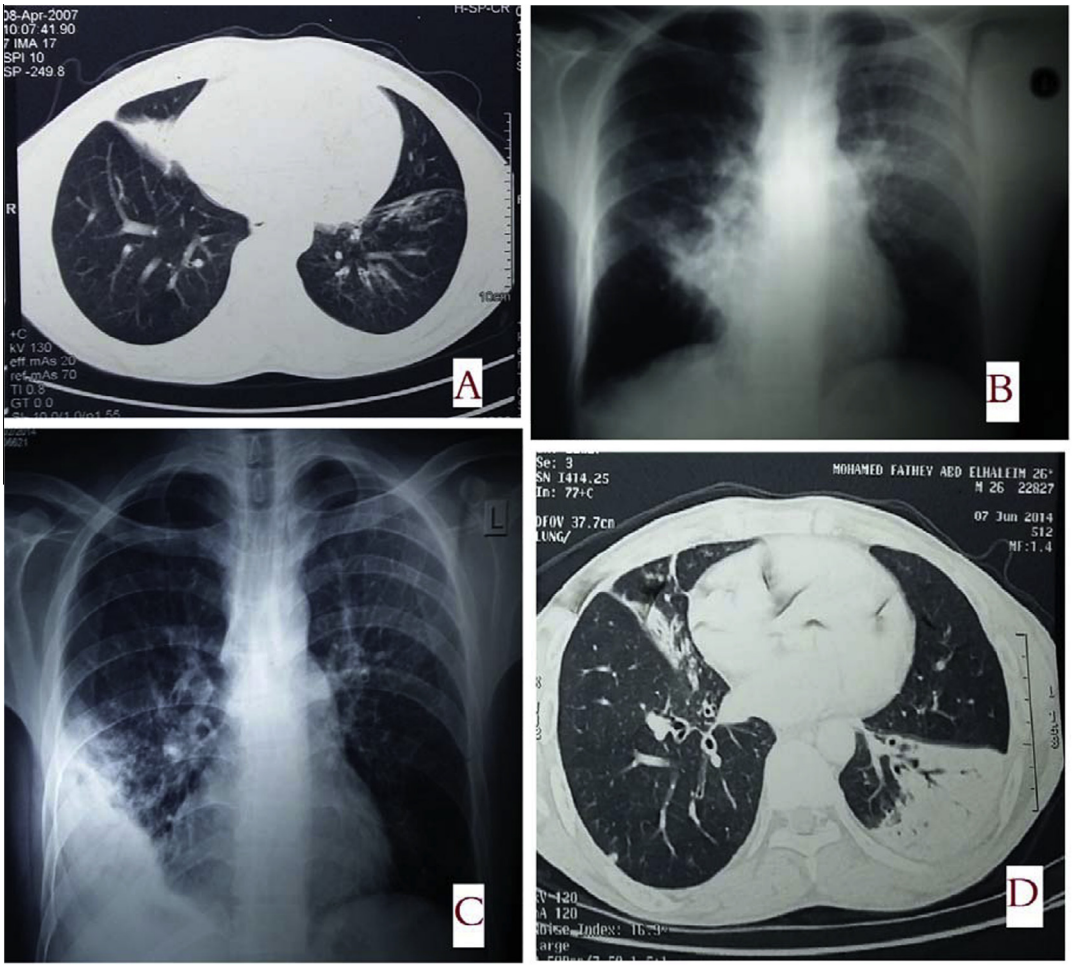

Figure 1 (A) Chest Ct shows middle lobe consolidation, and minimal bronchiectasis at left lower lobe. (B) Chest X-ray: middle lobe consolidation. (C) Right lower lobe consolidation with effusion. (D) Left lower lobe consolidation, with middle lobe bronchiectasis.

ical analysis. Cultures for bacteria, mycobacteria and fungi were all negative. Cellular analysis revealed predominance of neutrophils. After improvement, patient was discharged with the advice to receive influenza and pneumococcal vaccine. The patient came back 3 months later with pneumonia in the left lower lobe. In addition to the left lower lobar consolidation, the chest CT (Fig. 1D) showed cylindrical bronchiectasis in the right middle and lower lobes. Immune deficiency was suspected, and given the normal white cell count, a humoral component was sought. Serum protein electrophoresis (Fig. 2) confirmed the presence of hypogammaglobulinemia. Serology for HIV, HCV, HBV infections, rheumatoid arthritis and systemic lupus were all done to exclude a secondary cause for hypogammaglobulinemia. Results were all negative. An abdominal ultrasound revealed splenomegaly. Very low levels of IgM (<0.05 g/L) and IgG (<0.3 g/L) were recorded. Given these findings of repeated infections, low levels of antibodies and poor response to vaccination, the diagnosis of common variable immunodeficiency disorder (CVID) was made. The skin lesions were diagnosed as cutaneous granulomas which, together with splenomegaly, are recognized complications of CVID. Intravenous immunoglobulins (IVIGs) were prescribed to prevent recurrence of infection. It is hoped that following a proper treatment regimen will halt the progression of the structural lung damage.

Discussion

Antibodies (immunoglobulins) are synthesized by plasma cells, which are themselves the result of the development and differentiation of B lymphocytes. Any cause that inhibits the development of the B cell lineage or its function as a mature cell may result in decreased levels of serum immunoglobulins (hypogammaglobulinemia) [1].

Primary antibody deficiency syndromes (PADS) comprise a wide variety of disorders characterized by defective antibody production in response to microbes, resulting in recurrent infections in the sinopulmonary tract and the gastrointestinal tract. Recurrent pulmonary infections lead eventually to bronchiectasis. In addition, patients with common variable deficiency (CVID), one of the frequent forms of PADS, may develop inflammatory lung disease, often associated with multi-system granulomatous disease [2]. PADS fall into either of two groups: a group of disorders with well-identified genetic alterations (e.g. X-linked agammaglobulinemia and autosomal recessive agammaglobulinemia) and