



Case Report

Successfully treated isolated renal artery pseudoaneurysm in a patient with Behçet's disease



Sihyung Park, Ga Hee Lee, Jin Han Park, Bong Soo Park, Kyubok Jin, Yang Wook Kim*

Department of Internal Medicine, Inje University Haeundae Paik Hospital, Busan, Korea

A B S T R A C T

Article history:

Received 10 July 2015
 Received in revised form
 24 August 2015
 Accepted 4 September 2015
 Available online 28 September 2015

Keywords:

Behçet's disease
 Coil embolization
 Renal artery pseudoaneurysm

Renal artery aneurysms and pseudoaneurysms are an uncommon clinical problem with a low incidence rate. They are abnormal dilatations of the vessel lumen with some different natures. However, the rupture of an aneurysm and pseudoaneurysm is the most dreaded complication because it causes death of the patient. There are many causes of renal artery aneurysm and pseudoaneurysm, including Behçet's disease; however, renal involvement in Behçet's disease is less frequent. We report a case of renal artery pseudoaneurysm induced by Behçet's disease and treated successfully with coil embolization. A 56-year-old woman with Behçet's disease presented with an incidental left renal artery pseudoaneurysm measuring 18 mm. We successfully performed endovascular treatment with coil embolization instead of surgical treatment.

Copyright © 2015. The Korean Society of Nephrology. Published by Elsevier. This is an open access article under the CC BY-NC-ND license (<http://creativecommons.org/licenses/by-nc-nd/4.0/>).

Introduction

Renal artery aneurysm and pseudoaneurysm are rare disease entities with a prevalence of 0.01–0.09% in the general population for aneurysm [1] and 1% after partial nephrectomy for pseudoaneurysm [2]. They cause pain, renal infarction, hematuria, hematoma, and death. Sometimes, they are found incidentally during diagnostic procedures such as abdominopelvic computed tomography (CT) and magnetic resonance imaging performed for diagnosing other diseases. Although aneurysms and pseudoaneurysms are asymptomatic, treating them is important, as rupture can be fatal. They arise from arterial injuries or defects which are caused by noninflammatory, inflammatory, traumatic, and genetic origins. Behçet's disease is a chronic, relapsing, multisystemic inflammatory condition. Vascular involvement, affecting vessels of any size, has been reported in

7.7–38% of patients with Behçet's disease [3]. Although venous manifestation is more common, arterial manifestation can be fatal. The most severe complications are aneurysm formation and rupture. Abdominal aorta and pulmonary artery aneurysms are common; however, renal artery aneurysms are rare. Here, we report the case of a woman with incidental renal artery pseudoaneurysm in Behçet's disease who was treated successfully with endovascular treatment.

Case report

A 56-year-old woman visited the gastroenterology department with abdominal pain and bloody stool. She was previously diagnosed with Behçet's disease with recurrent terminal ileitis and oral and genital ulcer 13 years ago. She had been taking colchicine 1.2 mg and sulfasalazine 2,000 mg for a day for 3 months and antihypertensive medicine for 10 years, and her blood pressure was well controlled. Terminal ileal ulcer was detected on colonoscopy; however, there was no evidence of active bleeding (Fig. 1). At that time, her abdominal CT revealed

* Corresponding author. Department of Internal Medicine, Inje University Haeundae Paik Hospital, Busan 612-030, Korea.

E-mail address: kyw8625@chol.com (YW Kim).

<http://dx.doi.org/10.1016/j.krccp.2015.09.001>

2211-9132/Copyright © 2015. The Korean Society of Nephrology. Published by Elsevier. This is an open access article under the CC BY-NC-ND license (<http://creativecommons.org/licenses/by-nc-nd/4.0/>).

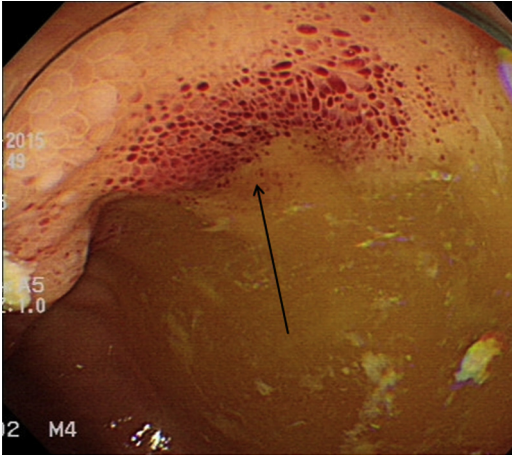

Figure 1. Colonoscopic view of terminal ileum. Terminal ileal ulcer with evidence of recent bleeding is shown by colonoscopy (arrow).

terminal ileitis and an 18 mm-sized left renal artery saccular pseudoaneurysm with calcification (Fig. 2); she was then referred to the nephrology department. On admission, her vital signs were as follows: blood pressure, 110/60 mmHg; heart rate, 81 bpm; respiratory rate, 20 bpm; and body temperature, 36.5°C; and physical examination did not reveal any abnormalities. Her complete blood count revealed the following: hemoglobin level, 11.6 g/dL; white blood cell count, 6,440/mm³; and platelet count, 212,000/mm³. A basic metabolic panel revealed no abnormalities; her blood urea nitrogen level was 14.1 mg/dL and creatinine level was 0.72 mg/dL. C-reactive protein level was 0.11 mg/dL. Urinalysis was negative for protein, pH 5.5, 1.011 for specific gravity with no red blood cell and white blood cell on microscopic examination. A left renal artery saccular pseudoaneurysm was detected on CT angiography (Fig. 3) for which endovascular treatment was administered. There was no aneurysm or microaneurysm on contralateral renal artery. A left renal artery aneurysm measuring 15 × 18 mm was observed near the proximal part of the inferior branch on the angiogram. We inserted a wall stent (PalmaZ Blue; Cordis, Miami lakes, FL, USA) measuring 5 × 19 mm and performed embolization with 6 coils (Tornado Embolization Microcoil; Cook, Bloomington, IL, USA) at the proximal inferior branch of the left renal artery (Fig. 4). There were no complications of endovascular treatment until 6 months after operation.

Discussion

Behçet's disease is a chronic inflammatory disease that is clinically diagnosed by the presence of recurrent oral and/or genital ulcer along and other mucocutaneous, ocular, vascular, and gastrointestinal lesions. Behçet's disease is the only type of systemic vasculitis that involves both arteries and veins of any size and is caused by repeated remissions and exacerbations. Although its prognosis is relatively good, it may become worse when the neurovascular and major vessels are involved. One of the types of vascular involvement is aneurysm or pseudoaneurysm. Aneurysm is a dilatation of the vessel lumen involving all 3 layers and pseudoaneurysm is a perfused hematoma contained by the adventitia and perivascular tissues that is in communication with the lumen of an adjacent artery or vein [4]. Common causes of renal artery aneurysms are fibromuscular dysplasia, atherosclerosis, and intrinsic collagen deficiencies such as Ehlers–Danlos syndrome and Marfan syndrome. On the other hand, pseudoaneurysms can be caused by inflammatory and traumatic episodes, which result in disruption of the arterial wall continuity. Aneurysms and pseudoaneurysms have poor prognoses and often cause acute catastrophic hemorrhage. It is speculated that pseudoaneurysms develop in Behçet's disease because of endarteritis obliterans of the vasa vasorum and intense inflammation of media adventitia, leading to distension of the vessel due to the destruction of the media and weakening of the arterial wall [5]. The abdominal aorta is the most commonly affected site, followed by the pulmonary artery. Manifestation in other sites such as the celiac, subclavian, coronary, tibioperoneal, iliac, and ulnar arteries is rare [6–8]. Isolated renal artery aneurysm or pseudoaneurysm is very rare, especially in Korea. A search through KoreaMed and KMBase databases revealed only reported case of renal artery aneurysm. That case is different from the present case because in that case, the patient had Behçet's disease and had developed renal arterial stump aneurysm because of anastomotic dehiscence after abdominal aortic aneurysm surgery [9]. In other countries, cases of renal artery aneurysm with renal infarction caused by microaneurysm in the segmental artery [10], perirenal hematoma with arcuate artery microaneurysm [11], and left ventricular aneurysm with ruptured renal artery pseudoaneurysm have been reported [12]. However, the case presented in this report is also rare because it involved isolated extraparenchymal renal artery pseudoaneurysm without any complication in a

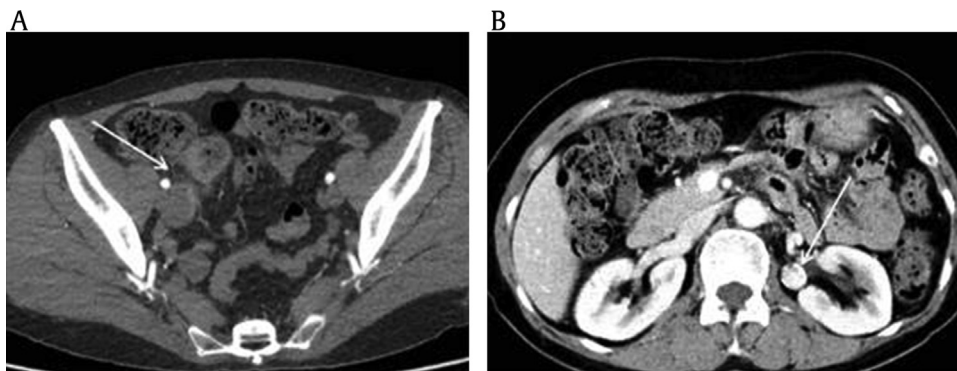

Figure 2. Abdominopelvic computed tomography. (A) Posterior wall enhancement with minimal, irregular wall thickening and focal, mild distension is shown at terminal ileum on abdominal computed tomography (arrow). (B) Renal artery aneurysm with wall calcification is shown at left renal hilum (arrow).

Download English Version:

<https://daneshyari.com/en/article/3891645>

Download Persian Version:

<https://daneshyari.com/article/3891645>

[Daneshyari.com](https://daneshyari.com)