

Accepted Manuscript

Title: Canine tick-borne pathogens in Cyprus and a unique canine case of multiple co-infections

Author: Charalampos Attipa Chelsea A.E. Hicks Emily N. Barker Vasiliki Christodoulou Kyriaki Neofytou Mathios E. Mylonakis Victoria I. Siarkou Elpida I. Vingopoulou Francesca Soutter Dimosthenis Chochlakis Anna Psaroulaki Kostas Papasouliotis Séverine Tasker



PII: S1877-959X(16)30273-4
DOI: <http://dx.doi.org/doi:10.1016/j.ttbdis.2016.12.006>
Reference: TTBDIS 771

To appear in:

Received date: 3-10-2016
Revised date: 28-11-2016
Accepted date: 14-12-2016

Please cite this article as: {<http://dx.doi.org/>

This is a PDF file of an unedited manuscript that has been accepted for publication. As a service to our customers we are providing this early version of the manuscript. The manuscript will undergo copyediting, typesetting, and review of the resulting proof before it is published in its final form. Please note that during the production process errors may be discovered which could affect the content, and all legal disclaimers that apply to the journal pertain.



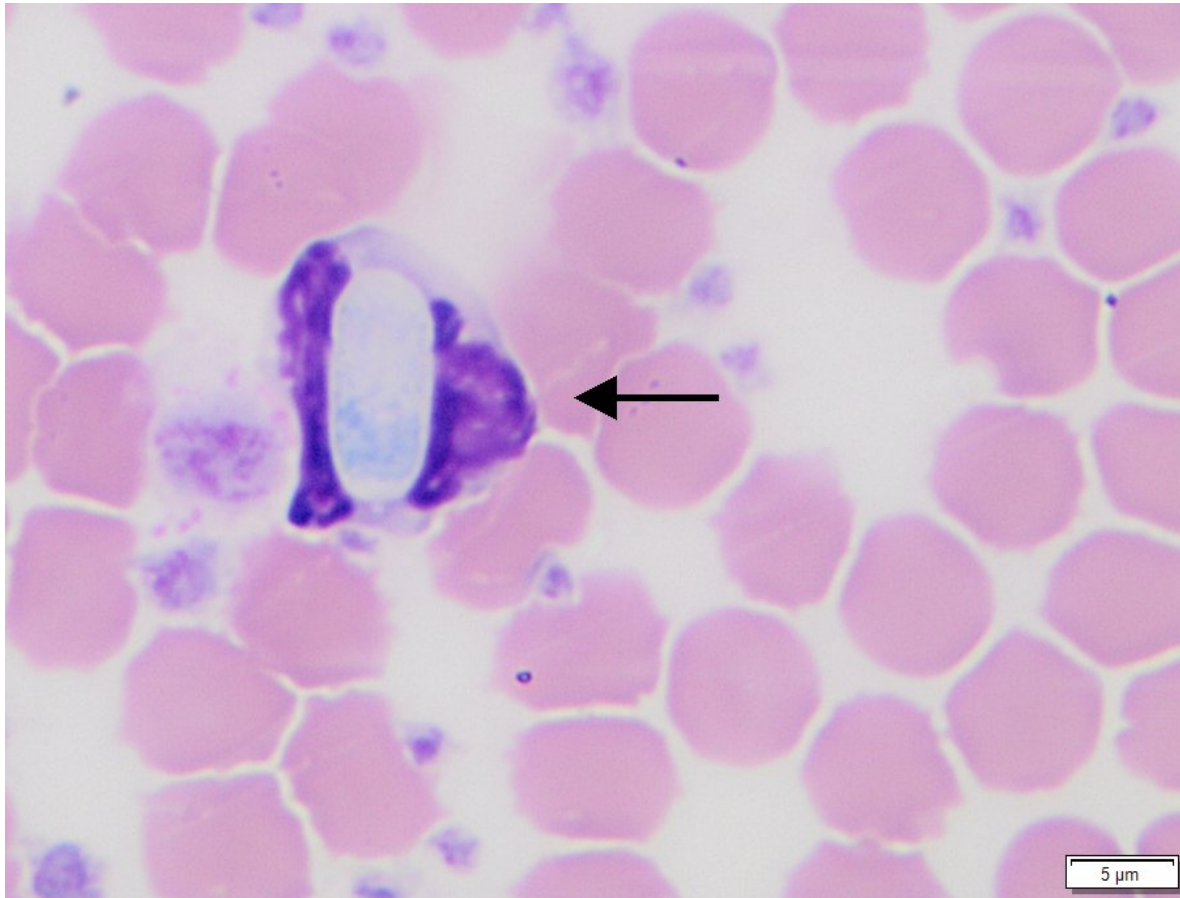

Blood smear from a Cypriot dog with a *Hepatozoon* spp. gamont (arrow) within a neutrophil. Giemsa, $\times 100$ objective.



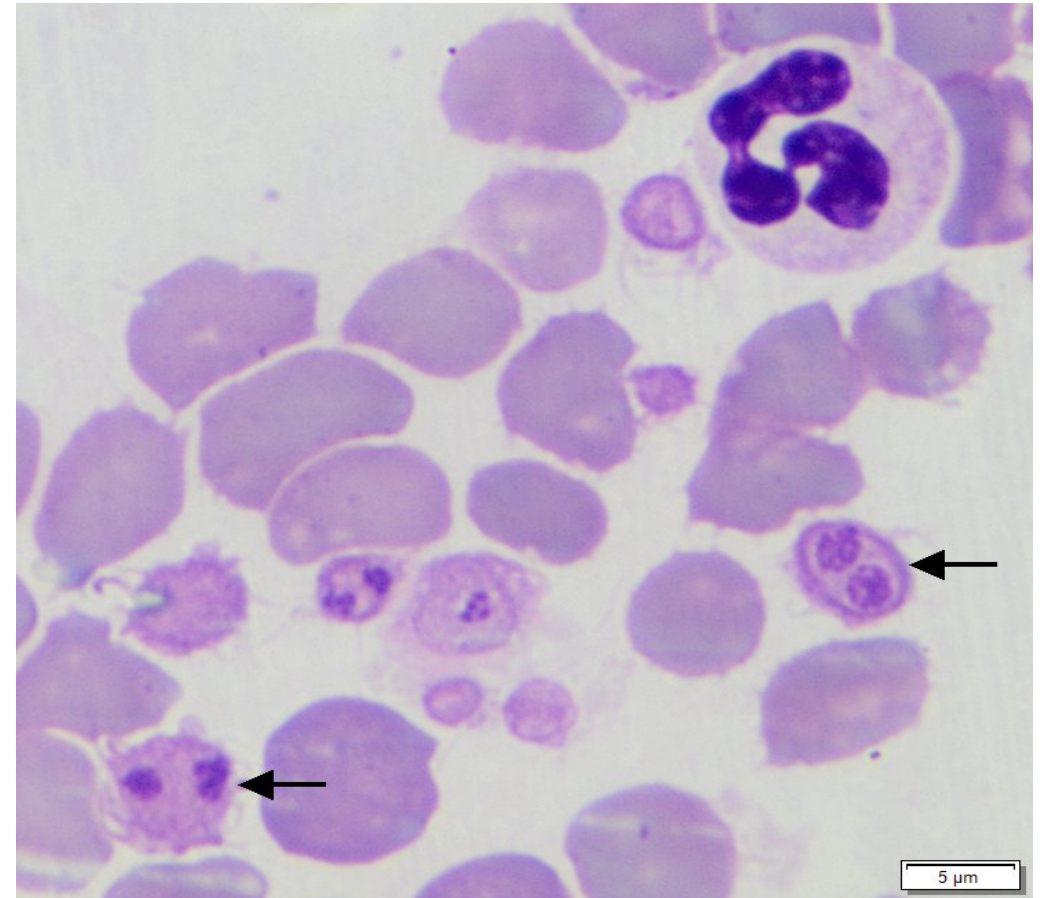

Blood smear from a Cypriot dog showing platelets containing *Anaplasma platys* morulae (arrows). Giemsa, $\times 100$ objective.

Download English Version:

<https://daneshyari.com/en/article/5546349>

Download Persian Version:

<https://daneshyari.com/article/5546349>

[Daneshyari.com](https://daneshyari.com)