## Author's Accepted Manuscript

cardiopulmonary complication of resuscitation after mitral valve replacement

Paul S. Pagel, Pawan Sethi, Julie K. Freed, Brent T. Boettcher, G. Hossein Almassi

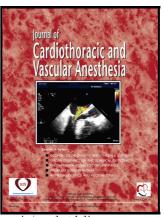

PII: S1053-0770(16)30279-8

http://dx.doi.org/10.1053/j.jvca.2016.07.015 DOI:

Reference: YJCAN3761

To appear in: Journal of Cardiothoracic and Vascular Anesthesia

Received date: 9 July 2016

Cite this article as: Paul S. Pagel, Pawan Sethi, Julie K. Freed, Brent T. Boettcher and G. Hossein Almassi, A rare complication of cardiopulmonary resuscitation after mitral valve replacement, Journal of Cardiothoracic and Vascular Anesthesia, http://dx.doi.org/10.1053/j.jvca.2016.07.015

This is a PDF file of an unedited manuscript that has been accepted for publication. As a service to our customers we are providing this early version of the manuscript. The manuscript will undergo copyediting, typesetting, and review of the resulting galley proof before it is published in its final citable form. Please note that during the production process errors may be discovered which could affect the content, and all legal disclaimers that apply to the journal pertain.

## CCEPTED MANUSC

A rare complication of cardiopulmonary resuscitation after mitral valve replacement

Paul S. Pagel MD PhD, Pawan Sethi MD, Julie K. Freed MD PhD, Brent T. Boettcher DO,

G. Hossein Almassi MD

From the Anesthesia (PSP, PW, JKF, BTB) and Cardiothoracic Surgery (GHA) Services, the

Clement J. Zablocki Veterans Affairs Medical Center, Milwaukee, Wisconsin. This work was

supported entirely by department funds. The authors have no conflicts of interest pursuant to this

report.

Running Title: MV prosthesis dehiscence during CPR

**Key Words:** Mitral valve; mitral regurgitation; cardiopulmonary resuscitation; bioprosthesis;

valve dehiscence; closed chest compressions; pulseless electrical activity; transesophageal

echocardiography

Submit all correspondence to: Paul S. Pagel MD PhD, Clement J. Zablocki Veterans Affairs

Medical Center, Anesthesia Service, 5000 W. National Avenue, Milwaukee, Wisconsin 53295.

Phone: (414) 384-2000, extension 42417; Facsimile: (414) 384-2939; Electronic mail:

pspagel@mcw.edu

A rare complication of cardiopulmonary resuscitation after mitral valve replacement

A 53-year-old, 71 kg, 173 cm man with poorly controlled type I diabetes mellitus

(complicated by retinopathy, chronic kidney disease, and autonomic nervous system

## Download English Version:

## https://daneshyari.com/en/article/5582472

Download Persian Version:

https://daneshyari.com/article/5582472

<u>Daneshyari.com</u>