Author's Accepted Manuscript

Susac Syndrome: a differential diagnosis of white matter lesions

Mariano Marrodan, Jorge Correale, Lucas Alessandro, Mariela Amaya, Maria Eugenia Fracaro, Alejandro Alfredo Köhler, Marcela Fiol

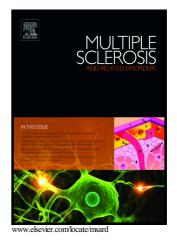

 PII:
 S2211-0348(17)30077-9

 DOI:
 http://dx.doi.org/10.1016/j.msard.2017.04.007

 Reference:
 MSARD567

To appear in: Multiple Sclerosis and Related Disorders

Received date: 8 January 2017 Revised date: 19 April 2017 Accepted date: 20 April 2017

Cite this article as: Mariano Marrodan, Jorge Correale, Lucas Alessandro Mariela Amaya, Maria Eugenia Fracaro, Alejandro Alfredo Köhler and Marcela Fiol, Susac Syndrome: a differential diagnosis of white matter lesions, *Multipl Sclerosis and Related Disorders*, http://dx.doi.org/10.1016/j.msard.2017.04.007

This is a PDF file of an unedited manuscript that has been accepted fo publication. As a service to our customers we are providing this early version o the manuscript. The manuscript will undergo copyediting, typesetting, and review of the resulting galley proof before it is published in its final citable form Please note that during the production process errors may be discovered which could affect the content, and all legal disclaimers that apply to the journal pertain

ACCEPTED MANUSCRIPT

Susac Syndrome: a differential diagnosis of white matter lesions*

Mariano Marrodan, MD ^a , Jorge Correale, MD ^a , Lucas Alessandro, MD ^a , Mariela Amaya,
MD ^b , Maria Eugenia Fracaro, MD ^c , Alejandro Alfredo Köhler, MD ^a , Marcela Fiol ^{d*}
^a Department of Neurology. Institute for Neurological Research Dr. Raúl Carrea. FLENI.
Buenos Aires, Argentina
^b Department of Neurology, Marcial Quiroga Hospital, San Juan, Argentina
°Neurologist. San Juan, Argentina
^d Department of Neurology, Institute for Neurological Research Dr. Raúl Carrea, FLENI. 2325
Montañeses. Buenos Aires (PC C1428AQK), Argentina
mmarrodan@fleni.org.ar
jcorreale@fleni.org.ar
lalessandro@fleni.org.ar
marielita_amaya@hotmail.com
fracaro44@gmail.com
akohler@fleni.org.ar
mfiol@fleni.org.ar

*Corresponding author. Marcela Fiol, MD. Department of Neurology, Institute for Neurological Research Dr. Raúl Carrea, FLENI. 2325 Montañeses. Buenos Aires (PC C1428AQK), Argentina. Tel.: 0054 5777 3200; fax: 0054 5777 3209

Abstract

Introduction

Susac Syndrome is an autoimmune endotheliopathy affecting capillaries and precapillary arterioles of the brain, inner ear and retina. The classic symptom triad includes visual

^{*} This research did not receive any specific grant from funding agencies in the public, commercial, or not-for-profit sectors.

Download English Version:

https://daneshyari.com/en/article/5590750

Download Persian Version:

https://daneshyari.com/article/5590750

Daneshyari.com