

# Accepted Manuscript

Association of Pre-Procedural Cardiac Magnetic Resonance Imaging with Outcomes of Ventricular Tachycardia Ablation in Patients with Idiopathic Dilated Cardiomyopathy

Konstantinos C. Siontis, MD, Hyungjin Myra Kim, ScD, Ghaith Sharaf Dabbagh, MD, Rakesh Latchamsetty, MD, Jadranka Stojanovska, MD, Krit Jongnarangsin, MD, Fred Morady, MD, Frank M. Bogun, MD

PII: S1547-5271(17)30720-8

DOI: [10.1016/j.hrthm.2017.06.003](https://doi.org/10.1016/j.hrthm.2017.06.003)

Reference: HRTM 7190

To appear in: *Heart Rhythm*

Received Date: 26 February 2017

Please cite this article as: Siontis KC, Kim HM, Dabbagh GS, Latchamsetty R, Stojanovska J, Jongnarangsin K, Morady F, Bogun FM, Association of Pre-Procedural Cardiac Magnetic Resonance Imaging with Outcomes of Ventricular Tachycardia Ablation in Patients with Idiopathic Dilated Cardiomyopathy, *Heart Rhythm* (2017), doi: 10.1016/j.hrthm.2017.06.003.

This is a PDF file of an unedited manuscript that has been accepted for publication. As a service to our customers we are providing this early version of the manuscript. The manuscript will undergo copyediting, typesetting, and review of the resulting proof before it is published in its final form. Please note that during the production process errors may be discovered which could affect the content, and all legal disclaimers that apply to the journal pertain.



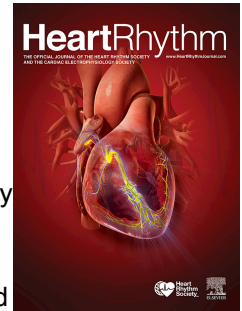

**Association of Pre-Procedural Cardiac Magnetic Resonance Imaging with  
Outcomes of Ventricular Tachycardia Ablation in Patients with Idiopathic Dilated  
Cardiomyopathy**

*Outcomes with Pre-Ablation MRI in DCM VT*

Konstantinos C. Siontis, MD<sup>1</sup>; Hyungjin Myra Kim, ScD<sup>1</sup>; Ghaith Sharaf Dabbagh, MD<sup>1</sup>;  
Rakesh Latchamsetty, MD<sup>1</sup>; Jadranka Stojanovska, MD<sup>2</sup>; Krit Jongnarangsin, MD<sup>1</sup>;  
Fred Morady, MD<sup>1</sup>; Frank M. Bogun, MD<sup>1</sup>

<sup>1</sup> Division of Cardiovascular Medicine and <sup>2</sup>Department of Radiology, University of  
Michigan, Ann Arbor, MI

Funding: none

Conflicts of interest: none

Word count:

Correspondence to: Dr. Bogun, Division of Cardiovascular Medicine, Cardiovascular  
Center, University of Michigan, 1500 East Medical Center Drive SPC 5853, Ann Arbor,  
Michigan 48109-5853. E-mail: fbogun@med.umich.edu

Download English Version:

<https://daneshyari.com/en/article/5603053>

Download Persian Version:

<https://daneshyari.com/article/5603053>

[Daneshyari.com](https://daneshyari.com)