

# Accepted Manuscript



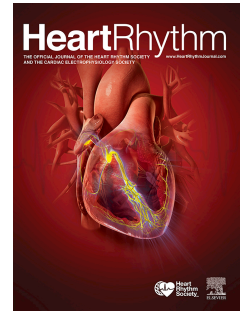

Clinical and Electrocardiographic Features of Complete Heart Block Following Blunt Cardiac Injury: A Systematic Review of the Literature

Hussam Ali, MD, FESC, FEHRA, Francesco Furlanello, MD, FESC, Pierpaolo Lupo, MD, Sara Foresti, MD, Guido De Ambroggi, MD, Gianluca Epicoco, MD, Lorenzo Semprini, MD, Angelica Fundalioitis, MD, Riccardo Cappato, MD, FESC, FHRS

PII: S1547-5271(17)30717-8

DOI: [10.1016/j.hrthm.2017.05.040](https://doi.org/10.1016/j.hrthm.2017.05.040)

Reference: HRTM 7187

To appear in: *Heart Rhythm*

Received Date: 22 March 2017

Please cite this article as: Ali H, Furlanello F, Lupo P, Foresti S, De Ambroggi G, Epicoco G, Semprini L, Fundalioitis A, Cappato R, Clinical and Electrocardiographic Features of Complete Heart Block Following Blunt Cardiac Injury: A Systematic Review of the Literature, *Heart Rhythm* (2017), doi: [10.1016/j.hrthm.2017.05.040](https://doi.org/10.1016/j.hrthm.2017.05.040).

This is a PDF file of an unedited manuscript that has been accepted for publication. As a service to our customers we are providing this early version of the manuscript. The manuscript will undergo copyediting, typesetting, and review of the resulting proof before it is published in its final form. Please note that during the production process errors may be discovered which could affect the content, and all legal disclaimers that apply to the journal pertain.

**Clinical and Electrocardiographic Features of Complete Heart Block Following Blunt Cardiac Injury:****A Systematic Review of the Literature**

Hussam Ali<sup>1</sup>, MD, FESC, FEHRA; Francesco Furlanello<sup>1</sup>, MD, FESC; Pierpaolo Lupo<sup>1</sup>, MD; Sara Foresti<sup>1</sup>, MD;  
Guido De Ambroggi<sup>1</sup>, MD; Gianluca Epicoco<sup>1</sup>, MD; Lorenzo Semprini<sup>1</sup>, MD; Angelica Fundaliotis<sup>1</sup>, MD;  
Riccardo Cappato<sup>2</sup>, MD, FESC, FHRS

1. Arrhythmia & Electrophysiology Unit II, Humanitas Gavazzeni Clinics, Bergamo, Italy
2. Arrhythmia & Electrophysiology Research Center, Humanitas Clinical & Research Center, Rozzano (Milan), Italy

**Short Title:** Complete Heart Block Following Blunt Cardiac Injury

**Manuscript category:** Contemporary Review

**Disclosures/Conflict of Interests:** None

- Word count: 5853
- Figures' number: 1
- Tables' number: 3
- Supplementary materials: Table S1, Figure S1, Figure S2

**Address for Correspondence:**

Hussam Ali, MD, FESC, FEHRA:

Arrhythmia & Electrophysiology Unit II, Humanitas Gavazzeni Clinics,

Via M. Gavazzeni 21 – 24125 Bergamo (BG), Italy

Phone: +39 0354204908 ; Fax: +39 0282246453 ; E-mail: hussamali.ep@gmail.com

Download English Version:

<https://daneshyari.com/en/article/5603067>

Download Persian Version:

<https://daneshyari.com/article/5603067>

[Daneshyari.com](https://daneshyari.com)