Accepted Manuscript

Acute Hyperlipidemic Pancreatitis Accompanied by Chylous Ascites with Normal Amylase and Lipase in Pregnancy

Li Yang, M.D., Zhi Guo Zhao, M.M., Kai Ming Zhou, M.M., Yu Ling Zhang, M.B.



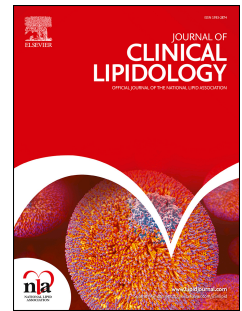

PII: S1933-2874(17)30345-8

DOI: [10.1016/j.jacl.2017.06.002](https://doi.org/10.1016/j.jacl.2017.06.002)

Reference: JACL 1131

To appear in: *Journal of Clinical Lipidology*

Received Date: 1 February 2017

Revised Date: 25 May 2017

Accepted Date: 2 June 2017

Please cite this article as: Yang L, Zhao ZG, Zhou KM, Zhang YL, Acute Hyperlipidemic Pancreatitis Accompanied by Chylous Ascites with Normal Amylase and Lipase in Pregnancy, *Journal of Clinical Lipidology* (2017), doi: 10.1016/j.jacl.2017.06.002.

This is a PDF file of an unedited manuscript that has been accepted for publication. As a service to our customers we are providing this early version of the manuscript. The manuscript will undergo copyediting, typesetting, and review of the resulting proof before it is published in its final form. Please note that during the production process errors may be discovered which could affect the content, and all legal disclaimers that apply to the journal pertain.

Elsevier Editorial System(tm) for Journal of
Clinical Lipidology
Manuscript Draft

Manuscript Number: JCLINLIPID-D-17-00054R1

Title: Acute Hyperlipidemic Pancreatitis Accompanied by Chylous Ascites
with Normal Amylase and Lipase in Pregnancy

Article Type: Case Study

Keywords: Hyperlipidemia, Chylomicronemia, Acute pancreatitis, Chylous
ascites, Normal serum amylase and lipase levels, Pregnancy

Corresponding Author: Dr. Li Yang, M.D.

Corresponding Author's Institution: the Second Hospital affiliated to
ZhengZhou university

First Author: Li Yang, M.D.

Order of Authors: Li Yang, M.D.; Guo Z Zhao, M.M.; Kai M Zhou, M.M.; Ling
Y Zhang, M.B.H

Abstract: Abstract

Normal serum amylase is uncommon even in acute hypertriglyceridemic
pancreatitis (HTGAP). However, normal serum lipase and amylase activity
in HTGAP with chylous ascites is exceptionally rare. We report a pregnant
woman with HTGAP and chylous ascites that was misdiagnosed. She showed
acute abdominal pain and significant systemic inflammatory response, but
her serum amylase and lipase levels failed to increase, even though
ultrasonic imaging finding of the pancreas was normal. Early clinical
recognition of chylomicronemia helps clinicians diagnose HTGAP rapidly
during pregnancy.

Download English Version:

<https://daneshyari.com/en/article/5615250>

Download Persian Version:

<https://daneshyari.com/article/5615250>

[Daneshyari.com](https://daneshyari.com)