

Accepted Manuscript

Bilateral antegrade cerebral perfusion during aortic dissection surgery: If no harm, then why not?

Hiroo Takayama, MD, PhD, Michael A. Borger, MD, PhD

PII: S0022-5223(17)30849-8

DOI: [10.1016/j.jtcvs.2017.04.030](https://doi.org/10.1016/j.jtcvs.2017.04.030)

Reference: YMTC 11496

To appear in: *The Journal of Thoracic and Cardiovascular Surgery*

Received Date: 8 April 2017

Accepted Date: 12 April 2017

Please cite this article as: Takayama H, Borger MA, Bilateral antegrade cerebral perfusion during aortic dissection surgery: If no harm, then why not?, *The Journal of Thoracic and Cardiovascular Surgery* (2017), doi: 10.1016/j.jtcvs.2017.04.030.

This is a PDF file of an unedited manuscript that has been accepted for publication. As a service to our customers we are providing this early version of the manuscript. The manuscript will undergo copyediting, typesetting, and review of the resulting proof before it is published in its final form. Please note that during the production process errors may be discovered which could affect the content, and all legal disclaimers that apply to the journal pertain.



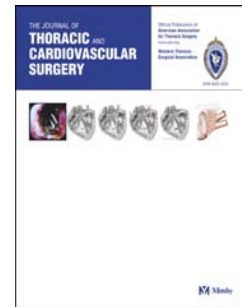

Bilateral antegrade cerebral perfusion during aortic dissection surgery: If no harm, then why not?

Hiroo Takayama, MD, PhD, Michael A. Borger, MD, PhD

¹Department of Surgery, Columbia University Medical Center, New York, NY, USA

²Department of Cardiac Surgery, Leipzig Heart Center, Leipzig, Germany

Disclosure: Nothing to disclose.

Address for correspondence:

Michael Borger, MD, PhD

Director of Cardiac Surgery

Leipzig Heart Center

Struempellstrasse 39

04289 Leipzig, Germany

Phone: +49-341-865-0

Fax: +49-341-865-1452

Email: michael.borger@helios-kliniken.de

Word Count: 595

Download English Version:

<https://daneshyari.com/en/article/5616315>

Download Persian Version:

<https://daneshyari.com/article/5616315>

[Daneshyari.com](https://daneshyari.com)