

Accepted Manuscript

False aneurysms after heart valve surgery

Tirone E. David, M.D

PII: S0022-5223(16)31137-0

DOI: [10.1016/j.jtcvs.2016.09.019](https://doi.org/10.1016/j.jtcvs.2016.09.019)

Reference: YMTC 10887

To appear in: *The Journal of Thoracic and Cardiovascular Surgery*

Received Date: 13 September 2016

Accepted Date: 14 September 2016

Please cite this article as: David TE, False aneurysms after heart valve surgery, *The Journal of Thoracic and Cardiovascular Surgery* (2016), doi: 10.1016/j.jtcvs.2016.09.019.

This is a PDF file of an unedited manuscript that has been accepted for publication. As a service to our customers we are providing this early version of the manuscript. The manuscript will undergo copyediting, typesetting, and review of the resulting proof before it is published in its final form. Please note that during the production process errors may be discovered which could affect the content, and all legal disclaimers that apply to the journal pertain.



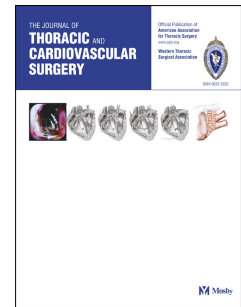

Invited commentary

False aneurysms after heart valve surgery

Tirone E. David, M.D

From the Division of Cardiac Surgery of the Peter Munk Cardiac Centre at Toronto General Hospital and the University of Toronto, Toronto, Ontario, Canada

Conflict of Interest: The author has no conflict of interest to disclose

Funding: None

Address correspondence to:

Tirone E. David, MD

200 Elizabeth St. 4N453

Toronto, Ontario M5G 2C4

Canada

Telephone: 416-340-5062

Fax: 416-340-4020

Email: tirone.david@uhn.ca

Central message:

False aneurysms after heart valve surgery are often associated with infective endocarditis and surgical therapy is usually the only option.

Download English Version:

<https://daneshyari.com/en/article/5616425>

Download Persian Version:

<https://daneshyari.com/article/5616425>

[Daneshyari.com](https://daneshyari.com)