Accepted Manuscript

A curious course of the intramural anomalous left coronary artery from the pulmonary artery

Phillip S. Naimo, MD, Edward Buratto, MBBS, Igor E. Konstantinov, MD, PhD



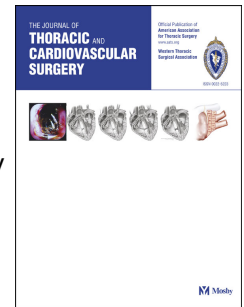

PII: S0022-5223(16)31440-4

DOI: [10.1016/j.jtcvs.2016.10.048](https://doi.org/10.1016/j.jtcvs.2016.10.048)

Reference: YMTC 10998

To appear in: *The Journal of Thoracic and Cardiovascular Surgery*

Received Date: 26 October 2016

Accepted Date: 27 October 2016

Please cite this article as: Naimo PS, Buratto E, Konstantinov IE, A curious course of the intramural anomalous left coronary artery from the pulmonary artery, *The Journal of Thoracic and Cardiovascular Surgery* (2016), doi: 10.1016/j.jtcvs.2016.10.048.

This is a PDF file of an unedited manuscript that has been accepted for publication. As a service to our customers we are providing this early version of the manuscript. The manuscript will undergo copyediting, typesetting, and review of the resulting proof before it is published in its final form. Please note that during the production process errors may be discovered which could affect the content, and all legal disclaimers that apply to the journal pertain.

A curious course of the intramural anomalous left coronary artery from the pulmonary artery.

Authors:

Phillip S. Naimo, MD^{1,2,3}, Edward Buratto, MBBS^{1,2,3}, and Igor E. Konstantinov, MD, PhD^{1,2,3}

From:

¹Royal Children's Hospital, Melbourne, Australia

²University of Melbourne, Melbourne, Australia

³Murdoch Children's Research Institute, Melbourne, Australia

Key words: ALCAPA, intramural, congenital heart disease, surgery

Word count:**Correspondence:**

Professor Igor E. Konstantinov,

Royal Children's Hospital

Flemington Road, Parkville, VIC 3029, Australia

Tel.: 61 3 9345 5200; Fax.: 61 3 9345 6386

E-mail: igor.konstantinov@rch.org.au

Download English Version:

<https://daneshyari.com/en/article/5616631>

Download Persian Version:

<https://daneshyari.com/article/5616631>

[Daneshyari.com](https://daneshyari.com)