

Accepted Manuscript

Open embolectomy of large vessel occlusion in the endovascular era: Results of a 12-year single-center experience

Tetsuyoshi Horiuchi, Junpei Nitta, Yoshinari Miyaoka, Alhusain Nagm, Keiji Tsutsumi, Kiyoshi Ito, Kazuhiro Hongo.

PII: S1878-8750(17)30281-4

DOI: [10.1016/j.wneu.2017.02.108](https://doi.org/10.1016/j.wneu.2017.02.108)

Reference: WNEU 5339

To appear in: *World Neurosurgery*

Received Date: 6 January 2017

Revised Date: 20 February 2017

Accepted Date: 22 February 2017

Please cite this article as: Horiuchi T, Nitta J, Miyaoka Y, Nagm A, Tsutsumi K, Ito K, Hongo. K, Open embolectomy of large vessel occlusion in the endovascular era: Results of a 12-year single-center experience, *World Neurosurgery* (2017), doi: 10.1016/j.wneu.2017.02.108.

This is a PDF file of an unedited manuscript that has been accepted for publication. As a service to our customers we are providing this early version of the manuscript. The manuscript will undergo copyediting, typesetting, and review of the resulting proof before it is published in its final form. Please note that during the production process errors may be discovered which could affect the content, and all legal disclaimers that apply to the journal pertain.



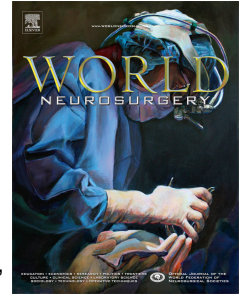

Open embolectomy of large vessel occlusion in the endovascular era:**Results of a 12-year single-center experience**

Tetsuyoshi Horiuchi,^{1,2} Junpei Nitta,² Yoshinari Miyaoka,^{1,2}

Alhusain Nagm,¹ Keiji Tsutsumi,¹ Kiyoshi Ito,¹ and Kazuhiro Hongo.¹

¹Department of Neurosurgery, Shinshu University School of Medicine, Matsumoto;

²Kobayashi Neurosurgical Hospital, Nagano, Japan

Correspondence to:

Tetsuyoshi Horiuchi, M.D.

Department of Neurosurgery,

Shinshu University School of Medicine,

3-1-1 Asahi, Matsumoto 390-8621, Japan

Telephone: 81-263-37-2690

Fax: 81-263-37-0480

E-mail: tetuyosi@shinshu-u.ac.jp

Download English Version:

<https://daneshyari.com/en/article/5634592>

Download Persian Version:

<https://daneshyari.com/article/5634592>

[Daneshyari.com](https://daneshyari.com)