# Accepted Manuscript

Fiber Tracts of the Medial and Inferior Surfaces of the Cerebrum

Serhat Baydin, M.D., Abuzer Gungor, M.D., Necmettin Tanriover, M.D., Oguz Baran, M.D., Erik H. Middlebrooks, M.D., Albert L. Rhoton, Jr., M.D.



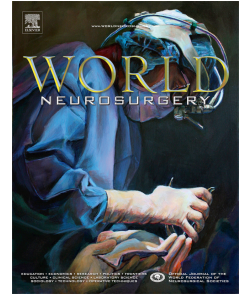

PII: S1878-8750(16)30278-9

DOI: [10.1016/j.wneu.2016.05.016](https://doi.org/10.1016/j.wneu.2016.05.016)

Reference: WNEU 4077

To appear in: *World Neurosurgery*

Received Date: 11 February 2016

Revised Date: 6 May 2016

Accepted Date: 7 May 2016

Please cite this article as: Baydin S, Gungor A, Tanriover N, Baran O, Middlebrooks EH, Rhoton Jr. AL, Fiber Tracts of the Medial and Inferior Surfaces of the Cerebrum, *World Neurosurgery* (2016), doi: 10.1016/j.wneu.2016.05.016.

This is a PDF file of an unedited manuscript that has been accepted for publication. As a service to our customers we are providing this early version of the manuscript. The manuscript will undergo copyediting, typesetting, and review of the resulting proof before it is published in its final form. Please note that during the production process errors may be discovered which could affect the content, and all legal disclaimers that apply to the journal pertain.

**Fiber Tracts of the Medial and Inferior Surfaces of the Cerebrum**

Serhat Baydin, M.D.<sup>1</sup>, Abuzer Gungor, M.D.<sup>1</sup>, Necmettin Tanriover, M.D.<sup>2</sup>, Oguz Baran, M.D.<sup>1</sup>, Erik H. Middlebrooks, M.D.<sup>3</sup>, Albert L. Rhoton, Jr., M.D.<sup>1†</sup>

<sup>1</sup>Department of Neurosurgery, University of Florida, College of Medicine, Gainesville, Florida, USA

<sup>2</sup>Department of Neurosurgery, Cerrahpasa Medical Faculty, Istanbul University, Istanbul, Turkey

<sup>3</sup>Department of Radiology, University of Florida, College of Medicine, Gainesville, Florida, USA

† Died February 21, 2016

Corresponding Author:

Albert L. Rhoton, Jr., M.D.

Department of Neurosurgery

University of Florida

P.O. Box 100265

Gainesville, FL 32610

Phone: 352-273-9000

Fax: 352-392-8413

Email: rhoton@neurosurgery.ufl.edu

**Keywords:** Cerebrum, Fiber dissection, Fiber tracts, Limbic system, MR tractography, Operative approaches, White matter

**Running Title:** Fiber tracts of the medial and inferior cerebrum

**Disclosure:** The authors have no personal financial or institutional interest in any of the materials or devices described in this article. This work was supported by the University of Florida Foundation. No part of this article has been previously published or submitted.

Download English Version:

<https://daneshyari.com/en/article/5634906>

Download Persian Version:

<https://daneshyari.com/article/5634906>

[Daneshyari.com](https://daneshyari.com)