Accepted Manuscript

Title: A retrospective analysis on 1901 women with high grade cervical intraepithelial neoplasia by colposcopic biopsy

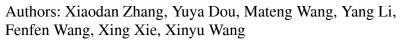

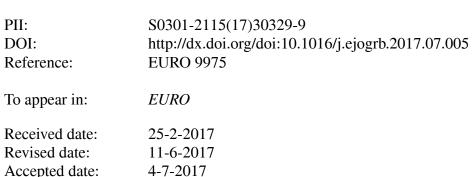

Please cite this article as: Zhang Xiaodan, Dou Yuya, Wang Mateng, Li Yang, Wang Fenfen, Xie Xing, Wang Xinyu.A retrospective analysis on 1901 women with high grade cervical intraepithelial neoplasia by colposcopic biopsy.*European Journal of Obstetrics and Gynecology and Reproductive Biology* http://dx.doi.org/10.1016/j.ejogrb.2017.07.005

This is a PDF file of an unedited manuscript that has been accepted for publication. As a service to our customers we are providing this early version of the manuscript. The manuscript will undergo copyediting, typesetting, and review of the resulting proof before it is published in its final form. Please note that during the production process errors may be discovered which could affect the content, and all legal disclaimers that apply to the journal pertain.



A retrospective analysis on 1901 women with high grade cervical intraepithelial neoplasia by colposcopic biopsy

Xiaodan Zhang, MD^{ab};Yuya Dou, MD^{ac}; Mateng Wang, MD^e; Yang Li, MD & PhD^{ad}; Fenfen Wang, MD&PhD^{ad}; Xing Xie, MD&PhD^{ad}; Xinyu Wang, MD&PhD^{ad*}

The study was conducted in Hangzhou, China.

The study was performed at Department of Gynecologic Oncology,Women's Hospital School Of Medicine Zhejiang University.

a. Department of Gynecologic Oncology, Women's Hospital, School of Medicine, Zhejiang University, Xueshi Rd#2, Hangzhou, Zhejiang 310006, China.

b. Ningbo No 2 hospital, Xibei Rd#41, Ningbo, Zhejiang 315000, China.

c.College of Life Science, Southwest University, Gaotanyanzheng Rd#30, Chongqing , 400038. China.

d.Key Laboratory of Women's Reproductive Health of Zhejiang Province, Xueshi Rd#2, Hangzhou, Zhejiang 310006, China.

e.Ningbo Yinzhou No 2 hospital, Qianhe Rd#1, Ningbo, Zhejiang 315192, China

*.Correspondence: Xinyu Wang,MD&PhD, Address: Xueshi Rd#2, Hangzhou, 310006, China. Tel: 0086-571-87061501,Cell phone:86-13868055130,Fax:0086-671-87061878,Email: wangxy@zju.edu.cn

The diagnostic accuracy of high grade cervical intraepithelial neoplasia by colposcopic biopsy is about 80%. Symptom, cytology result, colposcopy diagnosis, and biopsy number may be predictors for over-diagnosis or under-diagnosis. Download English Version:

https://daneshyari.com/en/article/5691494

Download Persian Version:

https://daneshyari.com/article/5691494

Daneshyari.com