

Accepted Manuscript

Title: Spontaneous uterine rupture due to pyometra, a case report

Authors: Y. Emergui Zrihen, L.P. Obreros Zegarra, J.A. García Hernández



PII: S0301-2115(17)30419-0
DOI: <http://dx.doi.org/10.1016/j.ejogrb.2017.08.042>
Reference: EURO 10048

To appear in: *EURO*

Received date: 17-8-2017

Please cite this article as: Emergui Zrihen Y, Obreros Zegarra LP, García Hernández J.A. Spontaneous uterine rupture due to pyometra, a case report. *European Journal of Obstetrics and Gynecology and Reproductive Biology* <http://dx.doi.org/10.1016/j.ejogrb.2017.08.042>

This is a PDF file of an unedited manuscript that has been accepted for publication. As a service to our customers we are providing this early version of the manuscript. The manuscript will undergo copyediting, typesetting, and review of the resulting proof before it is published in its final form. Please note that during the production process errors may be discovered which could affect the content, and all legal disclaimers that apply to the journal pertain.

Spontaneous uterine rupture due to pyometra, a case report.

Authors: Emergui Zrihen, Y. Obreros Zegarra, L.P. García Hernández, J.A.

The Author affiliations:

Yonit Emergui Zrihen.

DNI 44729760G

Complejo Hospitalario Universitario Insular Materno infantil de Canarias. Phone, +34 928 44 45 00 / +34 679856832· Address. Avenida Marítima del Sur, s/n; 35016 Las Palmas de Gran Canaria.

Graphical abstract

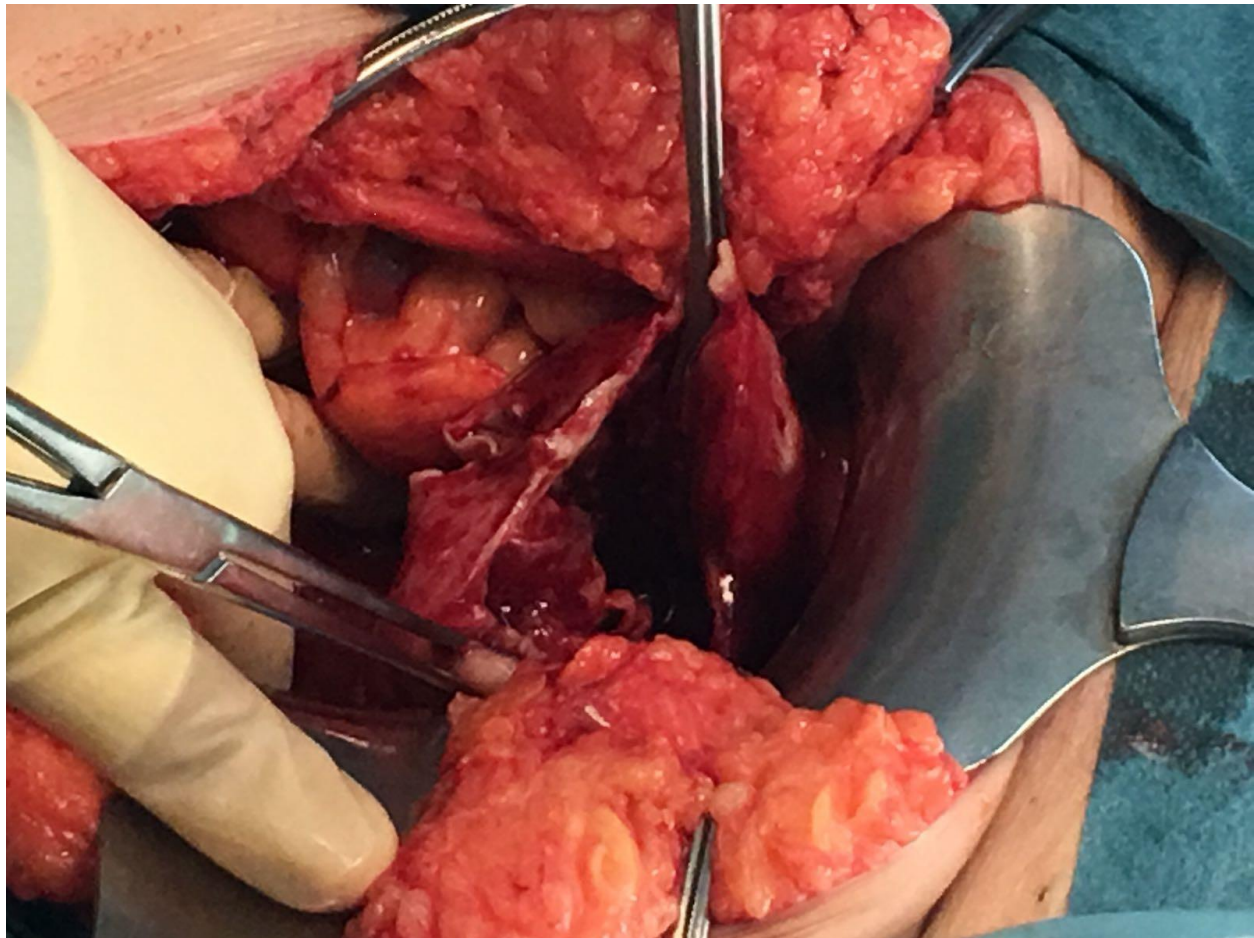

Dear Editor, we found that the pyometra is an uncommon condition defined by the accumulation of purulent material in the uterine cavity.(1) Its incidence is reported between 0,1 to 0,5% of all gynecological patients, with a higher incidence in elderly patients which can reach up to 13,6% (2) It occurs when there

Download English Version:

<https://daneshyari.com/en/article/5691522>

Download Persian Version:

<https://daneshyari.com/article/5691522>

[Daneshyari.com](https://daneshyari.com)