

Accepted Manuscript

Five-year follow-up after laparoscopic large nerve resection for deep infiltrating sciatic nerve endometriosis

Marc Possover, MD, PhD



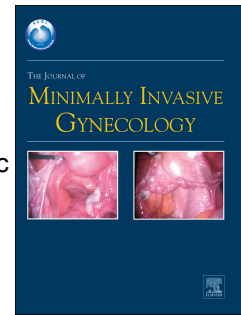

PII: S1553-4650(17)30260-1

DOI: [10.1016/j.jmig.2017.02.027](https://doi.org/10.1016/j.jmig.2017.02.027)

Reference: JMIG 3114

To appear in: *The Journal of Minimally Invasive Gynecology*

Received Date: 8 January 2017

Revised Date: 25 February 2017

Accepted Date: 28 February 2017

Please cite this article as: Possover M, Five-year follow-up after laparoscopic large nerve resection for deep infiltrating sciatic nerve endometriosis, *The Journal of Minimally Invasive Gynecology* (2017), doi: 10.1016/j.jmig.2017.02.027.

This is a PDF file of an unedited manuscript that has been accepted for publication. As a service to our customers we are providing this early version of the manuscript. The manuscript will undergo copyediting, typesetting, and review of the resulting proof before it is published in its final form. Please note that during the production process errors may be discovered which could affect the content, and all legal disclaimers that apply to the journal pertain.

Five-year follow-up after laparoscopic large nerve resection for deep infiltrating sciatic nerve endometriosis

Marc Possover, MD, PhD

Possover International Medical Center, Zuerich, Switzerland

Department of Gynecology, University of Aarhus, Aarhus, Denmark

No financial support was received for this study.

Conflict of interest: None

Corresponding Author:

Univ.-Prof. Prof. Dr. med. Marc Possover, MD, PhD

Possover International Medical Center

CH- 8032 Zürich Switzerland

Tel: +41(0) 443872830 Fax: +41 (0) 443872831

E-mail: m.possover@possover.com

www.possover.com

Precis: Laparoscopic sciatic nerve resection for deep infiltrating nerve endometriosis.

Download English Version:

<https://daneshyari.com/en/article/5692149>

Download Persian Version:

<https://daneshyari.com/article/5692149>

[Daneshyari.com](https://daneshyari.com)