

# Accepted Manuscript

## Pericytic Tumors of the Kidney – A Clinicopathologic Analysis of 17 Cases

Deepika Sirohi MD, Steven C Smith MD, PhD, Jonathan I Epstein MD, Bonnie L Balzer MD, PhD, Jeffry P Simko PhD, MD, Dana Balitzer MD, Jamal Benhamida MD, Oleksandr N Kryvenko MD, Nilesh S Gupta MD, Swetha Paluru MD, Isabela Werneck da Cunha MD, PhD, Daniel N Leal AAS,BS, Sean R Williamson MD, Mariza de Peralta-Venturina MD, Mahul B Amin MD



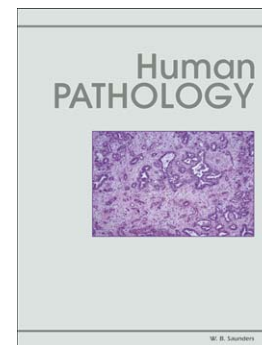

PII: S0046-8177(17)30119-3  
DOI: doi: [10.1016/j.humpath.2017.04.005](https://doi.org/10.1016/j.humpath.2017.04.005)  
Reference: YHUPA 4188

To appear in: *Human Pathology*

Received date: 10 January 2017  
Revised date: 27 March 2017  
Accepted date: 7 April 2017

Please cite this article as: Sirohi Deepika, Smith Steven C, Epstein Jonathan I, Balzer Bonnie L, Simko Jeffry P, Balitzer Dana, Benhamida Jamal, Kryvenko Oleksandr N, Gupta Nilesh S, Paluru Swetha, da Cunha Isabela Werneck, Leal Daniel N, Williamson Sean R, de Peralta-Venturina Mariza, Amin Mahul B, Pericytic Tumors of the Kidney – A Clinicopathologic Analysis of 17 Cases, *Human Pathology* (2017), doi: [10.1016/j.humpath.2017.04.005](https://doi.org/10.1016/j.humpath.2017.04.005)

This is a PDF file of an unedited manuscript that has been accepted for publication. As a service to our customers we are providing this early version of the manuscript. The manuscript will undergo copyediting, typesetting, and review of the resulting proof before it is published in its final form. Please note that during the production process errors may be discovered which could affect the content, and all legal disclaimers that apply to the journal pertain.

**Pericytic Tumors of the Kidney – A Clinicopathologic Analysis of 17 Cases**

Deepika Sirohi, MD<sup>1\*</sup>, Steven C Smith, MD, PhD<sup>2\*</sup>, Jonathan I Epstein, MD<sup>3</sup>,  
 Bonnie L Balzer, MD, PhD<sup>1</sup>, Jeffery P Simko, PhD, MD<sup>4</sup>, Dana Balitzer, MD<sup>4</sup>,  
 Jamal Benhamida, MD<sup>4</sup>, Oleksandr N Kryvenko, MD<sup>5</sup>, Nilesch S Gupta, MD<sup>6</sup>,  
 Swetha Paluru, MD<sup>3</sup>, Isabela Werneck da Cunha, MD, PhD<sup>7</sup>, Daniel N Leal, AAS, BS<sup>1</sup>,  
 Sean R Williamson, MD<sup>6</sup>, Mariza de Peralta-Venturina, MD<sup>1</sup>, Mahul B Amin, MD<sup>1,8</sup>

<sup>1</sup>Department of Pathology and Laboratory Medicine, Cedars-Sinai Medical Center, Los Angeles, California, USA

<sup>2</sup>Departments of Pathology and Urology, Virginia Commonwealth University, School of Medicine, Richmond, Virginia, USA

<sup>3</sup>Departments of Pathology, Urology, and Oncology, The Johns Hopkins Medical Institutions, Baltimore, Maryland, USA

<sup>4</sup>Department of Pathology and Laboratory Medicine, University of California, San Francisco, California, USA

<sup>5</sup>Department of Pathology and Laboratory Medicine, Department of Urology, Sylvester Comprehensive Cancer Center, University of Miami Miller School of Medicine, Miami, Florida, USA

<sup>6</sup>Department of Pathology, Henry Ford Health System, Detroit, Michigan, USA

<sup>7</sup>Department of Anatomic Pathology, A.C. Camargo Cancer Center, Sao Paulo, Brazil

<sup>8</sup>Department of Pathology and Laboratory Medicine, University of Tennessee Health Sciences

\*Deepika Sirohi and Steven C Smith have equal contributions and are co-first authors on this manuscript

**Running Head:** Renal pericytic tumors

**Author for Correspondence:**

Professor and Chairman

Department of Pathology and Laboratory Medicine

University of Tennessee Health Sciences

930 Madison Avenue; Suite 531

Memphis, TN 38163

(901) 448-7020 (office)

(901) 448-1876 (fax)

mamin5@uthsc.edu

**Disclosures/Acknowledgements:** This work was presented in preliminary form at the 2016 United States and Canadian Academy of Pathology Meeting in Seattle, WA. The authors report no relevant conflicts of interest. The authors would like to thank Amy Kemper and Don Squier (Henry Ford Hospital, Detroit, MI, USA) for assistance with electron microscopy.

Download English Version:

<https://daneshyari.com/en/article/5716204>

Download Persian Version:

<https://daneshyari.com/article/5716204>

[Daneshyari.com](https://daneshyari.com)