

## Accepted Manuscript

Generalized Palisaded Neutrophilic and Granulomatous Dermatitis-a cutaneous manifestation of Chronic Myelomonocytic Leukemia? A Clinical, Histopathological and Molecular Study of Three Cases

Birgit Federmann MD, Irina Bonzheim PhD, Amir S. Yazdi MD, Janine Schmidt, Falko Fend MD, Gisela Metzler MD

PII: S0046-8177(17)30126-0  
DOI: doi: [10.1016/j.humpath.2017.04.010](https://doi.org/10.1016/j.humpath.2017.04.010)  
Reference: YHUPA 4195

To appear in: *Human Pathology*

Received date: 18 January 2017  
Revised date: 31 March 2017  
Accepted date: 6 April 2017



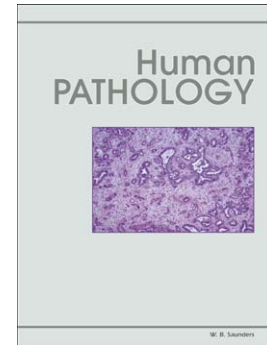

Please cite this article as: Federmann Birgit, Bonzheim Irina, Yazdi Amir S., Schmidt Janine, Fend Falko, Metzler Gisela, Generalized Palisaded Neutrophilic and Granulomatous Dermatitis-a cutaneous manifestation of Chronic Myelomonocytic Leukemia? A Clinical, Histopathological and Molecular Study of Three Cases, *Human Pathology* (2017), doi: [10.1016/j.humpath.2017.04.010](https://doi.org/10.1016/j.humpath.2017.04.010)

This is a PDF file of an unedited manuscript that has been accepted for publication. As a service to our customers we are providing this early version of the manuscript. The manuscript will undergo copyediting, typesetting, and review of the resulting proof before it is published in its final form. Please note that during the production process errors may be discovered which could affect the content, and all legal disclaimers that apply to the journal pertain.

Generalized Palisaded Neutrophilic and Granulomatous Dermatitis-  
a cutaneous manifestation of Chronic Myelomonocytic Leukemia?  
A Clinical, Histopathological and Molecular Study of Three Cases

Birgit Federmann MD<sup>1</sup>, Irina Bonzheim PhD<sup>1</sup>, Amir S. Yazdi MD<sup>2</sup>, Janine Schmidt<sup>1</sup>, Falko Fend MD<sup>1\*</sup>,  
Gisela Metzler MD<sup>2\*</sup>

<sup>1</sup>Institute of Pathology and Neuropathology and <sup>2</sup>Department of Dermatology, University Hospital  
and Comprehensive Cancer Center Tuebingen, University of Tuebingen, 72076 Tuebingen

\* FF and GM are both senior authors of this manuscript

**Address for correspondence**

Gisela Metzler, MD  
Department of Dermatology  
University Hospital Tübingen  
Liebermeisterstr. 25,  
72076 Tübingen, Germany  
Phone: 0049-7071-2983757  
Fax: 0049-7071-29-5450  
gisela.metzler@med.uni-tuebingen.de

Prof. Falko Fend, MD  
Institute of Pathology and Neuropathology  
University Hospital Tübingen  
Liebermeisterstr. 8  
72076 Tübingen  
Phone: 0049-7071-2982266  
Fax: 0049-7071-29-2258  
falko.fend@med.uni-tuebingen.de

**Running head:** PNGD as cutaneous manifestation in CMML

**Word count:**

Abstract: 158

Manuscript: 2857

**Conflict of interest**

The authors declare that there is no conflict of interest.

BF is supported by the TÜFF-program, University of Tübingen (project 2320-0-0)

**Key Words:**

CMML, cutaneous infiltrate, neutrophilic granulomatous dermatitis, interstitial granulomatous dermatitis, *SRSF2* mutation

**Abstract**

Palisaded neutrophilic and granulomatous dermatitis (PNGD) is characterized by erythematous papules or plaques on trunk or limbs and is frequently associated with rheumatological, autoimmune

Download English Version:

<https://daneshyari.com/en/article/5716213>

Download Persian Version:

<https://daneshyari.com/article/5716213>

[Daneshyari.com](https://daneshyari.com)