

## Accepted Manuscript

The histologic evolution of revealed, acute abruptions

Athena L. Chen MD, Ilona T. Goldfarb MD,MPH, Aristana O. Scourtas, Drucilla J. Roberts MD

PII: S0046-8177(17)30278-2  
DOI: doi: [10.1016/j.humpath.2017.08.007](https://doi.org/10.1016/j.humpath.2017.08.007)  
Reference: YHUPA 4301

To appear in: *Human Pathology*

Received date: 26 May 2017  
Revised date: 27 July 2017  
Accepted date: 5 August 2017



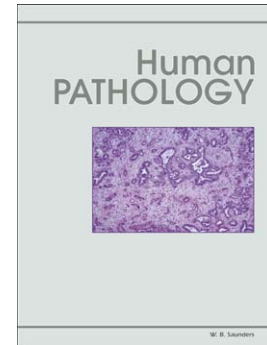

Please cite this article as: Chen Athena L., Goldfarb Ilona T., Scourtas Aristana O., Roberts Drucilla J., The histologic evolution of revealed, acute abruptions, *Human Pathology* (2017), doi: [10.1016/j.humpath.2017.08.007](https://doi.org/10.1016/j.humpath.2017.08.007)

This is a PDF file of an unedited manuscript that has been accepted for publication. As a service to our customers we are providing this early version of the manuscript. The manuscript will undergo copyediting, typesetting, and review of the resulting proof before it is published in its final form. Please note that during the production process errors may be discovered which could affect the content, and all legal disclaimers that apply to the journal pertain.

The histologic evolution of revealed, acute abruptions

Athena L. Chen, MD<sup>a</sup>, Ilona T. Goldfarb, MD, MPH<sup>b</sup>, Aristana O. Scourtas<sup>c</sup>, Drucilla J. Roberts, MD<sup>a</sup>

<sup>a</sup>Department of Pathology, Massachusetts General Hospital, Boston, MA.

<sup>b</sup>Department of Obstetrics and Gynecology, Division of Maternal Fetal Medicine, Massachusetts General Hospital, Boston, MA.

<sup>c</sup>Tufts University, Medford, MA.

D.J.R. reports receiving authorship royalties from *UpToDate*; the other authors have no disclosures.

A subset of the findings reported here was presented at the 2016 Fall Meeting of the Society for Pediatric Pathology, in Honolulu, HI, October 6-9, 2016.

Corresponding Author: Drucilla J. Roberts. Mailing address: 55 Fruit Street, Warren 219, Boston, MA 02114. Phone: 617-724-1415. Fax: 617-726-7474. Email address:

[djroberts@mgh.harvard.edu](mailto:djroberts@mgh.harvard.edu)

Key words: acute abruption, placenta, retroplacental hematoma, chorioamnionitis, decidual inflammation

Download English Version:

<https://daneshyari.com/en/article/5716249>

Download Persian Version:

<https://daneshyari.com/article/5716249>

[Daneshyari.com](https://daneshyari.com)