

## Accepted Manuscript

Metastatic thyroid carcinoma without identifiable primary tumor within the thyroid gland: a retrospective study of a rare phenomenon

Bin Xu MD, PhD, Theresa Scognamiglio MD, Perry R Cohen MD, Manju L Prasad MD, Adnan Hasanovic, R Michael Tuttle MD, Nora Katabi MD, Ronald A. Ghossein MD

PII: S0046-8177(17)30170-3  
DOI: doi: [10.1016/j.humpath.2017.05.013](https://doi.org/10.1016/j.humpath.2017.05.013)  
Reference: YHUPA 4232

To appear in: *Human Pathology*

Received date: 21 March 2017  
Revised date: 4 May 2017  
Accepted date: 10 May 2017



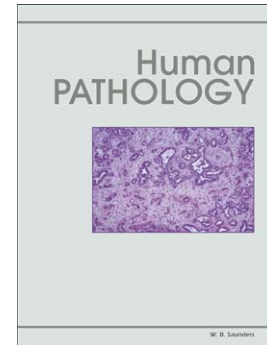

Please cite this article as: Xu Bin, Scognamiglio Theresa, Cohen Perry R, Prasad Manju L, Hasanovic Adnan, Michael Tuttle R, Katabi Nora, Ghossein Ronald A., Metastatic thyroid carcinoma without identifiable primary tumor within the thyroid gland: a retrospective study of a rare phenomenon, *Human Pathology* (2017), doi: [10.1016/j.humpath.2017.05.013](https://doi.org/10.1016/j.humpath.2017.05.013)

This is a PDF file of an unedited manuscript that has been accepted for publication. As a service to our customers we are providing this early version of the manuscript. The manuscript will undergo copyediting, typesetting, and review of the resulting proof before it is published in its final form. Please note that during the production process errors may be discovered which could affect the content, and all legal disclaimers that apply to the journal pertain.

**Metastatic thyroid carcinoma without identifiable primary tumor within the thyroid gland: a retrospective study of a rare phenomenon**

Bin Xu MD, PhD<sup>1</sup>, Theresa Scognamiglio MD<sup>2</sup>, Perry R Cohen MD<sup>3</sup>, Manju L Prasad MD<sup>4</sup>, Adnan Hasanovic<sup>5</sup>, R Michael Tuttle MD<sup>6</sup>, Nora Katabi MD<sup>7</sup>, Ronald A. Ghossein MD<sup>7</sup>

<sup>1</sup>Department of pathology, Sunnybrook Health Sciences Centre, Toronto, ON, Canada; <sup>2</sup>Department of pathology, Cornell University, New York, NY, US; <sup>3</sup>Montefiore Medical Center, New York, NY, US;

<sup>4</sup>Yale School of Medicine, New Haven, CT, US; <sup>5</sup>Lennox Hill Hospital, New York, NY, US; <sup>6</sup>Department of Medicine and <sup>7</sup>Pathology, Memorial Sloan Kettering Cancer center, New York, NY, US

**Corresponding Author:**

Ronald Ghossein MD

Department of Pathology

Memorial Sloan-Kettering Cancer Center

1275 York Avenue

New York, New York, 10065

E-mail: ghosseir@mskcc.org

**Running title:** Metastatic PTC without detectable primary carcinoma

**Keywords:** Papillary thyroid carcinoma, occult primary thyroid carcinoma, lymph node metastasis.

No competing financial interests exist for all contributory authors.

**Funding:** Research reported in this publication was supported in part by the Cancer Center Support Grant of the National Institutes of Health/National Cancer Institute under award number P30CA008748.

The content is solely the responsibility of the authors and does not necessarily represent the official views of the National Institutes of Health.

Emails:

bin1.xu@sunnybrook.ca

ths9004@med.cornell.edu

pecohen@montefiore.org

manju.prasad@yale.edu

hasanovic@gmail.com

tuttlem@mskcc.org

katabin@mskcc.org

ghosseir@mskcc.org

Download English Version:

<https://daneshyari.com/en/article/5716324>

Download Persian Version:

<https://daneshyari.com/article/5716324>

[Daneshyari.com](https://daneshyari.com)