Contents lists available at ScienceDirect

Veterinary Microbiology

journal homepage: www.elsevier.com/locate/vetmic

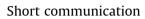

Genome sequencing reveals strain dynamics of methicillin-resistant *Staphylococcus aureus* in the same household in the context of clinical disease in a person and a dog



Meghan F. Davis^{a,*}, Ana M. Misic^b, Daniel O. Morris^b, John T. Moss^c, Pam Tolomeo^d, Daniel P. Beiting^b, Irving Nachamkin^d, Ebbing Lautenbach^{e,1}, Shelley C. Rankin^{b,1}

^a Department of Environmental Health Sciences, Johns Hopkins Bloomberg School of Public Health, 615 North Wolfe Street, Baltimore, MD 21205, USA ^b Department of Clinical Studies, School of Veterinary Medicine, University of Pennsylvania, 3900 Delancey St., Philadelphia, Pennsylvania 19104, USA ^c Brandywine Valley Veterinary Hospital, 2580 Strasburg Rd., Coatesville, PA 19320, USA

^d Department of Pathology and Laboratory Medicine, Perelman School of Medicine, University of Pennsylvania, 3400 Civic Center Blvd, Bldging 421, Philadelphia, 19104, USA

^e Center for Clinical Epidemiology and Biostatistics, Perelman School of Medicine, University of Pennsylvania, 3400 Civic Center Blvd, Bldging 421, Philadelphia, 19104, USA

ARTICLE INFO

Article history: Received 5 September 2014 Received in revised form 9 September 2015 Accepted 15 September 2015

Keywords: MRSA Canine SSTI SSI Antimicrobial resistance

ABSTRACT

The strain dynamics of methicillin-resistant *Staphylococcus aureus* (MRSA) isolates from people and the household dog were investigated. The isolates were identified in the context of a randomized controlled trial that tested household-wide decolonization of people. Genotypic comparison of MRSA isolates obtained from two household members, the dog, and home surfaces over a three-month period failed to implicate the pet or the home environment in recurrent colonization of the household members. However, it did implicate the pet's bed in exposure of the dog prior to the dog's infection. Whole genome sequencing was performed to differentiate the isolates. This report also describes introduction of diverse strains of MRSA into the household within six weeks of cessation of harmonized decolonization treatment of people and treatment for infection in the dog. These findings suggest that community sources outside the home may be important for recurrent MRSA colonization or infection.

© 2015 Elsevier B.V. All rights reserved.

1. Introduction

Community-associated methicillin-resistant *Staphylococcus aureus* (CA-MRSA), including USA300 strains, plays a major part in the epidemic of MRSA in people in the United States (Klein et al., 2009). Of particular concern is the propensity for cases or their household members to develop recurrent colonization or episodes of MRSA skin or soft tissue infection (SSTI)(Lautenbach et al., 2010; Fritz et al., 2012). Interrupting human-to-human transmission has been tested using household-wide decolonization treatment approaches, but with mixed success (Fritz et al., 2012), suggesting that other sources inside or outside the home may influence recurrent colonization. Within the home, surfaces and companion animals have been identified as potential reservoirs of MRSA, highlighting the importance of a one health approach to investigate drivers of household transmission of MRSA (Davis et al., 2012b). Previous reports have strongly implicated companion animals in potential maintenance or recurrence of human MRSA colonization or infection (Faires et al., 2009; Bramble et al., 2011; Ferreira et al., 2011), with multiple case reports documenting that treatment of pets was required to clear human MRSA (Manian, 2003; van Duijkeren et al., 2004, 2005; Sing et al., 2008). Hence, as part of a randomized controlled trial that tested household-wide decolonization treatment of people, patients were enrolled with CA-MRSA skin or soft tissue infection (SSTI). In addition to these index cases, their household members and pet(s) also were enrolled. MRSA was isolated from a SSTI in a patient (a dog owner), and also from a subsequent surgical site infection (SSI) in the patient's dog. MRSA colonization was observed in the people up to three-months later. This report describes the strain dynamics of these isolates using multiple genetic typing methods.

2. Methods

The household, which consisted of the index patient and a white female household member in her 30s, enrolled in the

* Corresponding author.

¹ E.L. and S.C.R. contributed equally to this work.



E-mail address: mdavis65@jhu.edu (M.F. Davis).

Epidemiology and Prevention of MRSA Transmission in the Community trial (NCT00966446) (Cluzet et al., 2015a,b). Four weeks after the index patient's MRSA SSTI diagnosis, the two people in the household were randomized at the baseline study visit to receive one week of twice-daily nasal mupirocin treatment and two body washes with 4% chlorhexidine gluconate (Hibiclens[®], Mölnlycke Health Care, Norcross, Georgia), Mupirocin and Hibiclens[®] were received one week prior to development of SSI in the dog. This treatment involved daily reminders via text message during the week of treatment and a daily log of treatment adherence. The household members reported full compliance with the protocol. At the baseline visit and at subsequent biweekly intervals, household members also provided EswabsTM (Copan Diagnostics, Murrieta, CA) obtained from nares, axillae/groin, and (for the index patient) the healed lesion site to test for S. aureus (MSSA and MRSA) by culture. Household members provided swabs at baseline (visit one), two weeks later (visit two), eight weeks later (visit four), and 12 weeks later (visit seven) (Fig. 1).

The household concurrently enrolled in the Pets and Environmental Transmission of Staphylococci (PETS) study, which involved sampling of the dog and the home environment at visits one and seven. Electrostatic cloths (SwifferTM, Proctor & Gamble) were used as previously described for surface sampling (Davis et al., 2012a). Samples were preserved in sterile, sealed stomacher bags until culture. Sites sampled were (1) the top of the refrigerator, (2) the handle of the refrigerator, (3) the top of the television, (4) the television remote, (5) a kitchen towel, (6) the bathroom faucet handle, (7) the index patient's pillow, and (8) the dusty surface of the headboard of the bed. Sterile BBLTM culturettes (BD, Franklin Lakes, NJ) were used to collect samples from the dog's nares, mouth, inguinal skin, and perineum. Electrostatic cloths were used to collect a sample from the "petting zone" on the dorsum of the dog and from the dog's bed.

Human EswabTM (Copan Diagnostics, Murrieta CA) samples were streaked onto CHROMagar MRSA agar plates (BD, Sparks MD) and incubated at 37 °C for 24–48 h. Environmental cloths and animal swabs and cloths were cultured for methicillin-susceptible and methicillin-resistant coagulase-positive staphylococci using parallel broth enrichment protocols. Presumptive staphylococcal isolates were identified on Columbia CNA blood agar (BD, Sparks MD) and individual isolates were sub-cultured to Baird Parker agar (BD, Sparks MD) and incubated at 37 °C for 48 h as previously described (Davis et al., 2012a). Isolates were frozen at -80 °C in MicrobankTM tubes (Pro-Lab Diagnostics, Canada) until further testing.

The staphylococcal species was confirmed using a multiplex PCR assay that amplifies species-specific segments of the nuclease gene (nuc) (Hirotaki et al., 2011). MRSA isolates were confirmed to carry *mecA* by presence of a universal *mecA*/C sequence and

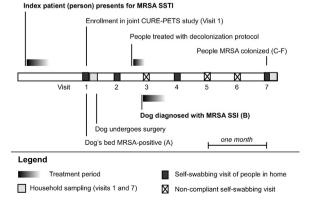

Fig. 1. Timeline for the household, demonstrating when isolates were collected from the dog's bed, the dog, the index patient (dog owner), and the household member.

absence of the *mecC* gene using sequential PCR, with ATCC43300 as *mecA*-positive and LGA251 as *mecC*-positive controls (Garcia-Alvarez et al., 2011). Isolates were tested for antimicrobial susceptibility to amikacin (AMK), cefoxitin (FOX), chloramphenicol (C), ciprofloxacin (CIP), clindamicin (CLI), erythromycin (ERY), gentamicin, linezolid (LZD), quinupristin-dalfopristin (SYN), tetracycline (TE), and trimethoprim-sulfamethoxazole (SXT) prior to cryopreservation using Kirby-Bauer disc diffusion testing according to CLSI standards (CLSI, 2013). Mupirocin and vancomycin susceptibilities were evaluated via E-test[®] analysis (Biomerieux, Marcy l'Etoile, France).

A priori, isolates were compared using PCR methods to identify Panton-Valentine leukocidin (PVL) genes, pulsed-field gel electrophoresis (PFGE), *S. aureus* protein A (*spa*) typing, and staphylococcal chromosomal cassette (SCC*mec*) typing (Shopsin et al., 1999; McDougal et al., 2003; Milheirico et al., 2007; Zhang et al., 2008). Isolates then were subjected to pyrosequencing via 454 chemistry using the Genome Sequencer FLX System (Roche, Branford, CT, USA). Single-nucleotide polymorphisms (SNPs) were compared to assess overall relatedness, using a cut-off of \leq 60 SNPs for cluster assignment (Tong et al., 2015). Details of these methods and additional results are provided in the online supplement.

3. Results

The human index patient was a white male in his 30s who presented as an outpatient to the emergency department (ED) after a two-week history of soft tissue swelling of the neck. The patient had a temperature of 37.2 °C and reported no co-morbidities present. The attending physician diagnosed a non-draining, indurated abscess on the neck; incised and drained the abscess; administered one dose of intravenous clindamycin in the ED; and prescribed oral, twice daily trimetho-prim-sulfamethoxazole and Hibiclens[®] use for ten days. Culture of pus from the abscess confirmed MRSA. The isolate was discarded by the hospital laboratory before study staff could request it for additional testing.

A 23-month old female spayed 32 kg Italian Mastiff presented for outpatient Tibial Tuberosity advancement surgery to repair a ruptured cranial cruciate ligament on the right stifle two days after the study baseline visit (visit one) and four weeks after the index patient's ED visit. This surgery involved implantation of a 6-prong plate, 12 mm cage titanium implant, and cancellous bone graft, as well as additional C-laser treatments. Four weeks later, SSI was diagnosed by the veterinary surgeon. A commercial veterinary diagnostic laboratory identified the infecting organism as MRSA (Isolate B). An additional swab was submitted to study staff. A three-week course of oral, twice daily clindamycin was prescribed and the dog's bed was laundered.

A MRSA isolate (Isolate A) was cultured from the dog's bed at visit one, prior to the surgery. No other environmental isolates at either visit were found to be *S. aureus*. No MRSA isolates were cultured from the index patient and household member at baseline, at visit two, or at visit four. No *S. aureus* isolates were identified from the dog at visit one. At visit seven, MRSA was isolated from both household members (Isolates C-F). At visit seven, a methicillin-susceptible *S. aureus* (MSSA) was cultured from the dog's perineum (Isolate G).

MRSA isolates from the dog bed at visit one, prior to the surgery, and from the dog's surgical site infection at visit three were 100% identical by PFGE and had an identical *spa* type (t121, a deletion variant of *spa* type t008–USA300) (Fig. 2). Both isolates were positive for the PVL gene. At visit seven, both household members were positive for MRSA from multiple sites. PFGE indicated that the isolates from the index patient's axillae/groin, the index patient's healed lesion and the household member nares were related

Download English Version:

https://daneshyari.com/en/article/5799825

Download Persian Version:

https://daneshyari.com/article/5799825

Daneshyari.com