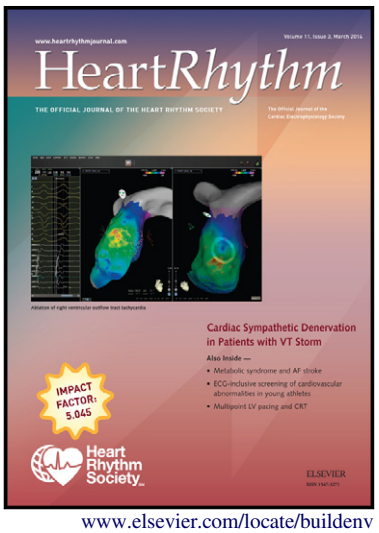

www.elsevier.com/locate/buildenv

Radiofrequency Catheter Ablation of Ventricular Arrhythmias Originating from the Continuum between the Aortic Sinus of Valsalva and the Left Ventricular Summit: Electrocardiographic Characteristics and Correlative Anatomy

Chin-Yu Lin M.D., Fa-Po Chung M.D., Yenn-Jiang Lin M.D., Ph.D., Eric Chong MBBS, Shih-Lin Chang M.D., Ph.D., Li-Wei Lo M.D., Ph.D., Yu-Feng Hu M.D., Ph.D., Ta-Chuan Tuan M.D., Tze-Fan Chao M. D., Jo-Nan Liao M.D., Yao-Ting Chang M.D., Yun-Yu Chen M.P.H., Chun-Ku Chen M.D., Chuen-Wang Chiou M.D, Hsuan-Ming Tsao M.D., Shih-Ann Chen M.D.

PII: S1547-5271(15)01120-0
DOI: http://dx.doi.org/10.1016/j.hrthm.2015.08.030
Reference: HRTHM6411

To appear in: *Heart Rhythm*

Cite this article as: Chin-Yu Lin M.D., Fa-Po Chung M.D., Yenn-Jiang Lin M.D., Ph.D., Eric Chong MBBS, Shih-Lin Chang M.D., Ph.D., Li-Wei Lo M.D., Ph.D., Yu-Feng Hu M.D., Ph.D., Ta-Chuan Tuan M.D., Tze-Fan Chao M.D., Jo-Nan Liao M.D., Yao-Ting Chang M.D., Yun-Yu Chen M.P.H., Chun-Ku Chen M.D., Chuen-Wang Chiou M.D, Hsuan-Ming Tsao M.D., Shih-Ann Chen M.D., Radiofrequency Catheter Ablation of Ventricular Arrhythmias Originating from the Continuum between the Aortic Sinus of Valsalva and the Left Ventricular Summit: Electrocardiographic Characteristics and Correlative Anatomy, *Heart Rhythm,* http://dx.doi.org/10.1016/j.hrthm.2015.08.030

Radiofrequency Catheter Ablation of Ventricular Arrhythmias Originating from the Continuum between the Aortic Sinus of Valsalva and the Left Ventricular Summit: Electrocardiographic Characteristics and Correlative Anatomy

Chin-Yu Lin, M.D.[1,2], Fa-Po Chung, M.D.[1,2], Yenn-Jiang Lin, M.D., Ph.D.[1,2], Eric Chong, MBBS[3], Shih-Lin Chang, M.D., Ph.D.[1,2], Li-Wei Lo, M.D., Ph.D.[1,2], Yu-Feng Hu, M.D., Ph.D.[1,2], Ta-Chuan Tuan, M.D.[1,2], Tze-Fan Chao, M.D.[1,2], Jo-Nan Liao, M.D.[1,2], Yao-Ting Chang, M.D.[1,2], Yun-Yu Chen, M.P.H.[1,4], Chun-Ku Chen, M.D.[5], Chuen-Wang Chiou, M.D[1,2]., Hsuan-Ming Tsao, M.D.[6*], and Shih-Ann Chen, M.D.[1,2*]

[1]Division of Cardiology, Department of Medicine, Taipei Veterans General Hospital, Taipei, Taiwan. [2]Department of Medicine, National Yang-Ming University School of Medicine, Taipei, Taiwan. [3]Division of Cardiology, Department of Medicine, Alexandra Hospital, Jurong Health, Singapore. [4]Institute of Epidemiology and Preventive Medicine College of Public Health, National Taiwan University, Taipei, Taiwan. [5]Department of Radiology, Taipei Veterans General Hospital, Taipei, Taiwan, ROC. [6]Division of Cardiology, National Yang-Ming University Hospital, I-Lan, Taiwan.

[The first two authors contributed equally to this article.]

Running title: ECG Predictors of LV Summit VA

Total word count: 3955

*Address for correspondence

Shih-Ann Chen, M.D.

Division of Cardiology, Department of Medicine, Taipei Veterans General Hospital, No. 201,