Author's Accepted Manuscript

Temporal-Component Analysis of Diastolic Electrograms in Ventricular Tachycardia Differentiates Non-Vulnerable Regions of the Circuit

Moloy Das MBBS, Eugene Downar MD, Stéphane Massé MASc, Louise Harris MBChB, FHRS, Doug Cameron MD, Krishnakumar Nair MD, Vijay S. Chauhan MD, Danna A. Spears MD, Andrew C. Ha MD, Nicholas Jackson MD, Kumaraswamy Nanthakumar MD



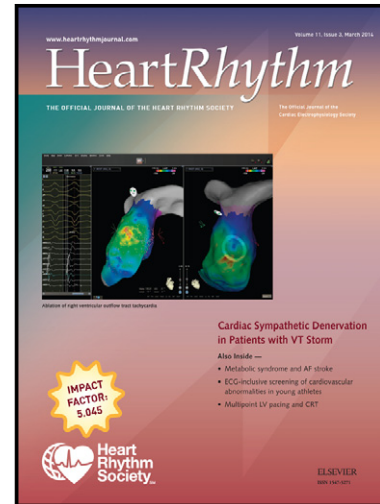

www.elsevier.com/locate/buildenv

PII: S1547-5271(15)00561-5
DOI: <http://dx.doi.org/10.1016/j.hrthm.2015.05.004>
Reference: HRTM6267

To appear in: *Heart Rhythm*

Cite this article as: Moloy Das MBBS, Eugene Downar MD, Stéphane Massé MASc, Louise Harris MBChB, FHRS, Doug Cameron MD, Krishnakumar Nair MD, Vijay S. Chauhan MD, Danna A. Spears MD, Andrew C. Ha MD, Nicholas Jackson MD, Kumaraswamy Nanthakumar MD, Temporal-Component Analysis of Diastolic Electrograms in Ventricular Tachycardia Differentiates Non-Vulnerable Regions of the Circuit, *Heart Rhythm*, <http://dx.doi.org/10.1016/j.hrthm.2015.05.004>

This is a PDF file of an unedited manuscript that has been accepted for publication. As a service to our customers we are providing this early version of the manuscript. The manuscript will undergo copyediting, typesetting, and review of the resulting galley proof before it is published in its final citable form. Please note that during the production process errors may be discovered which could affect the content, and all legal disclaimers that apply to the journal pertain.

**Temporal-Component Analysis of Diastolic Electrograms in Ventricular Tachycardia
Differentiates Non-Vulnerable Regions of the Circuit**

Short title: Characteristics of diastolic electrograms in VT

Moloy Das MBBS, Eugene Downar MD, Stéphane Massé MASc, Louise Harris MBChB,
FHRS, Doug Cameron MD, Krishnakumar Nair MD, Vijay S. Chauhan MD, Danna A. Spears
MD, Andrew C. Ha MD, Nicholas Jackson MD and Kumaraswamy Nanthakumar MD.

Division of Cardiology, University Health Network, Toronto General Hospital, 150 Gerrard
Street West, Toronto, Ontario, M5G 2C4, Canada

Word count: 4380

Conflicts of Interest: None

Address Correspondence to:

Kumaraswamy Nanthakumar, MD

Division of Cardiology, Toronto General Hospital, 150 Gerrard Street West, GW3-522,
Toronto, Ontario, Canada, M5G 2C4

Phone: +1 (416) 340-4442

Fax: +1 (416) 340-4457

Email: k.nanthakumar@uhn.on.ca

Download English Version:

<https://daneshyari.com/en/article/5960230>

Download Persian Version:

<https://daneshyari.com/article/5960230>

[Daneshyari.com](https://daneshyari.com)