

## Accepted Manuscript

Thymoma related Myasthenia Gravis in humans and potential animal models

Alexander Marx, Stefan Porubskya, Djeda Belharazem, Güher Saruhan-Direskeneli, Berthold Schalke, Philipp Ströbel, Cleo-Aron Weis

PII: S0014-4886(15)00033-3  
DOI: doi: [10.1016/j.expneurol.2015.02.010](https://doi.org/10.1016/j.expneurol.2015.02.010)  
Reference: YEXNR 11930

To appear in: *Experimental Neurology*

Received date: 27 November 2014  
Revised date: 16 January 2015  
Accepted date: 4 February 2015



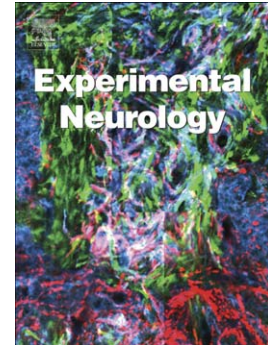

Please cite this article as: Marx, Alexander, Porubskya, Stefan, Belharazem, Djeda, Saruhan-Direskeneli, Güher, Schalke, Berthold, Ströbel, Philipp, Weis, Cleo-Aron, Thymoma related Myasthenia Gravis in humans and potential animal models, *Experimental Neurology* (2015), doi: [10.1016/j.expneurol.2015.02.010](https://doi.org/10.1016/j.expneurol.2015.02.010)

This is a PDF file of an unedited manuscript that has been accepted for publication. As a service to our customers we are providing this early version of the manuscript. The manuscript will undergo copyediting, typesetting, and review of the resulting proof before it is published in its final form. Please note that during the production process errors may be discovered which could affect the content, and all legal disclaimers that apply to the journal pertain.

## Thymoma related Myasthenia Gravis in humans and potential animal models

Alexander Marx<sup>1\*</sup>, Stefan Porubsky<sup>1</sup>; Djeda Belharazem<sup>1</sup>, Güher Saruhan-Direskeneli<sup>2</sup>, Berthold Schalke<sup>3</sup>, Philipp Ströbel<sup>4</sup>; Cleo-Aron Weis<sup>1</sup>

<sup>1</sup> Institute of Pathology, University Medical Centre Mannheim, University of Heidelberg, Theodor-Kutzer-Ufer 1-3, D-68167 Mannheim, Germany, Tel. +49-621-383-2275; Fax. +49-621-383-2005, alexander.marx@umm.de; cleo-aron.weis@medma.uni-heidelberg.de

<sup>2</sup> Department of Physiology, Istanbul Faculty of Medicine, Istanbul University, Capa 34093, Istanbul, Turkey, Tel.: +90-212-635-2631, gsaruhan@istanbul.edu.tr

<sup>3</sup> Department of Neurology, Bezirkskrankenhaus, University of Regensburg, D-93042 Regensburg, Germany, Tel. +49-941-941-3001; Fax. +49-941-041-3005; schalke@medbo.de

<sup>4</sup> Institute of Pathology, University of Göttingen, Robert-Koch-Str. 40, D-37075 Göttingen, Germany, Tel +49-551-39-6858; Fax. +49-551-39-8627; philipp.stroebel@med.uni-goettingen.de

\*Corresponding Author:

Alexander Marx, MD

Institute of Pathology, University Medical Centre Mannheim, University of Heidelberg, Theodor-Kutzer-Ufer 1-3, D-68167 Mannheim, Germany

Tel. +49-621-383-2112; Fax. +49-621-383-2005; alexander.marx@umm.de

The authors confirm that they have no conflict of interest

Download English Version:

<https://daneshyari.com/en/article/6017413>

Download Persian Version:

<https://daneshyari.com/article/6017413>

[Daneshyari.com](https://daneshyari.com)