

## Accepted Manuscript

Development of the human fetal hippocampal formation during early second trimester

Xinting Ge, Yonggang Shi, Junning Li, Zhonghe Zhang, Xiangtao Lin, Jinfeng Zhan, Haitao Ge, Junhai Xu, Qiaowen Yu, Yuan Leng, Gaojun Teng, Lei Feng, Haiwei Meng, Yuchun Tang, Fengchao Zang, Arthur W. Toga, Shuwei Liu



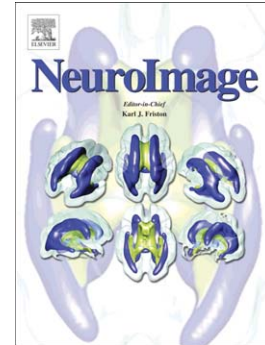

PII: S1053-8119(15)00560-1  
DOI: doi: [10.1016/j.neuroimage.2015.06.055](https://doi.org/10.1016/j.neuroimage.2015.06.055)  
Reference: YNIMG 12352

To appear in: *NeuroImage*

Received date: 25 November 2014  
Accepted date: 18 June 2015

Please cite this article as: Ge, Xinting, Shi, Yonggang, Li, Junning, Zhang, Zhonghe, Lin, Xiangtao, Zhan, Jinfeng, Ge, Haitao, Xu, Junhai, Yu, Qiaowen, Leng, Yuan, Teng, Gaojun, Feng, Lei, Meng, Haiwei, Tang, Yuchun, Zang, Fengchao, Toga, Arthur W., Liu, Shuwei, Development of the human fetal hippocampal formation during early second trimester, *NeuroImage* (2015), doi: [10.1016/j.neuroimage.2015.06.055](https://doi.org/10.1016/j.neuroimage.2015.06.055)

This is a PDF file of an unedited manuscript that has been accepted for publication. As a service to our customers we are providing this early version of the manuscript. The manuscript will undergo copyediting, typesetting, and review of the resulting proof before it is published in its final form. Please note that during the production process errors may be discovered which could affect the content, and all legal disclaimers that apply to the journal pertain.

# Development of the human fetal hippocampal formation during early second trimester

Xinting Ge <sup>a,b</sup>, Yonggang Shi <sup>b</sup>, Junning Li <sup>b</sup>, Zhonghe Zhang <sup>a,c</sup>, Xiangtao Lin <sup>a,d</sup>, Jinfeng Zhan <sup>a</sup>, Haitao Ge <sup>a</sup>, Junhai Xu <sup>a</sup>, Qiaowen Yu <sup>a,c</sup>, Yuan Leng <sup>a</sup>, Gaojun Teng <sup>e</sup>, Lei Feng <sup>a</sup>, Haiwei Meng <sup>a</sup>, Yuchun Tang <sup>a</sup>, Fengchao Zang <sup>e</sup>, Arthur W. Toga <sup>b,\*</sup>, Shuwei Liu <sup>a,\*\*</sup>

<sup>a</sup> *Research Center for Sectional and Imaging Anatomy, Shandong Provincial Key Laboratory of Mental Disorders, Shandong University School of Medicine, 44 Wen-hua Xi Road, 250012 Jinan, Shandong, China*

<sup>b</sup> *Laboratory of Neuro Imaging, Institute of Neuroimaging and Informatics, Keck School of Medicine of University of Southern California, Los Angeles, CA 90033, USA*

<sup>c</sup> *Department of Medical Imaging, Provincial Hospital Affiliated to Shandong University, 250021 Jinan, Shandong, China*

<sup>d</sup> *Department of MRI, Shandong Institute for Medical Imaging, 250021 Jinan, Shandong, China*

<sup>e</sup> *Department of Radiology, Zhong Da Hospital, Southeast University School of Clinical Medicine, 210009 Nanjing, Jiangsu, China*

\* Corresponding author.

\*\* Corresponding author. Tel: +86 531 88382093, Fax: +86 531 88382502.

E-mail addresses: toga@loni.usc.edu (A.W. Toga), liusw@sdu.edu.cn (S. Liu).

Download English Version:

<https://daneshyari.com/en/article/6024800>

Download Persian Version:

<https://daneshyari.com/article/6024800>

[Daneshyari.com](https://daneshyari.com)