International Journal of Infectious Diseases 14S (2010) e246–e249

Contents lists available at ScienceDirect

International Journal of Infectious Diseases

journal homepage: www.elsevier.com/locate/ijid

Case Report

Resolution of secondary pulmonary alveolar proteinosis following treatment of rhinocerebral aspergillosis

Kun-Pei Lin [a], Wang-Huei Sheng [a,b,*], Cheng-Ping Wang [c], Yih-Leong Chang [d], Shang-Chwen Chang [a]

[a] Department of Internal Medicine, National Taiwan University Hospital, 7 Chung-Shan South Road, Taipei 100, Taiwan
[b] Division of Infectious Diseases, Far-Eastern Memorial Hospital, Panchiao, Taiwan
[c] Department of Otopharyngology, National Taiwan University Hospital, Taipei, Taiwan
[d] Department of Pathology, National Taiwan University Hospital, Taipei, Taiwan

ARTICLE INFO

Article history:
Received 15 April 2009
Received in revised form 27 August 2009
Accepted 27 October 2009

Corresponding Editor: William Cameron, Ottawa, Canada

Keywords:
Rhinocerebral aspergillosis
Pulmonary alveolar proteinosis

SUMMARY

Pulmonary alveolar proteinosis can be secondary to inhaled dust exposure, malignancy, and chronic pulmonary infections. However, pulmonary alveolar proteinosis secondary to extrapulmonary aspergillosis has never been reported. We report herein a case of pulmonary alveolar proteinosis secondary to invasive rhinocerebral aspergillosis. Neither immune modulators nor whole lung lavage was applied during the treatment course. The severe respiratory distress subsided, hypoxia resolved, and radiological infiltrates improved following the successful treatment of invasive rhinocerebral aspergillosis alone.

1. Introduction

Pulmonary alveolar proteinosis (PAP) is a rare disease with an estimated annual incidence of 0.36 and prevalence of 3.70 cases per million population.[1] The disease is sub-grouped into three types: congenital, idiopathic, and secondary. It is characterized by excess accumulation of diastase-resistant, periodic acid-Schiff (PAS)-positive granular lipoproteinaceous materials in the alveoli and terminal bronchioli due to the impairment of surfactant clearance by alveolar macrophages.[2,3] Aspergillosis is a common fungal infection of the paranasal sinuses in immunocompromised hosts, such as those with diabetes and patients with leukemia.[4] About 10% of the patients with invasive rhinal aspergillosis have central nervous system (CNS) involvement.[5] The mortality rate of rhinocerebral aspergillosis approaches 90%, even with vigorous surgery and antifungal chemotherapy.[6]

Secondary PAP accounts for less than 10% of the cases. Although it has been known to be associated with opportunistic infections, the development of PAP secondary to rhinocerebral aspergillosis in an immunocompetent patient has never been reported. Our case demonstrates the possible reversibility of secondary PAP after the resolution of the underlying causative infection and highlights the importance of early recognition in the treatment of rhinocerebral aspergillosis.

2. Case report

A 71-year-old woman presented to our hospital due to progressive exertional dyspnea and dry cough. She had also suffered from intermittent pulsatile headache, gustatory change, and postprandial vomiting for 2 months and had been treated for bacterial sinusitis with tension headache at local hospitals. There had been a 12-kg body weight loss within the past 10 months. The patient was a non-smoker and had no co-morbidities.

On admission, the patient was conscious. Her temperature was 37 °C, pulse rate 66 beats per minute, respiratory rate 20 breaths per minute, blood pressure 102/72 mmHg, and oxygen saturation 76–86% on room air. There was a left periorbital swelling, redness, ptosis, and pupil dilatation. Left third, fourth and sixth cranial nerve palsies were suspected. Chest examination disclosed fine crackles in the late inspiratory phase. Other physical and neurological examinations were unremarkable. Hemogram and blood biochemistry studies were within the normal range, except for an elevated lactate dehydrogenase level (LDH; 707 U/l, normal range 230–460 U/l). Serum tumor marker studies revealed elevated carcinoembryonic antigen (CEA; 18.6 ng/ml, normal <5.0 ng/ml) and carbohydrate antigen 19-9 (49.2, normal <37 U/ml). Blood gas analysis showed hypoxemia on room air (PaO_2 49.7 mmHg and $PaCO_2$ 35.5 mmHg). Autoimmune serology studies, sputum cytology and cultures were negative.

A standing chest radiography (CXR) showed bilateral diffuse interstitial infiltration and alveolar opacities (Fig. 1A). High-resolution computed tomography (HRCT) of the chest revealed

* Corresponding author. Tel.: +886 2 23123456x66842; fax: +886 2 23971412.
E-mail address: whsheng@ntu.edu.tw (W.-H. Sheng).

1201-9712/$36.00 – see front matter © 2010 International Society for Infectious Diseases. Published by Elsevier Ltd. All rights reserved.
doi:10.1016/j.ijid.2009.10.004

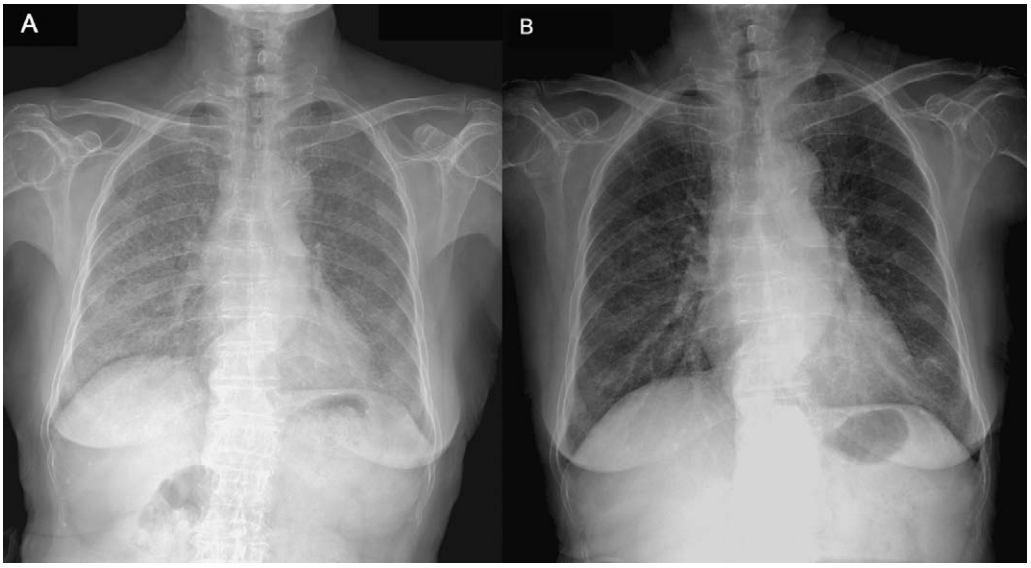

Fig. 1. The initial chest X-ray showed bilateral diffuse interstitial infiltration and alveolar opacities (A), which resolved after the successful treatment of rhinocerebral aspergillosis (B).

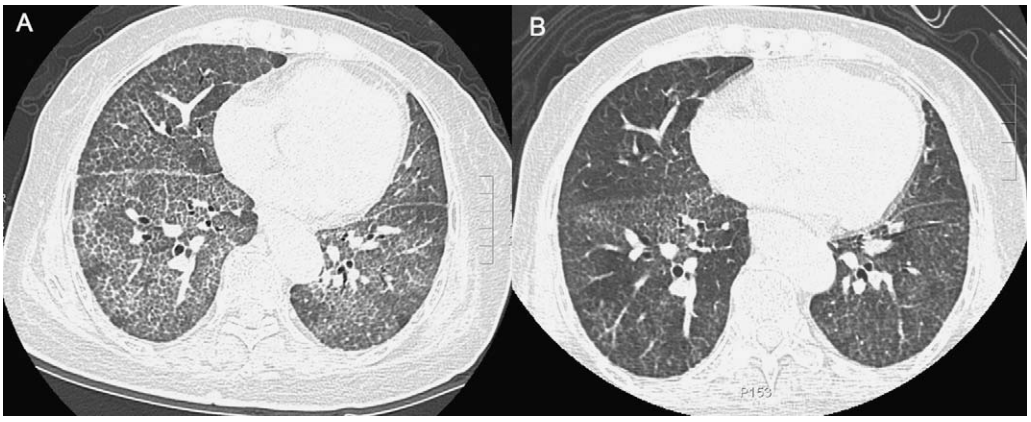

Fig. 2. The initial high-resolution computed tomography of the chest showed bilateral interlobular septal thickening on a background of ground-glass opacity in a crazy-paving pattern (A), which improved significantly after a 5-month antifungal therapy (B).

bilateral interlobular septal thickening on a background of ground-glass opacity in a crazy-paving pattern (Fig. 2A). A pulmonary function test disclosed a mild restrictive ventilatory defect with severe impairment of carbon monoxide diffusing capacity (DLCO). Brain magnetic resonance imaging (MRI) showed a 2.4 × 1.5 cm infiltrative mass at the left orbital apex, with left cavernous and left sphenoid sinus involvement. The tumor had a heterogeneous contrast enhancement and was with intermediate signal on both T1WI and T2WI images. Pulmonary alveolar proteinosis or bronchioloalveolar carcinoma was the initial differential diagnosis of the pulmonary lesions, and a sinonasal cancer, metastatic cancer, neurogenic tumor, or infectious process was the first impression according to the brain imaging findings. A video-assisted thoracoscopic lung biopsy and transethmoid sphenoid sinus biopsy were arranged. Histopathology studies from the pulmonary alveoli of two different lobes (right middle and right lower lung) showed diffuse filling with PAS-positive granular eosinophilic materials, indicating pulmonary alveolar proteinosis (Fig. 3A). In addition, there was no evidence of pulmonary infection, such as viral inclusion bodies, bacterial, fungal or mycobacterial infections, found on pathological studies or microbiological cultures. Results of sinus biopsy showed aggregation of septated, sharp-angled branching hyphae, and rhinocerebral aspergillosis was confirmed by microbiological culture (Fig. 3B).

Systemic antifungal therapy with liposomal amphotericin B (3–5 mg/kg/day, adjusted according to renal function status) and oral voriconazole (200 mg every 12 h) was administered after the tissue diagnosis. Monthly transethmoid surgery for sphenoidectomy, necrotic tissue debridement, and optic decompression was performed in the following 2 months. Transnasal endoscopy-assisted pus suction was done at two-week intervals. A brain MRI was carried out every 4 weeks. Although the lesion initially progressed with enlargement of size, occlusion of the left cavernous internal carotid artery, and small parietal infarcts, the patient's headache, vomiting, and left eye ptosis subsided; ophthalmoplegia and orbital apex syndrome improved; the gustatory abnormality recovered after 4 months. A brain MRI performed at the end of 5 months revealed a decreased lesion size. The antifungal combination therapy was administered for 5 months, followed by maintenance oral voriconazole therapy (200 mg every 12 h).

Taking into consideration the severity of the invasive rhinocerebral aspergillosis, no whole-lung lavage was performed throughout the treatment course, despite the initial poor oxygenation