Accepted Manuscript

Imaging findings of diabetes on post-mortem CT

Thomas D Ruder , Wolf Schweitzer , Garyfalia Ampanozi ,
Dominic Gascho , Patricia M Flach , Michael J Thali ,
Gary M Hatch

PII: S2212-4780(18)30016-9
DOI: [10.1016/j.jofri.2018.05.002](https://doi.org/10.1016/j.jofri.2018.05.002)
Reference: JOFRI 291



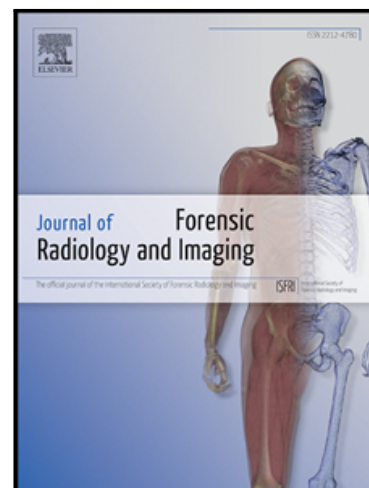

To appear in: *Journal of Forensic Radiology and Imaging*

Received date: 23 February 2018
Revised date: 3 May 2018
Accepted date: 3 May 2018

Please cite this article as: Thomas D Ruder , Wolf Schweitzer , Garyfalia Ampanozi ,
Dominic Gascho , Patricia M Flach , Michael J Thali , Gary M Hatch , Imaging findings of diabetes
on post-mortem CT, *Journal of Forensic Radiology and Imaging* (2018), doi: [10.1016/j.jofri.2018.05.002](https://doi.org/10.1016/j.jofri.2018.05.002)

This is a PDF file of an unedited manuscript that has been accepted for publication. As a service to our customers we are providing this early version of the manuscript. The manuscript will undergo copyediting, typesetting, and review of the resulting proof before it is published in its final form. Please note that during the production process errors may be discovered which could affect the content, and all legal disclaimers that apply to the journal pertain.

Highlights

- Long term effects of diabetes may be relevant to forensic investigations.
- Postmortem diagnosis of diabetes at autopsy is challenging.
- Many diabetes-associated findings are visible on postmortem CT (PMCT).
- Pre-autopsy PMCT may direct further investigations to confirm diabetes.
- This review provides an overview of PMCT findings associate to diabetes.

Download English Version:

<https://daneshyari.com/en/article/6555179>

Download Persian Version:

<https://daneshyari.com/article/6555179>

[Daneshyari.com](https://daneshyari.com)