

Accepted Manuscript

Title: A histopathological and biochemical evaluation of oxidative injury in the sciatic nerves of male rats exposed to a continuous 900-megahertz electromagnetic field throughout all periods of adolescence

Authors: Gökçen Kerimoğlu, Canan Güney, Şafak Ersöz, Ersan Odacı

PII: S0891-0618(17)30212-0
DOI: <https://doi.org/10.1016/j.jchemneu.2018.01.001>
Reference: CHENEU 1548

To appear in:

Received date: 4-11-2017
Revised date: 4-1-2018
Accepted date: 4-1-2018

Please cite this article as: Kerimoğlu, Gökçen, Güney, Canan, Ersöz, Şafak, Odacı, Ersan, A histopathological and biochemical evaluation of oxidative injury in the sciatic nerves of male rats exposed to a continuous 900-megahertz electromagnetic field throughout all periods of adolescence. *Journal of Chemical Neuroanatomy* <https://doi.org/10.1016/j.jchemneu.2018.01.001>

This is a PDF file of an unedited manuscript that has been accepted for publication. As a service to our customers we are providing this early version of the manuscript. The manuscript will undergo copyediting, typesetting, and review of the resulting proof before it is published in its final form. Please note that during the production process errors may be discovered which could affect the content, and all legal disclaimers that apply to the journal pertain.



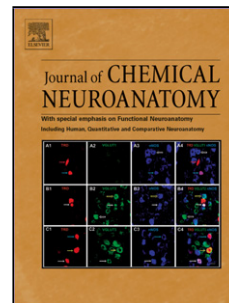

Title Page

Article title: A histopathological and biochemical evaluation of oxidative injury in the sciatic nerves of male rats exposed to a continuous 900-megahertz electromagnetic field throughout all periods of adolescence*

Authors: Gökçen Kerimoğlu ^a, Canan Güney ^a, Şafak Ersöz ^b, Ersan Odacı ^a

^a Department of Histology and Embryology, Karadeniz Technical University, Faculty of Medicine, Trabzon, Turkey

^b Department of Pathology, Medical Faculty, Karadeniz Technical University, Trabzon, Turkey

Correspondence: Asst. Prof. Gökçen Kerimoğlu

Department of Histology and Embryology,
Faculty of Medicine, Karadeniz Technical University,
Trabzon, Turkey.

Tel: +90 462 3777734.

Fax: +90 462 325 2270.

E-mail: gokcenkerimoglu@gmail.com ; gokcen_kaplan@yahoo.com

*This study appeared as a verbal presentation at the 15th International Congress of Histochemistry and Cytochemistry (ICHC 2017), 18-21 May, 2017, Antalya, Turkey.

Download English Version:

<https://daneshyari.com/en/article/8336113>

Download Persian Version:

<https://daneshyari.com/article/8336113>

[Daneshyari.com](https://daneshyari.com)