

Accepted Manuscript

Biochemical and histopathological effects of the stonefish (*Synanceia verrucosa*) venom in rats

Ahmad M. Khalil, Mohammad A. Wahsha, Khalid M. Abu Khadra, Maroof A. Khalaf, Tariq H. Al-Najjar



PII: S0041-0101(17)30418-X

DOI: [10.1016/j.toxicon.2017.12.052](https://doi.org/10.1016/j.toxicon.2017.12.052)

Reference: TOXCON 5786

To appear in: *Toxicon*

Received Date: 7 November 2017

Revised Date: 15 December 2017

Accepted Date: 30 December 2017

Please cite this article as: Khalil, A.M., Wahsha, M.A., Abu Khadra, K.M., Khalaf, M.A., Al-Najjar, T.H., Biochemical and histopathological effects of the stonefish (*Synanceia verrucosa*) venom in rats, *Toxicon* (2018), doi: [10.1016/j.toxicon.2017.12.052](https://doi.org/10.1016/j.toxicon.2017.12.052).

This is a PDF file of an unedited manuscript that has been accepted for publication. As a service to our customers we are providing this early version of the manuscript. The manuscript will undergo copyediting, typesetting, and review of the resulting proof before it is published in its final form. Please note that during the production process errors may be discovered which could affect the content, and all legal disclaimers that apply to the journal pertain.



Stonefish



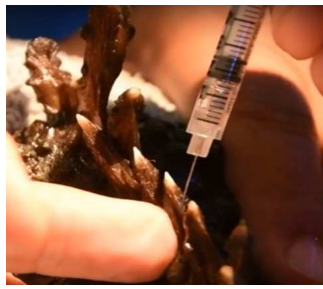

Venom Extraction

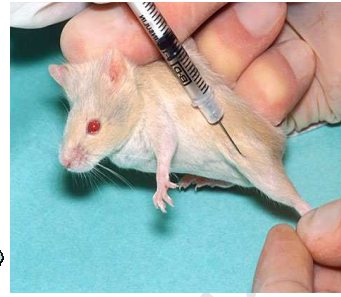

Rat Injection

Serum Enzymes Increased
Histopathology Observed

Results



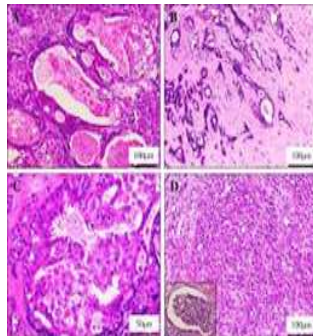

Microscopy & Histology



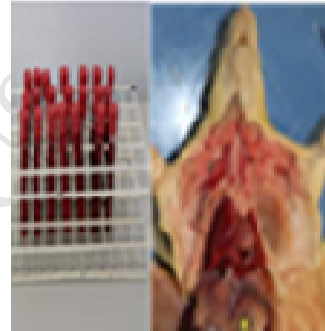

Blood Collection & Dissection

ACCEPTED MANUSCRIPT

Download English Version:

<https://daneshyari.com/en/article/8394778>

Download Persian Version:

<https://daneshyari.com/article/8394778>

[Daneshyari.com](https://daneshyari.com)