## Accepted Manuscript

Short- and long term follow-up of 150 sports horses diagnosed with tendinopathy or desmopathy by ultrasonographic examination and treated with high-power laser therapy

M. Pluim, A. Martens, K. Vanderperren, S. Sarrazin, M. Koene, A. Luciani, P.R. van Weeren, C. Delesalle

PII: S0034-5288(18)30245-5

DOI: doi:10.1016/j.rvsc.2018.06.003

Reference: YRVSC 3586

To appear in: Research in Veterinary Science

Received date: 26 March 2018 Revised date: 24 May 2018 Accepted date: 10 June 2018

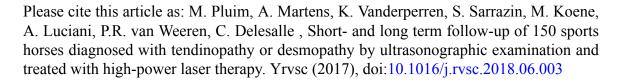

This is a PDF file of an unedited manuscript that has been accepted for publication. As a service to our customers we are providing this early version of the manuscript. The manuscript will undergo copyediting, typesetting, and review of the resulting proof before it is published in its final form. Please note that during the production process errors may be discovered which could affect the content, and all legal disclaimers that apply to the journal pertain.



## ACCEPTED MANUSCRIPT

Title page [YRVSC\_3586]

Short- and long term follow-up of 150 sports horses diagnosed with tendinopathy or desmopathy by ultrasonographic examination and treated with high-power laser therapy.

M Pluim<sup>1,2</sup>, DVM; A Martens, Prof, DVM, Dipl ECVS<sup>3</sup>; K Vanderperren, Prof, DVM<sup>4</sup>; S Sarrazin, Ing<sup>5</sup>; M Koene, Dr<sup>2</sup>; A Luciani, Dr<sup>2</sup>; P.R. van Weeren, Prof. DVM, Dipl ECVS<sup>6</sup>; C Delesalle<sup>1</sup>, Prof, DVM, Dipl ECEIM<sup>1</sup>;

mpluim@tierklinik-luesche.de

<sup>1</sup>Department of Virology, Parasitology & Immunology, Research Group Comparative Physiology,, Faculty of Veterinary Medicine, Ghent University, Salisburylaan 133, 9820 Merelbeke, Belgium

<sup>2</sup>Tierklinik Luesche, Essernerstrase 39a, 49456 Bakum, Germany

<sup>3</sup>Department of Surgery and Anaesthesiology of domestic animals, Faculty of Veterinary Medicine, Ghent University, Salisburylaan 133, 9820 Merelbeke, Belgium

<sup>4</sup>Department of Veterinary Medical Imaging and Small Animal Orthopedics, Faculty of Veterinary Medicine, Ghent University, Salisburylaan 133, 9820 Merelbeke, Belgium

<sup>5</sup>Department of obstetrics, reproduction and herd health, Faculty of Veterinary Medicine, Ghent University, Salisburylaan 133, 9820 Merelbeke, Belgium

<sup>6</sup>Department of Equine Sciences, Utrecht University, Yalelaan 1, 3584 CL Utrecht, The Netherlands

## Download English Version:

## https://daneshyari.com/en/article/8503926

Download Persian Version:

https://daneshyari.com/article/8503926

<u>Daneshyari.com</u>