Author's Accepted Manuscript

Occam's Foil: When One Diagnosis Isn't Enough

Nicholas W. Markin, Madhav Swaminathan, Frederick C. Cobey

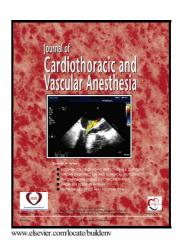

PII: S1053-0770(17)30497-4

DOI: http://dx.doi.org/10.1053/j.jvca.2017.05.019

Reference: YJCAN4155

To appear in: Journal of Cardiothoracic and Vascular Anesthesia

Cite this article as: Nicholas W. Markin, Madhav Swaminathan and Frederick C. Cobey, Occam's Foil: When One Diagnosis Isn't Enough, *Journal of Cardiothoracic and Vascular Anesthesia*, http://dx.doi.org/10.1053/j.jvca.2017.05.019

This is a PDF file of an unedited manuscript that has been accepted for publication. As a service to our customers we are providing this early version of the manuscript. The manuscript will undergo copyediting, typesetting, and review of the resulting galley proof before it is published in its final citable form. Please note that during the production process errors may be discovered which could affect the content, and all legal disclaimers that apply to the journal pertain.

ACCEPTED MANUSCRIPT

Title: Occam's Foil: When One Diagnosis Isn't Enough

Authors: Nicholas W. Markin, MD, FASE¹; Madhav Swaminathan, MD, FASE,²

Frederick C. Cobey, MD, MPH, FASE³

Institutions: 1) Department of Anesthesiology, University of Nebraska Medical

Center, Omaha, NE

2) Department of Anesthesiology, Duke University Health System,

Durham, NC

3) Department of Anesthesiology, Tufts Medical Center, Boston, MA

Key Words: Aortic Dissection; Regional Wall Motion Abnormality; Occam's Razor,

Transesophageal Echocardiography

Corresponding Author:

Frederick C. Cobey MD, MPH, FASE

Tufts Medical Center, Department of Anesthesiology, Ziskind 6, 800 Washington St.

Boston MA, 02111. Phone: 617-636-6044, Fax: 617-636-8384, Email:

FCobey@tuftsmedicalcenter.org

[To accompany 17-00167 E-Challenge, by Gregory et al.]

Download English Version:

https://daneshyari.com/en/article/8619076

Download Persian Version:

https://daneshyari.com/article/8619076

<u>Daneshyari.com</u>